Neck Cross Sectional Anatomy



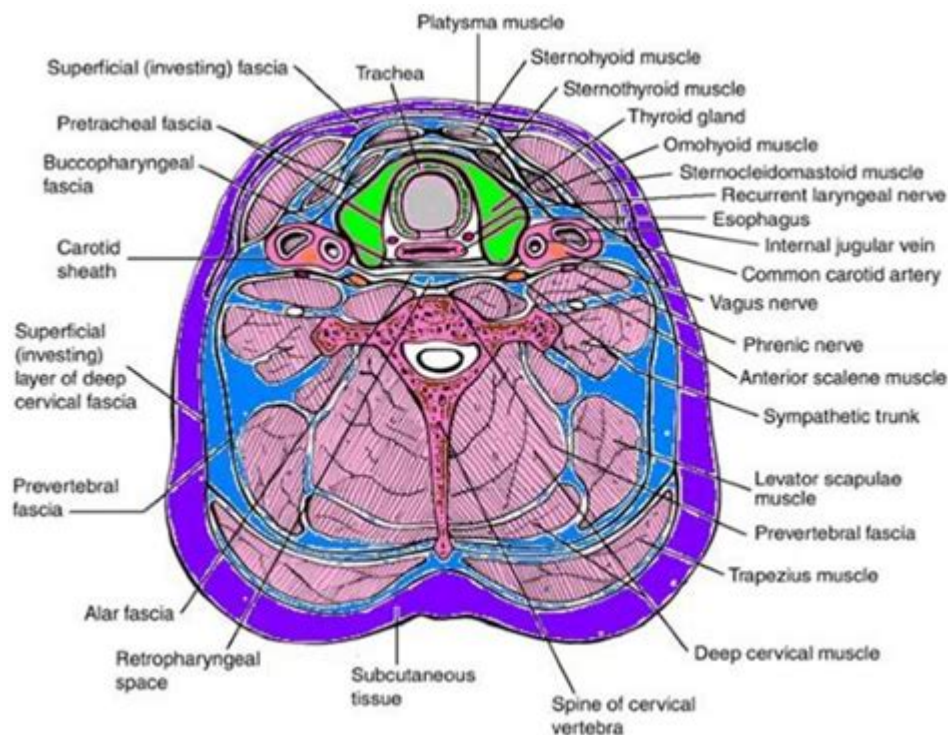

Understanding Neck Cross Sectional Anatomy

Neck cross sectional anatomy is a vital area of study in medical sciences, particularly in radiology, surgery, and anatomy. The neck is a complex structure that houses essential organs, vessels, and nerves, making it crucial for both function and diagnosis. This article will explore the anatomical layers, critical structures, and clinical significance of neck cross-sectional anatomy.

Basic Anatomical Layers of the Neck

The neck is organized into distinct layers, each containing various anatomical structures. These layers can be generally categorized into skin, fascia, muscles, and deeper structures.

1. Skin

The outermost layer of the neck is the skin, which protects the underlying structures. The skin of the neck is relatively thin and flexible, allowing for a range of movements.

2. Superficial Fascia

Beneath the skin lies the superficial fascia, which contains fat and connective tissue. This layer also houses:

- Blood vessels
- Nerves
- Lymphatics
- Platysma muscle

The platysma is a thin, broad muscle that contributes to facial expressions and the movement of the skin over the neck.

3. Deep Fascia

The deep fascia is a more complex layer that consists of several components:

- **Investing Layer:** This surrounds the neck structures and encloses the sternocleidomastoid and trapezius muscles.
- **Pretracheal Layer:** This layer encases the thyroid gland, trachea, and esophagus.
- **Prevertebral Layer:** It surrounds the cervical vertebrae and associated muscles.
- **Carotid Sheath:** This sheath surrounds the common carotid artery, internal jugular vein, and vagus nerve.

The deep fascia plays a significant role in compartmentalizing the neck and limiting the spread of infections.

4. Muscles

The neck contains several important muscles that can be divided into anterior and posterior triangles:

- Anterior Triangle Muscles:

- Sternocleidomastoid
- Digastric
- Mylohyoid
- Stylohyoid
- Omohyoid
- Thyrohyoid
- Sternohyoid
- Posterior Triangle Muscles:
 - Trapezius
 - Splenius capitis
 - Levator scapulae
 - Scalene muscles (anterior, middle, and posterior)

These muscles are essential for various neck movements, including flexion, extension, rotation, and lateral bending.

Critical Structures in Neck Cross Sectional Anatomy

The neck contains numerous vital structures, including blood vessels, nerves, lymph nodes, and glands.

1. Blood Vessels

The neck has a rich vascular supply, primarily from the following arteries and veins:

- Common Carotid Artery: Divides into the internal and external carotid arteries. The internal carotid artery supplies the brain, while the external carotid artery supplies the face and neck.
- Vertebral Artery: Supplies blood to the posterior part of the brain.
- Internal Jugular Vein: Drains blood from the brain and neck structures and runs alongside the carotid arteries.
- External Jugular Vein: Drains blood from the face and scalp.

Understanding these vessels is crucial for surgical planning and diagnosing vascular conditions.

2. Nerves

The neck is home to several important nerves that are essential for both motor and sensory functions:

- Cranial Nerves:
- Vagus Nerve (CN X): Innervates structures in the neck and thorax and is involved in autonomic functions.
- Accessory Nerve (CN XI): Controls the sternocleidomastoid and trapezius muscles.
- Cervical Plexus: Formed by the anterior rami of C1-C4, it supplies sensation to the skin and motor innervation to the neck muscles.
- Brachial Plexus: Originating from C5-T1, it is responsible for innervating the upper limb.

These nerves play a crucial role in neck mobility, sensation, and autonomic functions.

3. Lymphatic System

The lymphatic system in the neck is essential for immune function and drainage of lymph. Key components include:

- Lymph Nodes: Located throughout the neck, they are vital for filtering lymph and hosting immune responses.
- Lymphatic Vessels: These vessels transport lymph fluid to the nodes and eventually to the venous system.

Understanding the lymphatic drainage patterns is critical in diagnosing infections, malignancies, and other pathologies.

4. Glands

Several glands are located in the neck, the most significant being:

- Thyroid Gland: Located in the anterior neck, it produces hormones that regulate metabolism.
- Parathyroid Glands: Typically located on the posterior surface of the thyroid, these glands regulate calcium levels in the body.
- Salivary Glands: Including the submandibular and sublingual glands, these are responsible for saliva production and secretion.

The function and pathology of these glands are often assessed in clinical practice, particularly in endocrinology.

Clinical Significance of Neck Cross Sectional Anatomy

Understanding neck cross-sectional anatomy is not only essential for medical professionals but also has significant clinical implications.

1. Diagnosis of Pathologies

Knowledge of the anatomical structures in the neck aids in diagnosing various conditions, including:

- Infections: Understanding lymphatic drainage and vascular supply can help localize infections or abscesses in the neck.
- Tumors: Identifying the location of masses can assist in diagnosing benign and malignant tumors.
- Trauma: An understanding of the anatomy helps in assessing injuries related to the neck region, including vascular and nerve injuries.

2. Surgical Interventions

Knowledge of neck anatomy is crucial for planning and executing surgical procedures:

- Thyroidectomy: Understanding the vascular and nerve supply is essential to prevent complications.
- Carotid Endarterectomy: Surgeons must have a thorough knowledge of the carotid arteries and surrounding structures.
- Neck Dissection: This procedure requires an understanding of lymphatic drainage patterns and nerve locations.

3. Imaging Techniques

Cross-sectional imaging techniques, such as CT and MRI, rely heavily on anatomical knowledge:

- CT Scans: Provide detailed images of the neck structures, aiding in diagnosis and treatment planning.
- MRI: Offers excellent soft tissue contrast, helping visualize muscles, glands, and vascular structures.

Understanding neck cross-sectional anatomy enhances the interpretation of these imaging studies.

Conclusion

In summary, **neck cross sectional anatomy** is a complex yet fascinating area of study that plays a critical role in medical practice. From understanding the anatomical layers and critical structures to recognizing their clinical significance, a comprehensive grasp of this subject is essential for healthcare professionals. As we continue to advance in medical imaging and surgical techniques, the importance of detailed anatomical knowledge will only continue to grow.

Frequently Asked Questions

What are the main anatomical structures found in the neck's cross-sectional anatomy?

The main structures include the trachea, esophagus, major blood vessels (such as the carotid arteries and jugular veins), cervical vertebrae, muscles (like the sternocleidomastoid), lymph nodes, and the thyroid gland.

How does the cross-sectional anatomy of the neck vary between individuals?

Variations can occur due to factors such as age, sex, body habitus, and the presence of anatomical anomalies or diseases, which can affect the size and position of structures within the neck.

What imaging techniques are commonly used to study neck cross-sectional anatomy?

Common imaging techniques include computed tomography (CT), magnetic resonance imaging (MRI), and ultrasound, which provide detailed views of the neck's structures.

What is the significance of understanding neck cross-sectional anatomy in clinical practice?

Understanding neck cross-sectional anatomy is crucial for diagnosing and treating conditions such as infections, tumors, and traumas, and it aids in surgical planning and interventions.

What role do lymph nodes play in the neck's cross-sectional anatomy?

Lymph nodes in the neck are vital for the immune response, filtering lymph fluid, and can indicate the presence of infections or malignancies when enlarged.

How can tumors affect the cross-sectional anatomy of the neck?

Tumors can displace, compress, or infiltrate surrounding structures, altering the normal anatomy and potentially leading to symptoms like difficulty swallowing or breathing.

What is the importance of the carotid arteries in neck cross-sectional anatomy?

The carotid arteries are crucial for supplying blood to the brain, and their assessment in cross-sectional imaging is vital for evaluating stroke risk and vascular health.

What anatomical landmarks are important in surgical approaches to the neck?

Important landmarks include the sternocleidomastoid muscle, the hyoid bone, and the carotid bifurcation, which help guide incisions and interventions in neck surgery.

Find other PDF article:

<https://soc.up.edu.ph/08-print/pdf?trackid=SAL04-4331&title=ballet-shoes-by-noel-streatfeild.pdf>

Neck Cross Sectional Anatomy

Cartiglio - WordReference Forums

Sep 30, 2008 · Qual'è la traduzione in inglese della parola italiana "cartiglio"? Per cartiglio intendo lo spazio rettangolare nelle mappe e nei disegni tecnici, normalmente in basso a destra, contenente ...

to keep the boot on the neck - WordReference Forums

Dec 19, 2010 · Just because some don't find government redistribution acceptable, does not mean that they want corporations and/or the "wealthy" to place their boot on the neck vulnerable ...

to get someone by the neck - WordReference Forums

Jan 28, 2011 · In the Spanish section, someone said that to get someone by the neck means to

frighten someone which makes sense in most google hits. However, I first encountered this ...

back neck buggy - WordReference Forums

Aug 16, 2010 · hello! I am translation a mail order clothing catalogue and cannot find the French term for "back neck buggy" I'm not quite sure what it is, but it's on the back of t-shirts and polo ...

do/make experiment - WordReference Forums

Apr 3, 2011 · For number 2, one correction would be 'experiment with the bar in front of the neck'. Can I say, " Although I suggested that you hold the bar at the back of the neck there's no reason ...

'Would that the Roman people had but one neck!'

Jul 10, 2010 · 'Would that the Roman people had but one neck!' said the cruel emperor Caligula. 'Utinam populus Romanus sed (autem) unam cervicem haberet!' inquiebat Caligula imperator ...

beauty of a woman's neck - WordReference Forums

Oct 3, 2012 · Hi, Wordreference members. What is the best description you usually use to refer to a woman of a beautiful neck: - Her neck is as long as a giraffe's . - Her neck is as long as a ...

kink in the neck - WordReference Forums

Oct 25, 2008 · hola amigos, como se dice, "a kink" como un dolor en el cuello o la espalda? quiero decir que "I fell asleep and woke up with a kink in my neck" gracias!!

do the necessary vs. do the needful. - WordReference Forums

Aug 14, 2016 · I would like to know the difference or similarity between Do the necessary and do the needful. Leave it to me - I'll do the necessary. I couldn't find any example regarding "do the ...

hung out or hanged out - WordReference Forums

Feb 12, 2011 · Hello, A question puzzled me today that: Should we write He often hung out with me those days or He often hanged out with me those days? Thank you.

Cartiglio - WordReference Forums

Sep 30, 2008 · Qual'è la traduzione in inglese della parola italiana "cartiglio"? Per cartiglio intendo lo spazio rettangolare nelle mappe e nei disegni tecnici, normalmente in basso a destra, ...

to keep the boot on the neck - WordReference Forums

Dec 19, 2010 · Just because some don't find government redistribution acceptable, does not mean that they want corporations and/or the "wealthy" to place their boot on the neck ...

to get someone by the neck - WordReference Forums

Jan 28, 2011 · In the Spanish section, someone said that to get someone by the neck means to frighten someone which makes sense in most google hits. However, I first encountered this ...

back neck buggy - WordReference Forums

Aug 16, 2010 · hello! I am translation a mail order clothing catalogue and cannot find the French term for "back neck buggy" I'm not quite sure what it is, but it's on the back of t-shirts and polo ...

do/make experiment - WordReference Forums

Apr 3, 2011 · For number 2, one correction would be 'experiment with the bar in front of the neck'. Can I say, " Although I suggested that you hold the bar at the back of the neck there's no ...

'Would that the Roman people had but one neck!'

Jul 10, 2010 · 'Would that the Roman people had but one neck!' said the cruel emperor Caligula.
'Utinam populus Romanus sed (autem) unam cervicem haberet!' inquiebat Caligula imperator ...

beauty of a woman's neck - WordReference Forums

Oct 3, 2012 · Hi, Wordreference members. What is the best description you usually use to refer to a woman of a beautiful neck: - Her neck is as long as a giraffe's . - Her neck is as long as a ...

kink in the neck - WordReference Forums

Oct 25, 2008 · hola amigos, como se dice, "a kink" como un dolor en el cuello o la espalda? quiero decir que "I fell asleep and woke up with a kink in my neck" gracias!!

do the necessary vs. do the needful. - WordReference Forums

Aug 14, 2016 · I would like to know the difference or similarity between Do the necessary and do the needful. Leave it to me - I'll do the necessary. I couldn't find any example regarding "do the ...

hung out or hanged out - WordReference Forums

Feb 12, 2011 · Hello, A question puzzled me today that: Should we write He often hung out with me those days or He often hanged out with me those days? Thank you.

Explore the intricacies of neck cross sectional anatomy in our detailed guide. Enhance your understanding and skills—learn more about this vital topic today!

[Back to Home](#)