

# Mri Anatomy Of Female Pelvis



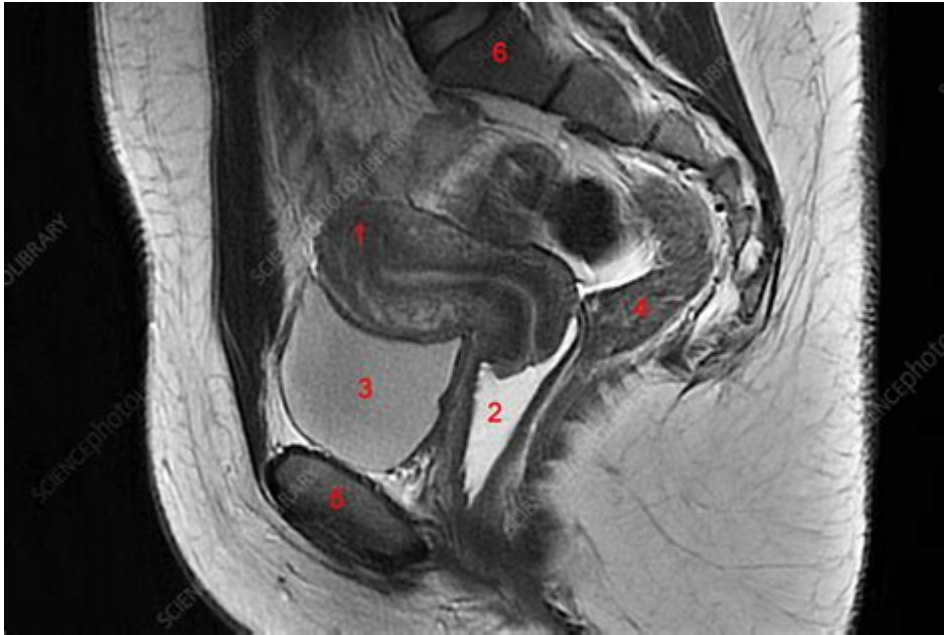

**MRI ANATOMY OF FEMALE PELVIS** IS A CRUCIAL AREA OF STUDY IN MEDICAL IMAGING, PARTICULARLY FOR DIAGNOSING VARIOUS GYNECOLOGICAL CONDITIONS. MAGNETIC RESONANCE IMAGING (MRI) PROVIDES DETAILED IMAGES OF SOFT TISSUES, MAKING IT AN INVALUABLE TOOL FOR EVALUATING THE COMPLEX ANATOMY OF THE FEMALE PELVIS. THIS ARTICLE WILL EXPLORE THE ANATOMY VISIBLE ON MRI, THE SIGNIFICANCE OF IMAGING IN CLINICAL PRACTICE, AND COMMON PATHOLOGIES THAT CAN BE ASSESSED THROUGH THIS MODALITY.

## UNDERSTANDING THE FEMALE PELVIS ANATOMY

THE FEMALE PELVIS IS A COMPLEX STRUCTURE COMPOSED OF BONES, LIGAMENTS, MUSCLES, AND VARIOUS ORGANS, INCLUDING THE REPRODUCTIVE SYSTEM. UNDERSTANDING THE ANATOMY IS ESSENTIAL FOR INTERPRETING MRI SCANS ACCURATELY.

### 1. BONY ANATOMY

THE BONY STRUCTURE OF THE FEMALE PELVIS INCLUDES:

- **PELVIC INLET:** THE UPPER OPENING OF THE PELVIS, BORDERED BY THE PELVIC BRIM.
- **PELVIC OUTLET:** THE LOWER OPENING OF THE PELVIS, BORDERED BY THE PUBIC SYMPHYSIS AND THE COCCYX.
- **ILIUM:** THE LARGEST BONE OF THE PELVIS, FORMING THE SUPERIOR PART.
- **ISCHIUM:** THE BONE THAT FORMS THE LOWER AND BACK PART OF THE HIP BONE.
- **PUBIS:** THE FRONT PART OF THE PELVIS.

## 2. SOFT TISSUE ANATOMY

THE SOFT TISSUE STRUCTURES SEEN IN THE MRI OF THE FEMALE PELVIS INCLUDE:

- **UTERUS:** THE PEAR-SHAPED ORGAN LOCATED CENTRALLY IN THE PELVIS, CRUCIAL FOR REPRODUCTIVE FUNCTION.
- **OVARIES:** ALMOND-SHAPED ORGANS LOCATED ON EITHER SIDE OF THE UTERUS, RESPONSIBLE FOR HORMONE PRODUCTION AND OVUM RELEASE.
- **FALLOPIAN TUBES:** TUBES THAT CONNECT THE OVARIES TO THE UTERUS, FACILITATING THE TRANSPORT OF OVA.
- **VAGINA:** THE MUSCULAR TUBE LEADING FROM THE EXTERNAL GENITALS TO THE UTERUS.
- **BLADDER:** A MUSCULAR SAC THAT STORES URINE, SITUATED ANTERIOR TO THE UTERUS.
- **RECTUM:** THE FINAL SECTION OF THE LARGE INTESTINE, LOCATED POSTERIOR TO THE UTERUS.

## 3. LIGAMENTS AND MUSCLES

SEVERAL IMPORTANT LIGAMENTS AND MUSCLES SUPPORT THE PELVIC ORGANS:

- **ROUND LIGAMENT:** SUPPORTS THE UTERUS AND MAINTAINS ITS POSITION.
- **UTEROSACRAL LIGAMENT:** CONNECTS THE UTERUS TO THE SACRUM, PROVIDING SUPPORT.
- **PELVIC FLOOR MUSCLES:** A GROUP OF MUSCLES THAT SUPPORT THE PELVIC ORGANS AND PLAY A ROLE IN CONTINENCE.
- **LEVATOR ANI:** A KEY MUSCLE IN THE PELVIC FLOOR, CONTRIBUTING TO SUPPORT AND STABILITY.

## MRI TECHNIQUES AND PROTOCOLS

TO OBTAIN HIGH-QUALITY IMAGES OF THE FEMALE PELVIS, SPECIFIC MRI TECHNIQUES AND PROTOCOLS ARE EMPLOYED:

### 1. IMAGING SEQUENCES

MRI USES VARIOUS SEQUENCES TO VISUALIZE DIFFERENT TYPES OF TISSUES:

- **T1-WEIGHTED IMAGES:** USEFUL FOR ASSESSING ANATOMY AND FAT CONTENT.
- **T2-WEIGHTED IMAGES:** IDEAL FOR EVALUATING FLUID-CONTAINING STRUCTURES, SUCH AS THE BLADDER AND CYSTS.
- **FAT-SATURATION TECHNIQUES:** HELP DIFFERENTIATE BETWEEN FAT AND PATHOLOGY.

## 2. PATIENT PREPARATION

PROPER PATIENT PREPARATION IS ESSENTIAL FOR OPTIMAL IMAGING RESULTS:

- CLOTHING: PATIENTS ARE OFTEN REQUIRED TO WEAR A HOSPITAL GOWN TO AVOID ARTIFACTS FROM METAL.
- FASTING: DEPENDING ON THE PROTOCOL, PATIENTS MAY NEED TO FAST FOR A FEW HOURS BEFORE THE SCAN.
- BLADDER PREPARATION: A FULL BLADDER CAN AID IN VISUALIZING PELVIC STRUCTURES, SO PATIENTS MAY BE INSTRUCTED TO DRINK WATER BEFORE THE EXAM.

## CLINICAL SIGNIFICANCE OF MRI IN FEMALE PELVIS

MRI IS INVALUABLE FOR DIAGNOSING VARIOUS CONDITIONS AFFECTING THE FEMALE PELVIS, INCLUDING:

### 1. GYNECOLOGICAL DISORDERS

MRI CAN BE USED TO ASSESS:

- UTERINE FIBROIDS: NONCANCEROUS GROWTHS THAT CAN CAUSE PAIN AND HEAVY MENSTRUATION.
- ENDOMETRIOSIS: A PAINFUL CONDITION WHERE TISSUE SIMILAR TO THE LINING OF THE UTERUS GROWS OUTSIDE IT.
- OVARIAN CYSTS: FLUID-FILLED SACS THAT CAN CAUSE DISCOMFORT AND MAY REQUIRE EVALUATION.

### 2. ONCOLOGY

MRI PLAYS A SIGNIFICANT ROLE IN DETECTING AND STAGING CANCERS:

- CERVICAL CANCER: MRI CAN HELP ASSESS THE EXTENT OF THE DISEASE.
- OVARIAN CANCER: USEFUL IN CHARACTERIZING OVARIAN MASSES.
- UTERINE CANCER: MRI HELPS IN STAGING AND TREATMENT PLANNING.

### 3. OBSTETRIC APPLICATIONS

IN OBSTETRICS, MRI CAN PROVIDE:

- FETAL IMAGING: DETAILED IMAGING OF THE FETUS WHEN ULTRASOUND FINDINGS ARE INCONCLUSIVE.
- PLACENTAL EVALUATION: ASSESSMENT OF PLACENTAL ABNORMALITIES, INCLUDING PREVIA AND ACCRETA.

## COMMON PATHOLOGIES IN MRI OF THE FEMALE PELVIS

UNDERSTANDING COMMON PATHOLOGIES IS ESSENTIAL FOR ACCURATE INTERPRETATION OF MRI SCANS:

### 1. UTERINE ABNORMALITIES

- FIBROIDS: CAN APPEAR AS WELL-DEFINED, HYPERINTENSE MASSES ON T2-WEIGHTED IMAGES.
- ADENOMYOSIS: CHARACTERIZED BY THE PRESENCE OF ENDOMETRIAL TISSUE WITHIN THE MYOMETRIUM, OFTEN PRESENTING AS AN ENLARGED UTERUS WITH A HETEROGENEOUS TEXTURE.

## 2. OVARIAN PATHOLOGIES

- FUNCTIONAL CYSTS: TYPICALLY APPEAR AS SIMPLE CYSTS AND ARE OFTEN ASYMPTOMATIC.
- TUMORS: MAY PRESENT AS SOLID OR COMPLEX MASSES THAT REQUIRE FURTHER EVALUATION.

## 3. PELVIC INFLAMMATORY DISEASE (PID)

PID CAN LEAD TO THE FORMATION OF ABSCESSES AND CHRONIC PAIN. MRI CAN SHOW:

- FLUID COLLECTIONS: INDICATIVE OF ABSCESS FORMATION.
- UTERINE AND OVARIAN INFLAMMATION: THICKENING OF THE SURROUNDING TISSUES.

## CONCLUSION

THE **MRI ANATOMY OF FEMALE PELVIS** IS A COMPLEX YET FASCINATING AREA THAT IS VITAL FOR UNDERSTANDING VARIOUS GYNECOLOGICAL AND OBSTETRIC CONDITIONS. THE DETAILED IMAGES OBTAINED THROUGH MRI PROVIDE INVALUABLE INSIGHTS THAT ASSIST HEALTHCARE PROFESSIONALS IN DIAGNOSING AND MANAGING PELVIC DISORDERS EFFECTIVELY. AS TECHNOLOGY ADVANCES, MRI WILL CONTINUE TO PLAY A CRUCIAL ROLE IN ENHANCING OUR UNDERSTANDING AND TREATMENT OF FEMALE PELVIC ANATOMY.

## FREQUENTLY ASKED QUESTIONS

### WHAT ANATOMICAL STRUCTURES CAN BE VISUALIZED IN AN MRI OF THE FEMALE PELVIS?

AN MRI OF THE FEMALE PELVIS CAN VISUALIZE THE UTERUS, OVARIES, FALLOPIAN TUBES, BLADDER, RECTUM, PELVIC FLOOR MUSCLES, AND SURROUNDING CONNECTIVE TISSUE, AS WELL AS LYMPH NODES AND BLOOD VESSELS.

### HOW DOES MRI CONTRIBUTE TO THE DIAGNOSIS OF PELVIC DISORDERS IN WOMEN?

MRI PROVIDES DETAILED IMAGES OF SOFT TISSUE STRUCTURES, ALLOWING FOR THE ASSESSMENT OF CONDITIONS SUCH AS ENDOMETRIOSIS, FIBROIDS, OVARIAN CYSTS, AND PELVIC INFLAMMATORY DISEASE, AIDING IN ACCURATE DIAGNOSIS AND TREATMENT PLANNING.

### WHAT ARE THE ADVANTAGES OF USING MRI OVER ULTRASOUND FOR EVALUATING THE FEMALE PELVIS?

MRI OFFERS SUPERIOR CONTRAST RESOLUTION AND CAN PROVIDE MORE DETAILED IMAGES OF SOFT TISSUES THAN ULTRASOUND, MAKING IT PARTICULARLY USEFUL FOR COMPLEX CASES WHERE PRECISE ANATOMICAL INFORMATION IS NEEDED.

### WHAT IS THE ROLE OF CONTRAST AGENTS IN MRI SCANS OF THE FEMALE PELVIS?

CONTRAST AGENTS MAY BE USED DURING MRI SCANS TO ENHANCE THE VISIBILITY OF BLOOD VESSELS, LESIONS, AND OTHER ABNORMALITIES, HELPING TO DIFFERENTIATE BETWEEN NORMAL AND PATHOLOGICAL CONDITIONS.

### WHAT ARE COMMON INDICATIONS FOR PERFORMING AN MRI OF THE FEMALE PELVIS?

COMMON INDICATIONS INCLUDE EVALUATING PELVIC PAIN, ASSESSING SUSPECTED TUMORS OR MASSES, INVESTIGATING INFERTILITY ISSUES, AND MONITORING KNOWN CONDITIONS LIKE ENDOMETRIOSIS OR FIBROIDS.

<https://soc.up.edu.ph/61-page/files?dataid=qdD31-8528&title=the-real-jack-the-ripper.pdf>

**Cinépolis | Entra**

Cinemex

CINEMA

SensaCine.com.mx: Cine mexicano, Cartelera, Estrenos d...

*Cines en Córdoba - La Cartelera México*

□□□□□□□□ - □□□□□□□□

[illegible]

□□□□□ □□□□□ □□□□ **26** □□□□□ □□□□□□□□□□ □□ □□□□□□□□

[illegible]

□□□□□ □□□□□□□□ | □□□□□ □□□□□□□□□□ - **Alexandria**

... -- Αλεξάνδρεια ... 332 ... .. ...  
... ..

2025 10 : 10

... 2025 10 ...

□□□□□ □□□□□□□□ □□□□□□□ : □□□□□□□□□□ □□□□□

[illegible]

... □□□□□□ □□□□□□□□ □□□ □□□ □□ □□□□□□

2025 0000 000 , 0000000000 00 00 0000 : 0000000000 00 00000000 - Tripadvisor

[illegible]

□□□□□□□□□□ - Wikiwand

0000000 000000 0000 0 00000000 000000000 000000 00000 00000000 00000000 00 00000000000000000000  
 00000 0000 0000 00 55 000000 00000 00000000 0000000 000000 00000 0000 0000 0000000 000000 000000000000  
 ... 0000000 00 000000 0<sup>2</sup>00 2523 000000 0000 [14] 0 000000

██████████ 00 ██████████ ██████████ ████████ : ████████████████ 00 ██████████ - urtrips

0000 00 000000 000000 00000000 000000 000000 00000000 0000000000 00000 00 000000 000000  
 000000000000 00 00000000 0000000 00000000 00000000 000000 00000000 0000000000 00000000 000 000000  
 ... 000000000000 00000 .0000000 000000 00000

□□□□□□□ - □□□□□□□□□□ - *Marefa*

□□□□□□ □□□□□□ □□ □□□□ □□□□ □□□□ □□□□□□□□□□ - □□□□□□ □ □□□□ □□

$$\square\square\square\square - \square\square\square\square\square\square\square\square\square\square\square\square$$

00000000 00000000 00000000 000000 0000 0000 0000 00000000 000000 00 000000000000 00000000 000000000000  
 00000 00 0000000000 000 0000000000 000000000000 0000000000 00000000 000 0 "00000000 000000 0000 " 00 000000  
 00000000 00000000 00000000 00000000 ...

## Explore the MRI anatomy of the female pelvis

[Back to Home](#)