Lower Leg Anatomy Cross Section



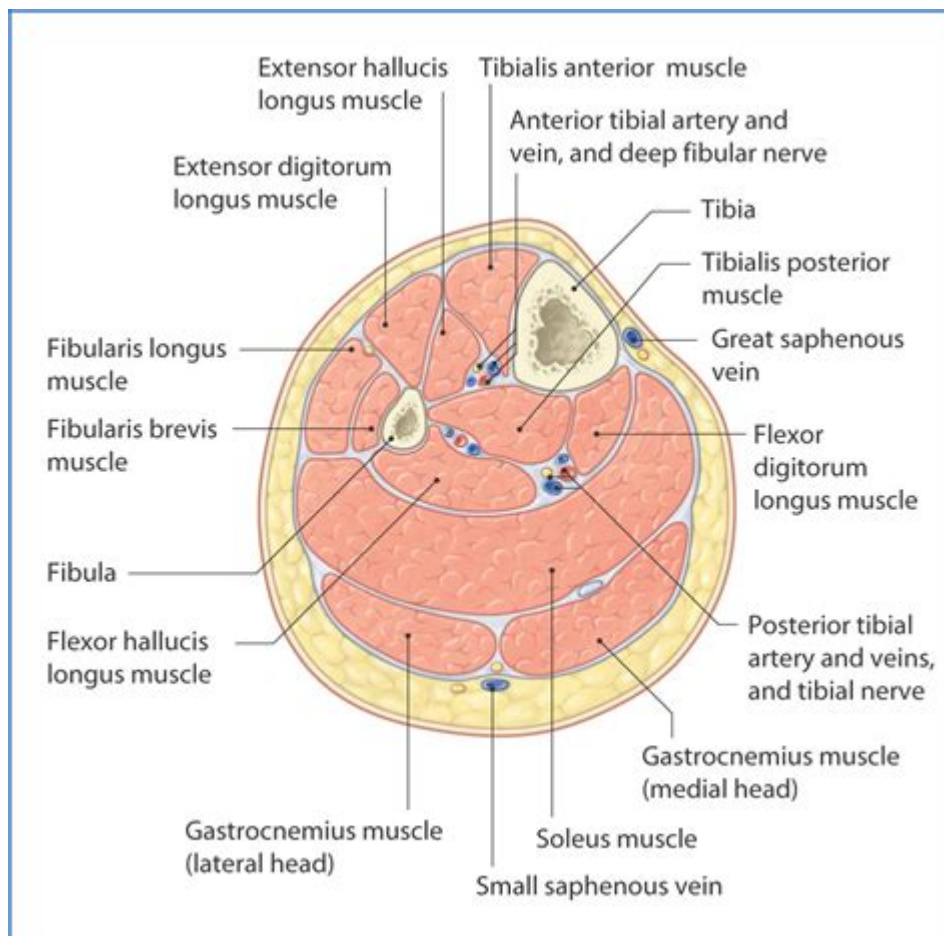

LOWER LEG ANATOMY CROSS SECTION IS A CRUCIAL ASPECT OF HUMAN ANATOMY THAT PROVIDES INSIGHTS INTO THE COMPLEX STRUCTURES THAT MAKE UP THE LOWER LEG, INCLUDING BONES, MUSCLES, NERVES, AND BLOOD VESSELS. UNDERSTANDING THE CROSS-SECTIONAL ANATOMY OF THE LOWER LEG IS ESSENTIAL FOR MEDICAL PROFESSIONALS, PHYSIOTHERAPISTS, AND ANYONE INTERESTED IN HUMAN BIOLOGY. THIS ARTICLE DELVES INTO THE KEY COMPONENTS OF LOWER LEG ANATOMY, THEIR FUNCTIONS, AND THEIR SIGNIFICANCE IN HEALTH AND DISEASE.

OVERVIEW OF THE LOWER LEG

THE LOWER LEG COMPRISES TWO PRIMARY BONES— THE TIBIA AND FIBULA— AND IS DIVIDED INTO COMPARTMENTS THAT HOUSE VARIOUS MUSCLES, NERVES, AND BLOOD VESSELS. THIS REGION OF THE BODY IS VITAL FOR MOVEMENT, STABILITY, AND WEIGHT-BEARING ACTIVITIES.

BONES OF THE LOWER LEG

1. TIBIA:

- THE TIBIA, ALSO KNOWN AS THE SHINBONE, IS THE LARGER AND MORE MEDIAL OF THE TWO LONG BONES IN THE LOWER LEG. IT SUPPORTS MOST OF THE BODY'S WEIGHT AND SERVES AS AN ATTACHMENT POINT FOR SEVERAL MUSCLES.
- KEY FEATURES OF THE TIBIA INCLUDE:
 - MEDIAL MALLEOLUS: THE BONY PROMINENCE ON THE INNER SIDE OF THE ANKLE.
 - TIBIAL PLATEAU: THE UPPER SURFACE THAT FORMS PART OF THE KNEE JOINT.

2. FIBULA:

- THE FIBULA IS THE THINNER, LATERAL BONE OF THE LOWER LEG. IT DOES NOT BEAR SIGNIFICANT WEIGHT BUT PROVIDES ATTACHMENT FOR MUSCLES AND LIGAMENTS.
- KEY FEATURES OF THE FIBULA INCLUDE:
- LATERAL MALLEOLUS: THE BONY PROMINENCE ON THE OUTER SIDE OF THE ANKLE, WHICH PROVIDES STABILITY TO THE ANKLE JOINT.

MUSCULAR ANATOMY

THE LOWER LEG'S MUSCULAR ANATOMY IS DIVIDED INTO FOUR MAIN COMPARTMENTS, EACH CONTAINING SPECIFIC MUSCLE GROUPS THAT PERFORM VARIOUS FUNCTIONS:

1. ANTERIOR COMPARTMENT:

- CONTAINS THE TIBIALIS ANTERIOR, EXTENSOR HALLUCIS LONGUS, EXTENSOR DIGITORUM LONGUS, AND PERONEUS TERTIUS.
- FUNCTIONS PRIMARILY IN DORSIFLEXION (RAISING THE FOOT) AND TOE EXTENSION.

2. LATERAL COMPARTMENT:

- CONTAINS THE PERONEUS LONGUS AND PERONEUS BREVIS.
- RESPONSIBLE FOR FOOT EVERSION (TURNING THE SOLE OUTWARD) AND ASSISTS IN PLANTARFLEXION (POINTING THE TOES).

3. POSTERIOR COMPARTMENT:

- DIVIDED INTO SUPERFICIAL AND DEEP GROUPS.
- SUPERFICIAL GROUP INCLUDES GASTROCNEMIUS AND SOLEUS, WHICH ARE ESSENTIAL FOR PLANTARFLEXION.
- DEEP GROUP INCLUDES TIBIALIS POSTERIOR, FLEXOR DIGITORUM LONGUS, AND FLEXOR HALLUCIS LONGUS, WHICH AID IN TOE FLEXION AND SUPPORT THE ARCH OF THE FOOT.

4. DEEP COMPARTMENT:

- CONTAINS IMPORTANT NERVES AND BLOOD VESSELS, INCLUDING THE POSTERIOR TIBIAL ARTERY AND THE TIBIAL NERVE.

NERVOUS SYSTEM IN THE LOWER LEG

UNDERSTANDING THE NERVOUS SYSTEM'S ROLE IN THE LOWER LEG IS ESSENTIAL FOR GRASPING THE OVERALL FUNCTIONALITY OF THIS REGION. THE LOWER LEG RECEIVES ITS NERVE SUPPLY PRIMARILY FROM THE SCIATIC NERVE, WHICH BRANCHES INTO THE TIBIAL NERVE AND COMMON PERONEAL NERVE.

MAJOR NERVES

1. TIBIAL NERVE:

- INNERVATES MOST OF THE MUSCLES IN THE POSTERIOR COMPARTMENT AND PROVIDES SENSATION TO THE SOLE OF THE FOOT.
- RESPONSIBLE FOR PLANTARFLEXION AND TOE FLEXION.

2. COMMON PERONEAL NERVE:

- DIVIDES INTO THE SUPERFICIAL AND DEEP PERONEAL NERVES.
- THE SUPERFICIAL PERONEAL NERVE INNERVATES THE LATERAL COMPARTMENT, WHILE THE DEEP PERONEAL NERVE INNERVATES THE ANTERIOR COMPARTMENT AND PROVIDES SENSATION TO THE WEB SPACE BETWEEN THE FIRST AND SECOND TOES.

VASCULAR ANATOMY

THE BLOOD SUPPLY TO THE LOWER LEG IS PRIMARILY THROUGH THE POPLITEAL ARTERY, WHICH BRANCHES INTO THE ANTERIOR AND POSTERIOR TIBIAL ARTERIES.

MAJOR BLOOD VESSELS

1. ANTERIOR TIBIAL ARTERY:

- SUPPLIES BLOOD TO THE ANTERIOR COMPARTMENT OF THE LOWER LEG AND CONTINUES AS THE DORSALIS PEDIS ARTERY TO THE FOOT.

2. POSTERIOR TIBIAL ARTERY:

- SUPPLIES BLOOD TO THE POSTERIOR COMPARTMENT AND GIVES RISE TO THE FIBULAR ARTERY, WHICH SUPPLIES THE LATERAL COMPARTMENT.
- THE POSTERIOR TIBIAL ARTERY FURTHER DIVIDES INTO THE MEDIAL AND LATERAL PLANTAR ARTERIES, PROVIDING BLOOD TO THE FOOT.

CROSS-SECTIONAL ANATOMY OF THE LOWER LEG

TO UNDERSTAND THE LOWER LEG ANATOMY CROSS SECTION, IT IS ESSENTIAL TO VISUALIZE HOW THESE STRUCTURES ARE ARRANGED IN RELATION TO EACH OTHER. A TYPICAL CROSS-SECTION OF THE LOWER LEG JUST ABOVE THE ANKLE WOULD REVEAL THE FOLLOWING:

1. SUPERFICIAL STRUCTURES:

- SKIN AND SUBCUTANEOUS TISSUE.
- CUTANEOUS NERVES PROVIDING SENSORY INNERVATION.

2. MUSCLE LAYERS:

- ANTERIOR COMPARTMENT MUSCLES ARE LOCATED MEDIALY, WHILE THE LATERAL COMPARTMENT MUSCLES ARE SITUATED LATERALLY.
- POSTERIOR COMPARTMENT MUSCLES LIE POSTERIORLY, WITH THE SUPERFICIAL MUSCLES BEING MORE PROMINENT.

3. NERVES AND VESSELS:

- THE TIBIAL NERVE AND POSTERIOR TIBIAL ARTERY ARE FOUND IN THE DEEP POSTERIOR COMPARTMENT, WHILE THE ANTERIOR TIBIAL ARTERY AND DEEP PERONEAL NERVE RUN IN THE ANTERIOR COMPARTMENT.
- THE SUPERFICIAL PERONEAL NERVE CAN BE FOUND IN THE LATERAL COMPARTMENT.

4. FASCIA AND COMPARTMENTS:

- THE LOWER LEG IS DIVIDED INTO COMPARTMENTS BY INTERMUSCULAR SEPTA, WHICH HELP CONTAIN INFECTIONS AND LIMIT THE SPREAD OF SWELLING OR HEMATOMA.

CLINICAL SIGNIFICANCE

UNDERSTANDING THE ANATOMY OF THE LOWER LEG, PARTICULARLY THROUGH CROSS-SECTIONAL VIEWS, IS VITAL IN VARIOUS CLINICAL SITUATIONS:

1. INJURIES:

- ANKLE SPRAINS AND FRACTURES CAN AFFECT THE SURROUNDING SOFT TISSUE AND VASCULAR STRUCTURES.
- MUSCLE STRAINS AND COMPARTMENT SYNDROME CAN OCCUR, LEADING TO SEVERE COMPLICATIONS IF NOT ADDRESSED PROMPTLY.

2. SURGICAL PROCEDURES:

- KNOWLEDGE OF THE ANATOMY IS CRUCIAL FOR SURGICAL INTERVENTIONS SUCH AS FASCIOTOMY, ORTHOPEDIC SURGERIES, AND VASCULAR SURGERIES IN THE LOWER LEG.

3. REHABILITATION:

- UNDERSTANDING THE MUSCULAR AND NERVOUS ANATOMY ASSISTS PHYSIOTHERAPISTS IN DESIGNING EFFECTIVE REHABILITATION PROGRAMS FOR INJURIES.

4. VASCULAR DISEASES:

- CONDITIONS SUCH AS PERIPHERAL ARTERY DISEASE CAN LEAD TO IMPAIRED BLOOD FLOW, NECESSITATING A CLEAR UNDERSTANDING OF THE VASCULAR ANATOMY.

CONCLUSION

THE **LOWER LEG ANATOMY CROSS SECTION** PROVIDES A DETAILED VIEW OF THE INTRICATE STRUCTURES THAT CONTRIBUTE TO THE LEG'S FUNCTIONALITY. UNDERSTANDING THE INTERPLAY OF BONES, MUSCLES, NERVES, AND BLOOD VESSELS IS ESSENTIAL FOR DIAGNOSING AND TREATING VARIOUS CONDITIONS AFFECTING THE LOWER LEG. AS RESEARCH CONTINUES TO ADVANCE, FURTHER INSIGHTS INTO LOWER LEG ANATOMY WILL ENHANCE OUR UNDERSTANDING OF HUMAN BIOMECHANICS, INJURY PREVENTION, AND REHABILITATION STRATEGIES.

FREQUENTLY ASKED QUESTIONS

WHAT ARE THE MAIN COMPONENTS VISIBLE IN A CROSS SECTION OF THE LOWER LEG?

A CROSS SECTION OF THE LOWER LEG TYPICALLY REVEALS MUSCLES, BONES (TIBIA AND FIBULA), BLOOD VESSELS (INCLUDING THE POPLITEAL ARTERY AND VEINS), NERVES (SUCH AS THE SCIATIC AND PERONEAL NERVES), AND CONNECTIVE TISSUES.

HOW DOES THE ANATOMY OF THE LOWER LEG DIFFER BETWEEN INDIVIDUALS?

VARIATIONS IN LOWER LEG ANATOMY CAN OCCUR DUE TO FACTORS SUCH AS AGE, SEX, GENETICS, AND PHYSICAL CONDITION, IMPACTING MUSCLE SIZE, FAT DISTRIBUTION, AND VASCULAR STRUCTURE.

WHAT IMAGING TECHNIQUES ARE USED TO VISUALIZE LOWER LEG ANATOMY IN CROSS SECTION?

COMMON IMAGING TECHNIQUES INCLUDE MRI (MAGNETIC RESONANCE IMAGING), CT (COMPUTED TOMOGRAPHY) SCANS, AND ULTRASOUND, WHICH PROVIDE DETAILED CROSS-SECTIONAL VIEWS OF THE LOWER LEG STRUCTURES.

WHAT MUSCLES ARE TYPICALLY IDENTIFIED IN A CROSS-SECTION OF THE LOWER LEG?

KEY MUSCLES IDENTIFIED INCLUDE THE GASTROCNEMIUS, SOLEUS, TIBIALIS ANTERIOR, PERONEUS LONGUS, AND THE FLEXOR DIGITORUM LONGUS, AMONG OTHERS.

WHY IS UNDERSTANDING LOWER LEG ANATOMY IN CROSS SECTION IMPORTANT FOR MEDICAL PROFESSIONALS?

UNDERSTANDING LOWER LEG ANATOMY IN CROSS SECTION IS CRUCIAL FOR DIAGNOSING INJURIES, PLANNING SURGERIES, AND DEVELOPING REHABILITATION STRATEGIES FOR CONDITIONS AFFECTING THE LEG.

HOW CAN CROSS-SECTIONAL ANATOMY OF THE LOWER LEG AID IN SPORTS MEDICINE?

CROSS-SECTIONAL ANATOMY HELPS SPORTS MEDICINE PROFESSIONALS ASSESS INJURIES, DESIGN TARGETED REHABILITATION PROGRAMS, AND IMPROVE ATHLETE PERFORMANCE BY UNDERSTANDING MUSCLE AND TENDON FUNCTION.

WHAT ROLE DO NERVES PLAY IN THE CROSS-SECTIONAL ANATOMY OF THE LOWER LEG?

NERVES IN THE LOWER LEG, SUCH AS THE TIBIAL AND COMMON PERONEAL NERVES, ARE ESSENTIAL FOR MOTOR CONTROL AND SENSORY FEEDBACK, INFLUENCING MOVEMENT AND COORDINATION OF THE LOWER EXTREMITY.

<https://soc.up.edu.ph/15-clip/pdf?trackid=IHR77-7588&title=cornell-small-animal-community-practice.pdf>

□□□□1228 □□□□ : □□□□SHUSHUSHU ...

"Pudding" Japanese Sign Language (JSL) - YouTube

NHK CG □□□□□□□□

□□□□□□□□□□□□□□ - *note*□□□□□

□□□□□□□□□□ - □□□□□□

□□□□□□□ sign language song “pudding” | □□□□□

☐ ☐ ☐ ☐ ☐ ☐ ☐ ☐ ☐ ☐ ☐ ☐ ☐ ☐ ☐ ☐ ☐ | ☐ ☐ ☐ ☐

□□□□□□□□ - YouTube

東京都 | NHK

[illegible]

□□□□□□□□

[illegible]

Jan 2, 2012 · XPGFS brings alive the x-plane atmosphere combining METAR reports and NOAA Weather data for the whole world. Features: - Own METAR interpretation engine. - 8 Layers of ...

Apr 11, 2019 · Hello which weather plugin is the best looking one for Xplane 11? Iam looking for the most realistic weather plugin.

ZHSI - Utilities - X-Plane.Org Forum

Jul 22, 2019 · ZHSI is a glass cockpit software suite for the Zibo Mod B737-800X. This program is free software: you can redistribute it and/or modify it under the terms of the GNU General Public ...

Weather in X-Plane 12 - AviTab Plugin - X-Plane.Org Forum

Oct 3, 2022 · AMD Ryzen™ 7 9800X3D CPU / NVIDIA GIGABYTE RTX 5080 - 64GB RAM with a Samsung Odyssey G9 Neo 49" curved monitor running a 5120 x 1440 resolution

Weather Radar - XP12 & ToLiss A321 - X-Plane.Org Forum

Feb 14, 2023 · Maybe I've missed something obvious, but is the weather radar non-functioning in XP12?

Weather Radar - Thranda Pilatus PC-12 XP12 - X-Plane.Org Forum

Jan 3, 2025 · Hello everyone Concerning the weather radar, is it simulated? I'm asking because I can't get it to work no matter which buttons I press. Nothing happens. Thank you for your ...

Free Snow! Custom Conditions - Utilities - X-Plane.Org Forum

Dec 11, 2024 · Custom Conditions lets you play weather wizard without messing up your METAR data. Works great for those days when x-plane isn't showing any snow/rain/ice, but you clearly ...

Weather Radar - Questions/Discussions - X-Plane.Org Forum

Sep 26, 2024 · Hi there, Flying the 777 has been great, and the system depth and features are stunning. However, I have not been able to find much on weather radar usage in the FCOM or ...

Smooth Weather Script - X-Plane.Org Forum

Sep 28, 2020 · This is a FlyWithLua script that will prevent abrupt/violent weather changes and will make the weather more accurate. It also includes cloud improvements and an option for FPS ...

Terrain radar + Vertical Situation Display - X-Plane.Org Forum

May 24, 2017 · The plugin adds EGPWS terrain display feature (with peaks mode). Now Plugin work in two modes: integration into the navigation display (see the list of supported aircrafts) and ...

Explore the intricate details of lower leg anatomy cross section. Understand its structure and function for better insights. Learn more in our comprehensive guide!

[Back to Home](#)