Lower Extremity Anatomy Bones



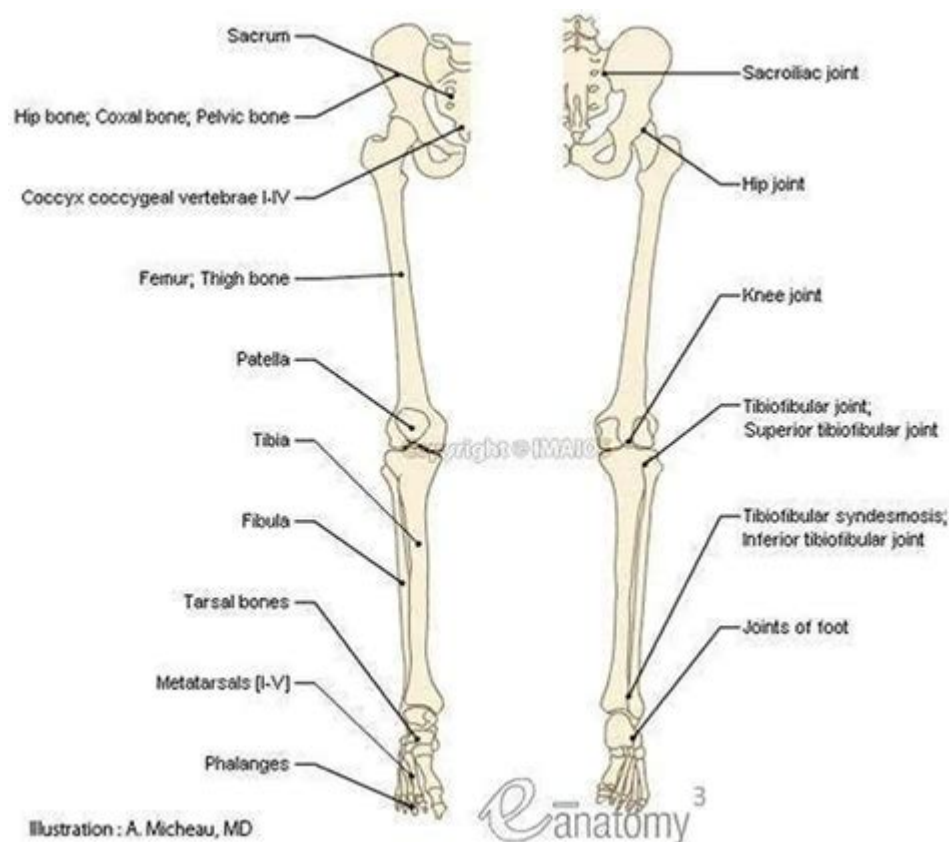

Lower extremity anatomy bones form a crucial part of the human skeletal system, supporting our body weight, facilitating movement, and providing stability. The lower extremities include the pelvis, thighs, legs, and feet. Understanding the bones involved in these areas is essential for various fields, including medicine, physical therapy, and sports science. This article will delve into the individual components of the lower extremity, discussing their anatomical features, functions, and interrelations.

Overview of the Lower Extremity

The lower extremity is composed of several bones that work together to provide mobility and support. The primary regions include:

- Pelvis: Comprising the hip bones and sacrum.
- Thigh: Containing the femur, the longest bone in the body.
- Leg: Consisting of the tibia and fibula.
- Foot: Comprising the tarsals, metatarsals, and phalanges.

Each of these regions plays a vital role in our ability to walk, run, jump, and maintain balance.

The Pelvis

The pelvis is a basin-shaped structure that connects the spine to the lower limbs. It supports the weight of the upper body when sitting and standing and serves as an attachment point for various muscles.

Structure of the Pelvis

The pelvis is made up of several bones:

1. Ilium: The largest part of the pelvis, forming the upper portion.
2. Ischium: The lower and back part of the pelvis, known as the "sit bones."
3. Pubis: The front section of the pelvis that joins at the pubic symphysis.
4. Sacrum: A triangular bone at the base of the spine, connecting to the ilium on either side.

These components come together at the acetabulum, where the femur articulates to form the hip joint.

Functions of the Pelvis

- Weight-bearing: Supports body weight during various activities.
- Movement: Facilitates movement of the legs and hips.
- Protection: Shields internal organs in the pelvic cavity.
- Childbirth: The shape of the pelvis is adapted for childbirth in females.

The Thigh

The thigh consists primarily of one bone: the femur, which is the longest and strongest bone in the human body.

The Femur

The femur is a crucial component of the lower extremity anatomy. Its structure includes:

- Head: The rounded upper part that fits into the acetabulum of the pelvis.
- Neck: The narrowed region below the head, commonly associated with fractures in older adults.
- Greater and Lesser Trochanters: Projections that serve as attachment points for muscles.

- Shaft: The long, straight part of the femur.
- Condyles: The rounded ends that articulate with the tibia at the knee joint.

Functions of the Femur

- Support: Bears the weight of the body during standing and movement.
- Mobility: Allows for a wide range of motion at the hip and knee joints.
- Muscle Attachment: Provides attachment points for various muscles that facilitate movement.

The Leg

The leg is composed of two bones: the tibia and the fibula. These bones play distinct yet complementary roles in lower extremity function.

The Tibia

The tibia, or shinbone, is the larger and more medial of the two leg bones. Its key features include:

- Tibial Plateau: The flat upper surface that articulates with the femur.
- Medial Malleolus: The bony prominence on the inner ankle.
- Shaft: The long, straight portion of the tibia that provides structural support.

The Fibula

The fibula is a thinner bone located laterally to the tibia. Its characteristics include:

- Lateral Malleolus: The bony prominence on the outer ankle.
- Shaft: A long, slender structure that provides support but is not directly involved in weight-bearing.

Functions of the Tibia and Fibula

- Weight-bearing: The tibia bears the majority of the weight during activities such as walking and running.
- Stabilization: The fibula helps stabilize the ankle and supports muscle attachment.
- Movement: Both bones work together to facilitate movement at the knee and ankle joints.

The Foot

The foot is a complex structure consisting of multiple bones that work together to support weight, absorb shock, and enable movement.

Bone Structure of the Foot

The foot comprises three main regions:

1. Tarsals: Seven bones that form the back part of the foot.
 - Talus: Connects the foot to the leg.
 - Calcaneus: The heel bone, providing structure and support.
 - Navicular, Cuboid, and Cuneiforms: Help form the arch of the foot.
2. Metatarsals: Five long bones in the middle part of the foot that connect to the toes.
3. Phalanges: The bones of the toes, with each toe comprising three phalanges (except for the big toe, which has two).

Functions of the Foot Bones

- Weight distribution: Distributes body weight across the foot and provides balance.
- Shock absorption: Cushions impact during activities such as walking and running.
- Mobility: Allows for a wide range of movements, including flexion and extension of the toes.

Conclusion

Understanding the lower extremity anatomy bones provides a foundation for appreciating how our bodies function. The pelvis, thighs, legs, and feet are intricately designed to support our weight, facilitate movement, and maintain balance. Each bone plays a critical role in the overall mechanics of the lower extremity, and any injury or dysfunction can significantly affect mobility and quality of life.

As we continue to explore the complexities of human anatomy, it becomes increasingly clear that the lower extremities are not just structural components; they are vital systems that contribute to our ability to engage with the world around us. Whether you are a healthcare professional, athlete, or simply a curious learner, a thorough understanding of lower extremity anatomy can enhance your appreciation for the remarkable human body.

Frequently Asked Questions

What are the main bones that make up the lower limb?

The main bones of the lower limb include the femur, patella, tibia, fibula, tarsals, metatarsals, and phalanges.

What is the function of the patella in the lower extremity?

The patella, or kneecap, protects the knee joint and improves the leverage of the quadriceps muscle during movement.

How do the tibia and fibula differ in structure and function?

The tibia is the larger, weight-bearing bone of the lower leg, while the fibula is thinner and provides stability to the ankle but does not bear significant weight.

What bones are considered the tarsals in the foot?

The tarsal bones include the calcaneus, talus, navicular, cuboid, and three cuneiform bones (medial, intermediate, and lateral).

What is the role of the metatarsals in the foot's structure?

The metatarsals are the five long bones in the foot that connect the tarsals to the phalanges, providing support and stability for walking and running.

What is the significance of the pelvic girdle in lower extremity anatomy?

The pelvic girdle connects the lower limbs to the axial skeleton, supports the weight of the upper body, and houses organs of the reproductive and urinary systems.

Find other PDF article:

<https://soc.up.edu.ph/14-blur/files?trackid=qHW30-3949&title=congressional-committees-worksheet-answer-key.pdf>

Lower Extremity Anatomy Bones

Meet Piedmont's Rheumatology Team in Georgia | Piedmont ...

See a complete list of our rheumatologists located across Georgia. Piedmont's rheumatology team features experienced specialists in Atlanta, Covington, Ellijay and Peachtree City.

Piedmont Physicians Rheumatology Peachtree City

Piedmont Physicians Rheumatology, located in Peachtree City, offers comprehensive rheumatology services.

Piedmont Physicians at Newnan Professional Center

If you have a minor illness or other health concern, you can receive a diagnosis, treatment plan, and prescriptions (if necessary) by a Piedmont provider in real time.

Piedmont Osteoporosis & Bone Health Center

Call Piedmont Physicians Rheumatology at 404-367-3350. We look forward to the opportunity to care for you. At Piedmont Osteoporosis & Bone Health Center, we use a collaborative team approach to provide comprehensive bone care.

Find a Doctor - Piedmont

Piedmont Physicians at Collier Road 105 Collier Road NW, Suite 2000 Atlanta, GA 30309-1734

Rheumatology Services & Treatments - Piedmont Healthcare

In addition to this, at Piedmont Physicians Rheumatology, we use the latest and most up-to-date treatment strategies to care for our patients and keep abreast of the changing treatment options becoming available to patients with autoimmune diseases by engaging in clinical trials.

Folashade O. Alade, MD - Peachtree City, GA - Piedmont

She went on to complete her Rheumatology Fellowship at Temple University in Philadelphia, PA. She is a current member of the American College of Rheumatology & American Medical Association. In her spare time, Dr. Alade enjoys reading, visiting cultural sites, travel and spending time with her family.

Piedmont Physicians Rheumatology Atlanta

Piedmont Physicians Rheumatology, located in Atlanta, offers comprehensive rheumatology services.

Piedmont Rheumatology

We are dedicated to the diagnosis and treatment of rheumatic diseases, with a special interest in patients with SLE, Rheumatoid Arthritis and Scleroderma. At Piedmont Rheumatology Consultants, our goal is to improve the patient's quality of life.

Georgia Rheumatology Clinic

Dr. Atul Khasnis, Rheumatologist in Peachtree City, GA provides management for various kinds of arthritis aiming to provide quality evidence-based care.

Remove Background Noise with AI in 10 Minutes | Cleanv...

Cleanvoice can help to remove any unwanted background noise from each track of your podcast, keeping ...

Remove Background Noise From Podcast - Media.io

There are several ways to remove background noise from a podcast, including noise reduction software ...

Remove Background Noise from Audio Online - VEED.IO

VEED's AI noise remover instantly eliminates distractions from your recordings — making your audio ...

10 Easy Ways to Remove Background Noise from You...

Jul 14, 2024 · This article will guide you through 10 easy and effective ways to remove background noise from a ...

Background noise removal tips for professional Podcast ...

Jun 26, 2025 · Clear, professional sound helps keep listeners engaged. Fortunately, background noise ...

Explore the intricate details of lower extremity anatomy bones. Understand their functions and significance in movement. Learn more about this essential topic!

[Back to Home](#)