Long Bone Anatomy Labeling



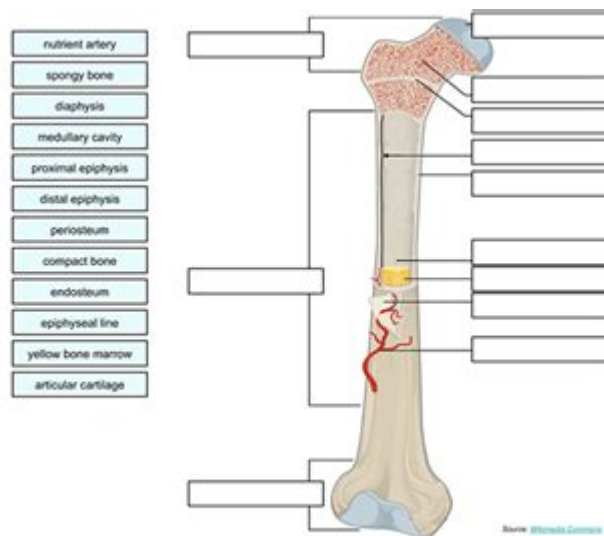

Long bone anatomy labeling is a crucial topic in the field of human anatomy and physiology, particularly for students and professionals in medicine, sports science, and physical therapy. Long bones are essential components of the skeletal system, providing structure, support, and facilitating movement. They are characterized by their elongated shape and play a vital role in the body's overall function. This article will explore the anatomy of long bones, their features, and the significance of each component through detailed labeling and explanations.

Introduction to Long Bones

Long bones are one of the four primary categories of bones in the human body, the others being short bones, flat bones, and irregular bones. They are primarily found in the limbs and are defined by their length being greater than their width. The long bones include:

1. Humerus (upper arm)
2. Radius (forearm)
3. Ulna (forearm)
4. Femur (thigh)
5. Tibia (shin)
6. Fibula (calf)
7. Metatarsals (foot)
8. Metacarpals (hand)
9. Phalanges (fingers and toes)

The structure of long bones is highly specialized for their functions, which include bearing weight, facilitating movement, and storing minerals and fat. Understanding their anatomy is fundamental for

comprehending how the skeletal system operates.

Structure of Long Bones

A long bone consists of several key components that work together to maintain the bone's integrity, strength, and functionality. The primary parts of a long bone include:

- **Diaphysis:** The long, tubular shaft of the bone.
- **Epiphyses:** The ends of the bone, which are usually wider than the diaphysis.
- **Metaphysis:** The region between the diaphysis and the epiphysis, containing the growth plate in children.
- **Articular Cartilage:** The smooth, white tissue that covers the ends of bones, allowing for smooth joint movement.
- **Periosteum:** A dense layer of vascular connective tissue enveloping the bones except at the surfaces of the joints.
- **Endosteum:** A thin membrane lining the inner surface of the bone marrow cavity.
- **Medullary Cavity:** The hollow center of the diaphysis that contains bone marrow.

Diaphysis

The diaphysis is the primary shaft of a long bone, composed of dense and compact bone tissue. It serves several functions:

- **Strength and Support:** The thick walls of the diaphysis provide strength and can withstand the forces exerted on the bone during activities.
- **Hollow Structure:** The medullary cavity within the diaphysis is filled with bone marrow, which is vital for producing blood cells.
- **Attachment for Muscles:** The diaphysis has various bony projections and depressions that serve as points of attachment for muscles and ligaments.

Epiphyses

The epiphyses are located at both ends of a long bone and are typically wider than the shaft. They consist of spongy bone covered by a thin layer of compact bone. Key features include:

- **Articular Surfaces:** The surfaces of the epiphyses are covered with articular cartilage, which reduces friction and absorbs shock in joints.
- **Growth Plates:** In growing individuals, the epiphysis contains the epiphyseal plate (growth plate), a layer

of cartilage that allows for bone growth in length.

- Cancellous Bone: The interior of the epiphysis contains trabecular or cancellous bone, which is lighter and helps in weight distribution.

Metaphysis

The metaphysis is the region of a long bone where the diaphysis and epiphysis meet. This area plays a crucial role during growth:

- Growth Plate Functionality: In children and adolescents, the metaphysis contains the growth plate, which is responsible for the longitudinal growth of the bone.
- Bone Remodeling: After growth is complete, the epiphyseal plate is replaced by the epiphyseal line, signaling the end of bone lengthening.

Articular Cartilage

Articular cartilage covers the ends of long bones at the joints. Its properties include:

- Smooth Surface: Allows for smooth movement between bones at a joint, reducing friction.
- Shock Absorption: Distributes loads across the joint, thereby protecting the underlying bone.

Periosteum

The periosteum is a fibrous membrane that covers the outer surface of long bones. It serves several important functions:

- Protection: Shields the bone from injury and infection.
- Nutrient Supply: Contains blood vessels that supply nutrients to the bone.
- Attachment for Muscles: Provides a surface for tendons and ligaments to attach, aiding in movement.

Endosteum

The endosteum is a thin membrane lining the medullary cavity and serves vital roles:

- Bone Growth and Remodeling: Contains osteoblasts and osteoclasts, which are essential for bone formation and resorption.
- Marrow Support: Supports the bone marrow environment, aiding in the production of blood cells.

Medullary Cavity

The medullary cavity is the central, hollow space within the diaphysis of long bones. Its characteristics include:

- Bone Marrow Storage: Contains yellow marrow in adults, which is primarily composed of fat, and red marrow in children, where blood cells are produced.
- Weight Reduction: The hollow structure reduces the overall weight of the bone, making it easier to move.

Bone Cells Involved in Long Bone Anatomy

Long bones are dynamic structures that are constantly being remodeled. Several types of cells are involved in this process:

1. Osteoblasts: Bone-forming cells that synthesize new bone matrix and facilitate mineralization.
2. Osteoclasts: Cells responsible for bone resorption, breaking down bone tissue to release minerals into the bloodstream.
3. Osteocytes: Mature bone cells embedded within the bone matrix that maintain the bone tissue and communicate with other bone cells.

Functional Importance of Long Bones

Understanding the anatomy of long bones is essential because each component plays a critical role in overall skeletal function. The primary functions of long bones include:

- Support: They provide a framework for the body, enabling posture and physical structure.
- Movement: Long bones serve as levers; muscles attach to them, facilitating movement.
- Mineral Storage: They store important minerals such as calcium and phosphorus, releasing them into the bloodstream as needed.
- Blood Cell Production: The bone marrow within long bones is a key site for the production of red blood cells, white blood cells, and platelets.

Conclusion

In summary, long bone anatomy labeling is a fundamental aspect of understanding the human skeletal system. Each component of a long bone, from the diaphysis to the epiphyses, plays a vital role in supporting

body functions and maintaining overall health. As we delve deeper into the complexities of human anatomy, recognizing the structure and function of long bones will enhance our understanding of movement, growth, and the body's resilience to injury. This knowledge is indispensable for those pursuing careers in healthcare, athletics, and rehabilitation, providing a solid foundation for further exploration of the human body.

Frequently Asked Questions

What are the main parts of a long bone that need to be labeled?

The main parts include the diaphysis, epiphysis, metaphysis, articular cartilage, periosteum, medullary cavity, and endosteum.

How does the diaphysis differ from the epiphysis in long bone anatomy?

The diaphysis is the long central shaft of the bone, primarily composed of compact bone, whereas the epiphysis refers to the rounded ends of the bone, which are typically covered in articular cartilage and contain spongy bone.

What is the function of the periosteum in long bone anatomy?

The periosteum is a dense layer of vascular connective tissue that covers the outer surface of bones, providing protection, nourishment, and serving as an attachment point for muscles and ligaments.

What role does the medullary cavity play in long bones?

The medullary cavity, found within the diaphysis, is primarily responsible for producing and storing bone marrow, which is crucial for hematopoiesis (blood cell formation).

Why is it important to label the articular cartilage in long bone anatomy?

Labeling the articular cartilage is important as it serves to reduce friction at the joints and absorb shock, playing a critical role in joint health and mobility.

What is the significance of the endosteum in long bone anatomy?

The endosteum is a thin membrane lining the medullary cavity, involved in bone growth, repair, and remodeling by housing osteoblasts and osteoclasts.

How can understanding long bone anatomy assist in medical education?

Understanding long bone anatomy is essential for diagnosing fractures, understanding joint mechanics, and performing surgical procedures, making it a key component of medical education.

Find other PDF article:

<https://soc.up.edu.ph/06-link/pdf?trackid=nPk13-0104&title=another-one-bites-the-dust-readworks-answer-key.pdf>

Long Bone Anatomy Labeling

long -

long long long long long [lɒŋ] [lɑːŋ] adj. ...
... ..

as long as -

Jul 13, 2015 · as long as [æz lɒŋ æz] so long as [səʊ lɒŋ æz] [soʊ lɒŋ æz] ...
as long as so long as " " ...

AS LONG AS -

AS LONG AS... AS LONG AS [əz lɒŋ æz] As long as
needed as long as again as As long as Hello ...

-as long as you love me -

Mar 24, 2006 · as long as you love me as long as u love me. although loneliness has
always been a friend of mine. i'm leaving my life in ur ...

as long as -

as long as as long as [æz lɒŋ æz] [æz lɔːŋ æz] 1
As long as I

long -

Aug 3, 2012 · long longer , longest 1 measuring or covering a great length or
distance, or a greater length or distance than usual She had long ...

-

Mar 15, 2015 · A4 " " " " ...
... ..

Taylor swift LONG LIVE -

Taylor swift LONG LIVE Long Live · · · I said
remember this moment ...

How long -

Feb 9, 2011 · How long how long " for+
" " "since+ " "since+ ...

long -

long [lɒŋ] [lɔːŋ] adj. adv. v. n. ...
She was ...

long -

