

Ekg Practice Strips With Answers

1. Assume all rhythms are 6 second strips



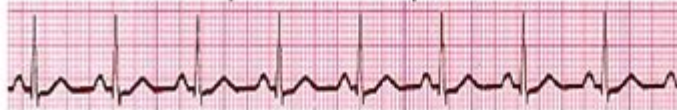

QRS _____ P wave _____ PR interval _____
Rhythm _____ Rate _____ Interpretation: _____

2.



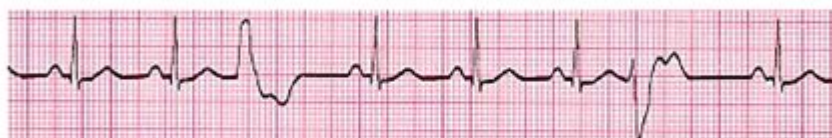

QRS _____ P wave _____ PR interval _____
Rhythm _____ Rate _____ Interpretation: _____

3.



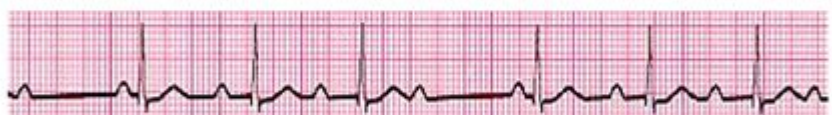

QRS _____ P wave _____ PR interval _____
Rhythm _____ Rate _____ Interpretation: _____

4.



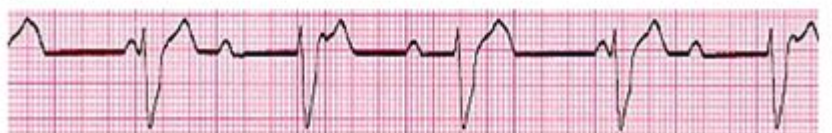

QRS _____ P wave _____ PR interval _____
Rhythm _____ Rate _____ Interpretation: _____

1

EKG practice strips with answers are essential tools for healthcare professionals, particularly those involved in cardiology and emergency medicine. These practice strips allow clinicians to enhance their skills in interpreting electrocardiograms (ECGs or EKGs), which are crucial for diagnosing various cardiac conditions. Understanding how to read EKG strips is vital for timely and accurate patient care, making practice strips an invaluable resource in medical training.

Understanding EKG Basics

Before diving into practice strips, it is essential to have a solid grasp of EKG fundamentals. An EKG records the electrical activity of the heart over

time, producing a waveform that can reveal important information about cardiac health.

Components of an EKG Strip

An EKG strip consists of several key components:

1. P Wave: Represents atrial depolarization.
2. QRS Complex: Indicates ventricular depolarization.
3. T Wave: Reflects ventricular repolarization.
4. PR Interval: The time between the onset of atrial depolarization and the onset of ventricular depolarization.
5. QT Interval: The duration from the start of the Q wave to the end of the T wave.

Standard EKG Leads

An EKG can be recorded using various leads, each providing a different view of the heart's electrical activity. The standard leads include:

- Lead I: Measures the electrical potential between the right arm and left arm.
- Lead II: Measures between the right arm and left leg, often used for rhythm monitoring.
- Lead III: Measures between the left arm and left leg.
- V1-V6: These are precordial leads placed on the chest, providing detailed views of the heart's anterior and lateral walls.

Importance of EKG Practice Strips

EKG practice strips serve multiple purposes for healthcare providers:

- Skill Development: They help practitioners learn to identify normal and abnormal rhythms.
- Diagnostic Training: Strips can simulate various cardiac conditions, allowing for focused diagnosis practice.
- Confidence Building: Regular practice enhances interpretation skills, leading to increased confidence in real-life scenarios.

Types of EKG Practice Strips

Different types of EKG practice strips can be used to enhance learning:

Normal EKG Strips

These strips represent a healthy heart rhythm and are essential for establishing a baseline for interpretation. Common examples include:

- Normal Sinus Rhythm: Regular rhythm with a rate of 60-100 bpm, identifiable P waves before each QRS complex.
- Sinus Bradycardia: A slower rhythm (less than 60 bpm) with a normal P wave structure.

Abnormal EKG Strips

Practicing with abnormal strips is crucial for recognizing potential cardiac issues:

- Atrial Fibrillation: Irregularly spaced QRS complexes with no distinct P waves.
- Ventricular Tachycardia: A rapid heart rate (over 100 bpm) with wide and bizarre QRS complexes.

Sample EKG Practice Strips with Answers

Below are examples of common EKG practice strips, along with questions and answers to facilitate learning.

Strip 1: Normal Sinus Rhythm

Description: Regular rhythm, rate of 72 bpm, P waves followed by QRS complexes.

- Question: What is the heart rate?
- Answer: 72 bpm.
- Question: Is there a visible PR interval?
- Answer: Yes, the PR interval is within normal limits (0.12 - 0.20 seconds).

Strip 2: Atrial Fibrillation

Description: Irregularly irregular rhythm, no discernible P waves, QRS complexes present.

- Question: What is the heart rate?

- Answer: Irregular; cannot be determined accurately.
- Question: What condition does this strip likely indicate?
- Answer: Atrial Fibrillation.

Strip 3: Ventricular Tachycardia

Description: Rapid heart rate, wide QRS complexes, no identifiable P waves.

- Question: What is the heart rate?
- Answer: Approximately 150-200 bpm.
- Question: Is immediate intervention required?
- Answer: Yes, ventricular tachycardia can be life-threatening.

Strip 4: Myocardial Infarction

Description: Elevated ST segments in leads V2 and V3, with T wave inversion.

- Question: What does this strip indicate?
- Answer: Possible Myocardial Infarction (STEMI).
- Question: What should be the immediate action?
- Answer: Activate emergency protocols; the patient requires immediate medical attention.

Common Challenges in EKG Interpretation

Interpreting EKG strips can be challenging, particularly for beginners. Here are some common difficulties:

- Identifying Arrhythmias: Different arrhythmias may present similarly, making it hard to distinguish between them.
- Measuring Intervals: Accurately determining the duration of PR and QT intervals requires practice.
- Recognizing Myocardial Ischemia: Changes in the ST segment can be subtle and require careful evaluation.

Tips for Effective EKG Interpretation Practice

To maximize the benefits of EKG practice strips, consider the following tips:

1. Regular Practice: Dedicate time each week to review and interpret practice

strips.

2. Use Resources: Leverage textbooks, online courses, and simulation software for diverse practice.
3. Collaborate with Peers: Discuss findings with colleagues or mentors to gain different perspectives.
4. Stay Updated: Keep abreast of new guidelines and changes in EKG interpretation standards.

Conclusion

In summary, EKG practice strips with answers are a vital educational resource for healthcare professionals aiming to master EKG interpretation. By understanding the components of EKGs, familiarizing yourself with normal and abnormal rhythms, and practicing regularly with examples, you can enhance your skills and confidence in diagnosing cardiac conditions. This knowledge not only improves individual competency but ultimately contributes to better patient care outcomes in clinical settings.

Frequently Asked Questions

What is an EKG practice strip?

An EKG practice strip is a sample electrocardiogram recording used for educational purposes, allowing healthcare professionals to learn how to read and interpret heart rhythms.

Why is it important to practice with EKG strips?

Practicing with EKG strips is crucial for developing the skills needed to accurately identify normal and abnormal heart rhythms, which can be vital for patient diagnosis and treatment.

What are common abnormalities seen in EKG practice strips?

Common abnormalities include atrial fibrillation, ventricular tachycardia, ST elevation, and bundle branch blocks, among others.

How can I effectively study EKG practice strips?

Effective study methods include reviewing strips with a mentor, using flashcards for different rhythms, and completing online quizzes or simulations that provide immediate feedback.

What is the significance of the P wave in EKG interpretation?

The P wave represents atrial depolarization, and its presence and morphology can help identify atrial enlargement or conduction issues.

How do you identify a normal sinus rhythm on an EKG strip?

A normal sinus rhythm is characterized by a consistent rhythm, a P wave preceding each QRS complex, a heart rate of 60-100 bpm, and a regular spacing between beats.

What tools can assist in EKG interpretation practice?

Tools such as EKG simulators, mobile apps, and online courses provide interactive ways to practice and reinforce EKG interpretation skills.

What is the role of the QRS complex in EKG analysis?

The QRS complex represents ventricular depolarization and is crucial for assessing the heart's electrical activity and identifying potential conduction issues.

How often should healthcare professionals practice EKG interpretation?

Healthcare professionals should regularly practice EKG interpretation to stay proficient, ideally incorporating review sessions weekly or monthly.

What resources are available for accessing EKG practice strips?

Resources include online medical education platforms, EKG textbooks, nursing and medical school study guides, and various EKG interpretation apps.

Find other PDF article:

<https://soc.up.edu.ph/20-pitch/Book?trackid=Pwu38-6437&title=essentials-of-sociology-8th-edition-free.pdf>

Ekg Practice Strips With Answers

Oct 6, 2024 · _____"_____ (Ekg)"_____ ...

Master EKG interpretation with our comprehensive guide on EKG practice strips with answers. Enhance your skills today! Learn more for expert insights.

[Back to Home](#)