Dog Anatomy Right Side



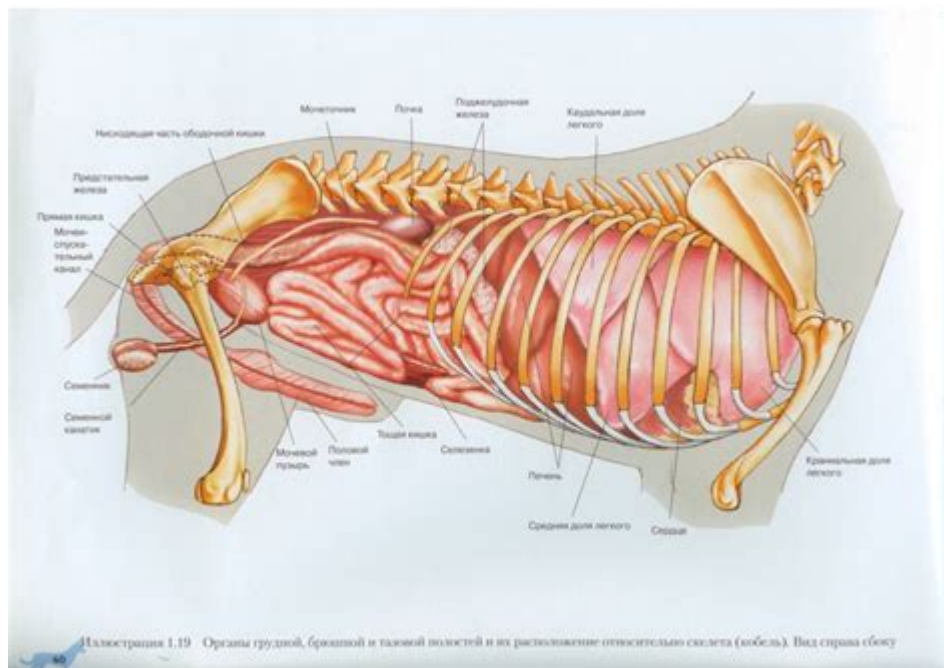

Dog anatomy right side is a fascinating subject that encompasses various systems and structures that contribute to a dog's overall health and functionality. Understanding the anatomy of dogs, particularly the right side, can be incredibly useful for pet owners, veterinarians, and animal enthusiasts. This article will explore the different components of dog anatomy, focusing on the right side, including skeletal, muscular, cardiovascular, respiratory, and digestive systems.

Skeletal Anatomy on the Right Side

The skeletal system provides structure and support to a dog's body. The right side of a dog's skeleton comprises numerous bones that together allow for movement, protection of vital organs, and housing of bone marrow.

Major Bones on the Right Side

1. Scapula: The shoulder blade connects the front leg to the body. It allows for a range of motion.
2. Humerus: This bone connects the shoulder to the elbow joint and allows the forelimb to move.
3. Radius and Ulna: These two bones make up the forearm. The radius is located on the outer side (thumb side) of the forelimb, while the ulna is on the inner side.
4. Carpals: The wrist bones of the forelimb consist of multiple small bones that allow flexibility and movement.
5. Metacarpals: These are the long bones in the paw that connect to the digits (toes).
6. Phalanges: The toe bones, which provide structure and support for the dog's paws.

Pelvic and Hind Limb Bones

On the right side, the hind limb includes:

1. Pelvis: The pelvic bone connects the spine to the hind limbs and provides protection for the reproductive organs and lower digestive tract.
2. Femur: The thigh bone connects the pelvis to the knee joint, allowing for movement and weight support.
3. Patella: The kneecap protects the knee joint and aids in the extension of the leg.
4. Tibia and Fibula: The tibia (shin bone) is the main weight-bearing bone in the lower leg, while the fibula is smaller and runs parallel to the tibia.
5. Tarsals: The ankle bones allow for flexibility and movement.
6. Metatarsals and Phalanges: Similar to the front legs, these bones form the structure of the hind paw.

Muscular Anatomy on the Right Side

The muscular system allows for movement and stability in dogs. Muscles work in pairs to facilitate movement through contraction and relaxation.

Major Muscle Groups on the Right Side

1. Shoulder Muscles: Including the supraspinatus and infraspinatus, these muscles assist in lifting and rotating the forelimb.
2. Forearm Muscles: The extensors and flexors of the forearm control the movement of the paw.
3. Chest Muscles: The pectoral muscles help in the movement of the forelimbs toward the body.
4. Hip Muscles: Muscles such as the gluteus maximus and iliopsoas are essential for hind leg movement and stability.
5. Thigh Muscles: Quadriceps and hamstrings facilitate the extension and flexion of the knee, respectively.
6. Calf Muscles: The gastrocnemius and soleus muscles support movement in the hind limb.

Cardiovascular System on the Right Side

The cardiovascular system is crucial for transporting blood, oxygen, and nutrients throughout the dog's body.

Heart and Blood Vessels

1. Heart: The heart is located in the thoracic cavity, slightly to the left but still plays a central role in the right side's blood flow. It consists of four chambers: left atrium, right atrium, left ventricle, and right ventricle.

2. Aorta: This major artery originates from the left ventricle and branches off to supply blood to both sides of the body.
3. Vena Cava: The superior and inferior vena cava return deoxygenated blood to the right atrium from the upper and lower parts of the body, respectively.
4. Pulmonary Arteries and Veins: The right ventricle pumps blood to the lungs through the pulmonary arteries, while oxygenated blood returns to the left atrium via the pulmonary veins.

Respiratory System on the Right Side

The respiratory system enables dogs to breathe, delivering oxygen to the bloodstream and removing carbon dioxide.

Major Components of the Respiratory System

1. Nasal Cavity: Located on the right side, it warms and humidifies the air before it enters the lungs.
2. Trachea: The windpipe carries air from the throat to the bronchi and is located centrally but branches off to the right and left bronchi.
3. Bronchi: The right main bronchus is wider and shorter than the left, leading air directly into the right lung.
4. Lungs: The right lung has three lobes (cranial, middle, and caudal), allowing for efficient gas exchange. The structure of the right lung is essential for overall respiratory health.

Digestive System on the Right Side

The digestive system processes food and absorbs nutrients while eliminating waste.

Key Organs and Their Functions

1. Liver: The liver is primarily located on the right side and plays a vital role in detoxification, metabolism, and the production of bile.
2. Gallbladder: This small organ stores bile produced by the liver, aiding in fat digestion.
3. Pancreas: Located near the liver, it produces digestive enzymes and hormones, including insulin.
4. Intestines: The small intestine consists of the duodenum, jejunum, and ileum, while the large intestine includes the cecum and colon, which are also located on the right side.

Conclusion

Understanding the **dog anatomy right side** provides valuable insights into a dog's health and wellbeing. From the skeletal and muscular systems that support movement to the cardiovascular, respiratory, and digestive systems that sustain life, each component plays a critical role. Pet owners

and enthusiasts can benefit from this knowledge, allowing for better care, prompt medical attention, and a deeper appreciation for the complexity of canine anatomy. Engaging with a veterinarian for any concerns related to the anatomy or health of a dog is always advisable, as they can provide expert guidance tailored to individual needs.

Frequently Asked Questions

What are the key components of a dog's right side anatomy?

The key components include the right forelimb (shoulder, elbow, and wrist), the right side of the rib cage, the right lung, the right kidney, and parts of the right gastrointestinal tract such as the stomach and intestines.

How does the anatomy of a dog's right side differ from its left?

In general, the anatomy of the right and left sides of a dog is symmetrical, but some organs, like the heart and liver, may have slight differences in position or size due to how they are oriented in the body.

What bones are found in a dog's right forelimb?

The right forelimb contains several bones, including the scapula (shoulder blade), humerus (upper arm), radius and ulna (forearm), and carpal bones (wrist).

Which muscles are primarily located on the right side of a dog's body?

Key muscles on the right side include the deltoid (shoulder), triceps (back of the upper arm), biceps (front of the upper arm), and various muscles in the chest and abdomen.

What are the common health issues related to the right side of a dog's body?

Common health issues may include right-sided heart failure, injuries to the right forelimb, or conditions affecting the right lung or kidney.

How can you assess the health of a dog's right side anatomy?

You can assess health by observing mobility, checking for swelling or pain in the right forelimb, listening for abnormal lung sounds, and examining the abdomen for any signs of discomfort or bloating.

What role do the right side organs play in a dog's overall health?

The right side organs, including the right lung and kidney, are crucial for respiration, filtration of blood, and digestion, all of which are vital for maintaining overall health.

How does a dog's right side anatomy affect its movement?

The right side anatomy, particularly the muscles and joints of the right forelimb, plays a significant role in movement, balance, and agility, impacting how the dog runs, jumps, and plays.

Find other PDF article:

<https://soc.up.edu.ph/61-page/pdf?ID=gnO45-6222&title=the-secret-history-of-las-vegas.pdf>

Dog Anatomy Right Side

DogForum.de das große rasseunabhängige Hundeforum

DogForum.de das große rasseunabhängige Hundeforum Großes rasseunabhängiges Hundeforum mit zahlreichen Themen rund um Hunde, Hundeerziehung, Medizin, Hundesport ...

DOG (狗) 狗 - Cambridge Dictionary

DOG□□□□, □□□□□□□□□□□□□□□□□□□□, □, □□□□□□□□□□;□□□, □□, □□, □□;□□, □□, □□□□□□□□□□

Forum - DogForum.de das große rasseunabhängige Hundeforum

4 days ago · Großes rasseunabhängiges Hundeforum mit zahlreichen Themen rund um Hunde, Hundeerziehung, Medizin, Hundesport und Hundeernährung.

dog puppy

```

#####          #####          #####
dog#####puppy##### "Dog"#####

```

□□□□□□□□□□□□□□ - □□

```
APP3D
...

```

dog puppy -

00000000 00000001 1100000000 00
 0000000000 0000 0000 0000 nine 00 00000000nine00 000000 dog 00 00000000 00000000000000 00000000000000 000000
 000000 ...

□□□□□27□□□□□□□□□□

Sep 22, 2022 · 27

DOG | Cambridge English Dictionary

DOG 狗, 犬, DOG 犬 犬: 1. a common animal with four legs, especially kept by people as a pet or to hunt or guard things.... 狗狗 狗狗.

DOG | translate English to German - Cambridge Dictionary

DOG translate: der Hund, Rüde-..., nachspüren. Learn more in the Cambridge English-German Dictionary.

DOG | translation to Mandarin Chinese: Cambridge Dict.

DOG translations: □□, □□□□□□□□□□□□□□□□, □, □□□□□□□□□□;□□□, □□, □□, □□ ...

DogForum.de das große rasseunabhängige Hundeforum Großes rasseunabhängiges Hundeforum mit zahlreichen Themen rund um Hunde, Hundeerziehung, Medizin, Hundesport ...

[illegible]

4 days ago · Großes rasseunabhängiges Hundeforum mit zahlreichen Themen rund um Hunde, Hundeerziehung, Medizin, Hundesport und Hundeernährung.

dog puppy "Dog"

APP 3D ...

九九九九九九 九九 九九 九九 nine 九九 九九九九nine九九 九九 dog 九九 九九九九 九九九九九九九九 九九九九九九九九 九九
 九九九九 ...

[illegible]

DOG 狗, 犬, DOG 犬: 1. a common animal with four legs, especially kept by people as a pet or to hunt or guard things.... 狗狗 狗狗.

DOG translate: der Hund, Rüde-..., nachspüren. Learn more in the Cambridge English-German Dictionary.

DOG translations: 00, 00000000000000000000, 0, 000000000000;000, 00, 00, 00 ...

[Back to Home](#)