

Diagram Of Foot Anatomy

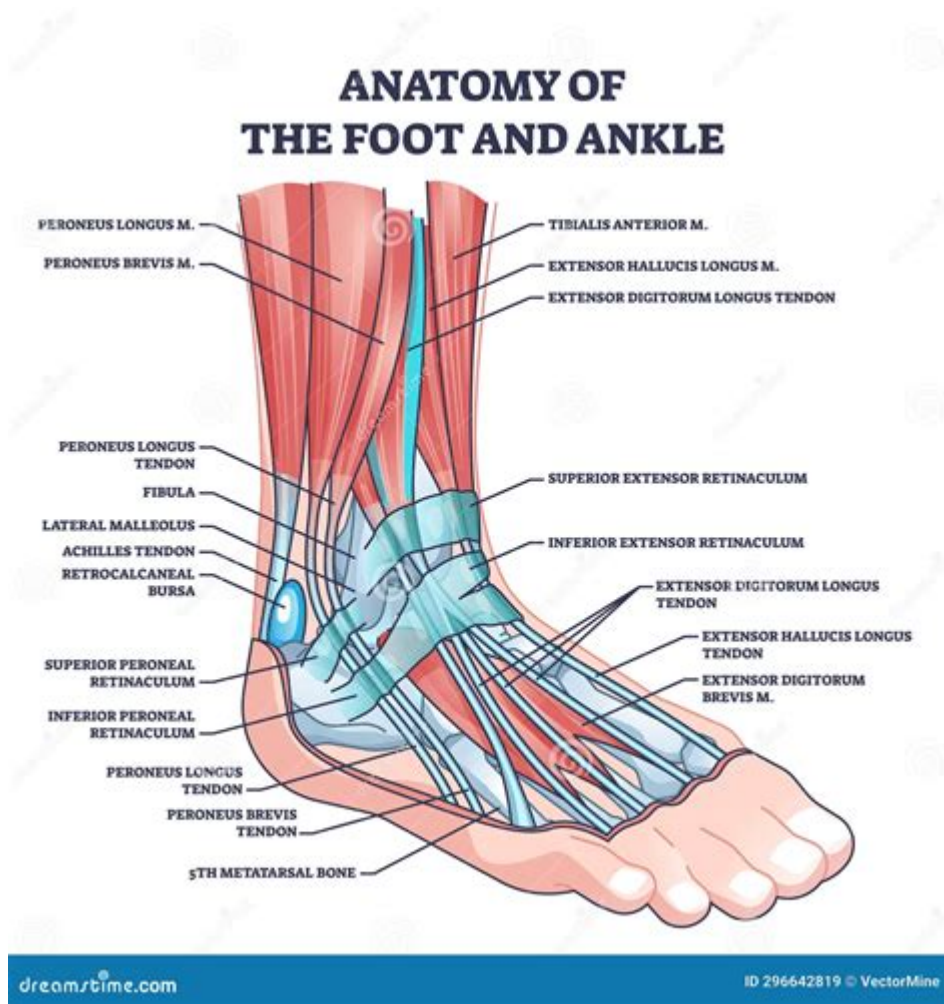

Diagram of foot anatomy is an essential tool for understanding the complex structure and function of one of the most vital parts of the human body. The foot is an intricate system of bones, muscles, tendons, ligaments, and nerves, all working together to provide support, balance, and mobility. In this article, we'll delve into the detailed anatomy of the foot, exploring its components and their significance, while also analyzing how this knowledge can be beneficial for various applications, from sports medicine to everyday foot care.

Understanding the Foot Anatomy

The human foot consists of 26 bones, 33 joints, and over 100 muscles, tendons, and ligaments. This intricate design helps the foot to absorb shock, adapt to various surfaces, and propel the body forward during movement. The foot can be divided into three main sections:

- **Forefoot**
- **Midfoot**

- **Hindfoot**

Each section plays a crucial role in overall foot function and stability.

The Three Sections of the Foot

1. Forefoot

The forefoot comprises the toes and the five long bones known as the metatarsals. Each toe consists of three phalanges, except for the big toe, which has two. The forefoot's primary functions include:

- Providing balance and stability during standing and walking.
- Allowing for push-off during movement.
- Helping absorb shock and distributing weight.

The forefoot is also critical for grip and provides sensory feedback to the body about the walking surface.

2. Midfoot

The midfoot consists of five tarsal bones: the navicular, cuboid, and three cuneiform bones. This section acts as a flexible arch that supports the body's weight and absorbs shock. The midfoot's functions include:

- Providing stability and flexibility to the foot.
- Supporting the arch of the foot, which is crucial for weight distribution.
- Accommodating various movements and changes in walking surfaces.

The midfoot's ability to adapt to different terrains is essential for athletes and individuals who engage in physical activities.

3. Hindfoot

The hindfoot consists of the talus and calcaneus (heel bone). The talus connects the foot to the ankle, while the calcaneus acts as the primary weight-bearing bone of the foot. Key functions of the hindfoot include:

- Facilitating ankle movement and providing stability.
- Supporting the body's weight during standing and walking.
- Absorbing impact during activities such as running and jumping.

The hindfoot plays a vital role in maintaining balance and alignment, making it essential for overall foot health.

The Ligaments and Tendons of the Foot

The foot contains numerous ligaments and tendons that provide support and facilitate movement. Understanding these structures can help in preventing injuries and improving foot health.

1. Ligaments

Ligaments are tough, fibrous tissues that connect bones to other bones. In the foot, they play a significant role in maintaining stability and supporting the arches. Key ligaments include:

- **Plantar fascia:** A thick band of tissue that supports the arch and absorbs shock.
- **Deltoid ligament:** A group of ligaments on the inner ankle that provides stability.
- **Spring ligament:** Supports the arch of the foot and connects the calcaneus to the navicular bone.

These ligaments are essential for preventing excessive movement and maintaining the foot's structural integrity.

2. Tendons

Tendons connect muscles to bones and are crucial for foot movement. Key tendons in the foot include:

- **Achilles tendon:** Connects the calf muscles to the heel, allowing for walking and running.
- **Tibialis anterior tendon:** Involved in dorsiflexion (lifting the foot upwards).
- **Peroneal tendons:** Help stabilize the foot when walking or running on uneven surfaces.

Understanding the role of these tendons can aid in recognizing symptoms of strain or injury.

Common Foot Conditions and Injuries

Knowing the anatomy of the foot allows for better understanding and management of various foot conditions. Here are some common issues:

- **Plantar fasciitis:** Inflammation of the plantar fascia, causing heel pain.
- **Achilles tendonitis:** Overuse injury resulting in pain along the Achilles tendon.
- **Flat feet:** A condition where the arch of the foot collapses, leading to pain and discomfort.
- **Sprains and strains:** Injuries to ligaments or muscles due to overstretching or tearing.

Recognizing symptoms early can lead to effective treatment and prevention strategies.

Importance of Foot Care

Understanding the **diagram of foot anatomy** is crucial not only for medical professionals but also for the general public. Here are some tips for maintaining foot health:

1. **Wear Proper Footwear:** Choose shoes that provide adequate support and cushioning.
2. **Practice Good Hygiene:** Keep feet clean and dry to prevent infections.
3. **Stretch Regularly:** Incorporate foot and calf stretches into your routine to improve flexibility.
4. **Monitor Foot Health:** Pay attention to any changes in your feet, such as pain or swelling.
5. **Consult a Specialist:** Seek professional advice for persistent foot problems.

By prioritizing foot care, individuals can enhance their overall well-being, improve mobility, and prevent injuries.

Conclusion

The **diagram of foot anatomy** serves as a fundamental reference for understanding the complex structure and function of the foot. By comprehending the various components, including bones, ligaments, and tendons, individuals can appreciate the importance of foot health and take proactive measures to prevent injuries. Whether for athletic performance or daily activities, maintaining foot well-being is essential for an active and healthy lifestyle.

Frequently Asked Questions

What are the main components of the foot anatomy diagram?

The main components include bones, ligaments, tendons, muscles, and nerves that make up the structure and function of the foot.

How many bones are in the human foot as depicted in an anatomy diagram?

There are 26 bones in the human foot, including the tarsals, metatarsals, and phalanges.

What is the significance of ligaments in the foot anatomy diagram?

Ligaments provide stability and support to the foot by connecting bones and helping to maintain its structure.

How do tendons function in the anatomy of the foot?

Tendons connect muscles to bones and facilitate movement by transmitting the force generated by muscles.

What role do the arches of the foot play, as shown in an anatomy diagram?

The arches of the foot distribute body weight, absorb shock, and provide flexibility and balance during movement.

Why is understanding foot anatomy important for health professionals?

Understanding foot anatomy helps health professionals diagnose and treat foot-related conditions and injuries effectively.

Find other PDF article:

<https://soc.up.edu.ph/39-point/Book?docid=dMm77-1278&title=mass-society-theory-examples.pdf>

Diagram Of Foot Anatomy

graph|chart|diagram|form|table|circuit diagram|graph paper. Chart is a diagram, picture, or graph which is intended to make information easier to understand. ...

graph|chart|diagram|form|table|circuit diagram|graph paper. Chart is a diagram, picture, or graph which is intended to make information easier to understand. ...

chart|diagram|graph|figure|circuit diagram|graph paper. Chart is a diagram, picture, or graph which is intended to make information easier to understand. ...

graph|chart|diagram|form|table|circuit diagram|graph paper. Chart is a diagram, picture, or graph which is intended to make information easier to understand. ...

Feb 10, 2025 · Chart|diagram|graph|figure|circuit diagram|graph paper. Chart is a diagram, picture, or graph which is intended to make information easier to understand. ...

table|graph|diagram|chart|figure|circuit diagram|graph paper. Chart is a diagram, picture, or graph which is intended to make information easier to understand. ...

graph|chart|diagram|form|table|circuit diagram|graph paper. Chart is a diagram, picture, or graph which is intended to make information easier to understand. ...

Aug 14, 2024 · "schematic diagram" is a diagram, picture, or graph which is intended to make information easier to understand. ...

table,diagram,chart,graph|circuit diagram|graph paper. Chart is a diagram, picture, or graph which is intended to make information easier to understand. ...

Bode Plot|circuit diagram|graph paper. Chart is a diagram, picture, or graph which is intended to make information easier to understand. ...

graph|chart|diagram|form|table|circuit diagram|graph paper. Chart is a diagram, picture, or graph which is intended to make information easier to understand. ...

graph|chart|diagram|form|table|circuit diagram|graph paper. Chart is a diagram, picture, or graph which is intended to make information easier to understand. ...

