# Cross Sectional Anatomy Lower Leg



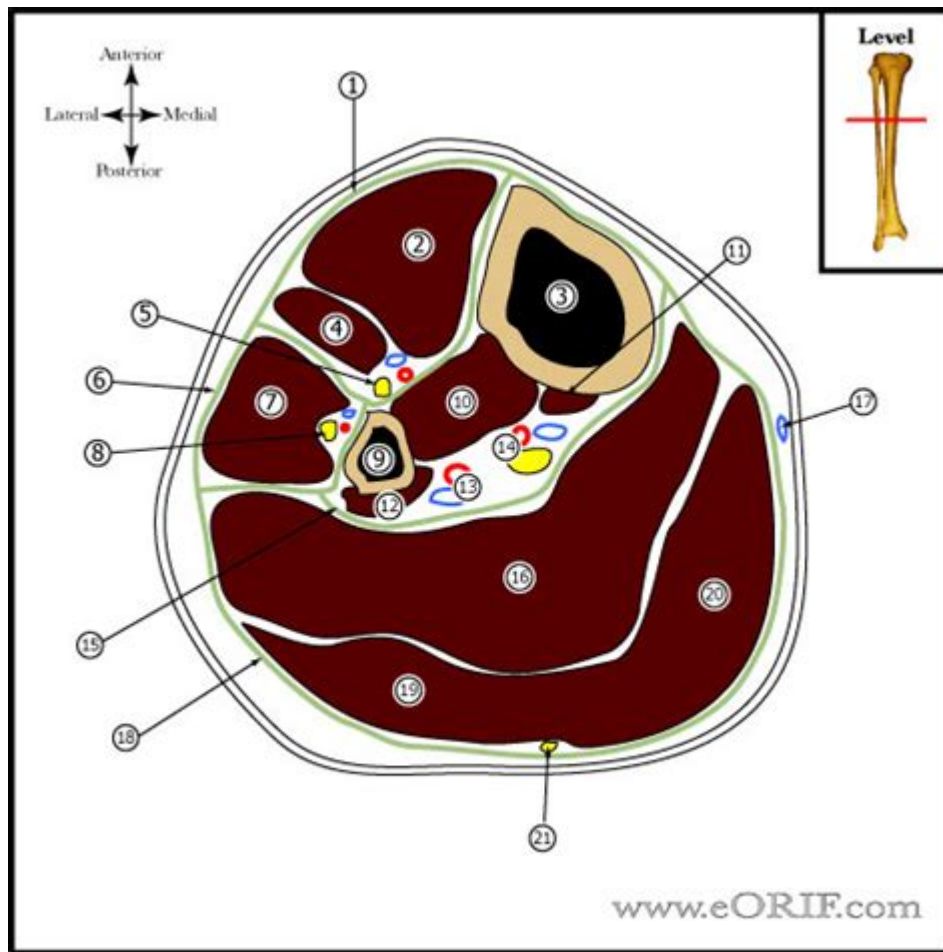

Cross sectional anatomy lower leg is an essential area of study in medical science, particularly in fields such as anatomy, radiology, and orthopedics. Understanding the cross-sectional anatomy of the lower leg provides critical insights into the structure and function of the various tissues, muscles, bones, and blood vessels that comprise this region. This article will explore the anatomy of the lower leg in detail, including its components, their relationships, and clinical relevance.

## Overview of Lower Leg Anatomy

The lower leg, also known as the crus, extends from the knee to the ankle. It is primarily composed of two long bones, the tibia and fibula, as well as numerous muscles, tendons, nerves, and blood vessels. The lower leg is divided into compartments that house specific muscle groups and associated

structures.

## Bones of the Lower Leg

1. Tibia: The tibia, or shinbone, is the larger and stronger of the two bones in the lower leg. It is located medially and bears most of the weight of the body. The tibia has several key features:

- Medial Condyle and Lateral Condyle: The upper ends of the tibia that articulate with the femur.
- Tibial Tuberosity: The anterior prominence where the patellar ligament attaches.
- Medial Malleolus: The bony prominence on the inside of the ankle.

2. Fibula: The fibula is the thinner bone located laterally to the tibia. Although it does not bear significant weight, it serves as an important site for muscle attachment and stabilizes the ankle joint.

- Head of the Fibula: The upper end that articulates with the tibia.
- Lateral Malleolus: The bony prominence on the outside of the ankle.

## Muscles of the Lower Leg

The muscles of the lower leg are divided into four primary compartments: anterior, lateral, superficial posterior, and deep posterior.

1. Anterior Compartment: This compartment includes muscles primarily responsible for dorsiflexion (lifting the foot upward) and toe extension.

- Tibialis Anterior: Responsible for dorsiflexion and inversion of the foot.
- Extensor Hallucis Longus: Extends the big toe and assists with dorsiflexion.
- Extensor Digitorum Longus: Extends the lateral four toes and aids in dorsiflexion.
- Fibularis Tertius: Dorsiflexes and everts the foot.

2. Lateral Compartment: This compartment contains muscles that primarily evert the foot.

- Fibularis Longus: Everts the foot and assists in plantar flexion.

- Fibularis Brevis: Evert the foot and provides lateral stability.

3. Superficial Posterior Compartment: This compartment contains muscles primarily involved in plantar flexion.

- Gastrocnemius: The largest calf muscle, which flexes the knee and plantar flexes the foot.
- Soleus: Works with the gastrocnemius to plantar flex the foot, especially during standing and walking.
- Plantaris: A small muscle that assists with knee flexion and plantar flexion.

4. Deep Posterior Compartment: This compartment contains muscles that contribute to plantar flexion and toe flexion.

- Tibialis Posterior: Involved in plantar flexion and inversion of the foot.
- Flexor Digitorum Longus: Flexes the lateral four toes.
- Flexor Hallucis Longus: Flexes the big toe and assists with plantar flexion.
- Popliteus: Unlocks the knee joint and allows for flexion.

## Nerves of the Lower Leg

The primary nerve that supplies the lower leg is the sciatic nerve, which bifurcates into the common fibular (peroneal) nerve and the tibial nerve.

1. Common Fibular Nerve: This nerve travels laterally around the fibula and divides into:

- Deep Fibular Nerve: Supplies the anterior compartment muscles and provides sensation to the skin between the first and second toes.
- Superficial Fibular Nerve: Supplies the lateral compartment muscles and provides sensation to the dorsum of the foot.

2. Tibial Nerve: This nerve runs down the posterior compartment and supplies the muscles in both the superficial and deep posterior compartments. It also provides sensation to the plantar surface of the foot.

## Blood Supply of the Lower Leg

The blood supply to the lower leg is primarily provided by branches of the popliteal artery, which bifurcates into the anterior tibial artery and posterior tibial artery.

1. Anterior Tibial Artery: Supplies the anterior compartment and continues down to become the dorsalis pedis artery at the ankle.
2. Posterior Tibial Artery: Supplies the posterior compartment and gives rise to the fibular artery, which serves the lateral compartment.

## Cross-Sectional Anatomy of the Lower Leg

Understanding the cross-sectional anatomy of the lower leg is crucial for assessing injuries and planning surgical interventions. Cross-sectional imaging techniques such as MRI, CT scans, and ultrasound can provide detailed insights into the various structures within the lower leg.

### Cross-Sectional Views

#### 1. At the Level of the Mid-Tibia:

- The tibia is centrally located, with the fibula positioned laterally.
- The anterior compartment muscles (tibialis anterior, extensor hallucis longus, extensor digitorum longus) are visible anteriorly.
- The deep posterior compartment muscles (tibialis posterior, flexor digitorum longus, flexor hallucis longus) are located posteriorly and medially.
- The neurovascular bundle (tibial nerve, posterior tibial artery) can be identified posterior to the tibia.

#### 2. At the Level of the Ankle:

- The medial and lateral malleoli are visible.

- The tendons of the posterior compartment (flexor digitorum longus, flexor hallucis longus, tibialis posterior) can be seen as they pass behind the medial malleolus.
- The extensor tendons (extensor hallucis longus, extensor digitorum longus) are visible on the anterior side.

## **Clinical Relevance of Cross-Sectional Anatomy**

1. Injury Assessment: Understanding the anatomy helps in diagnosing lower leg injuries such as fractures, muscle tears, and ligament injuries.
2. Surgical Planning: Surgeons rely on cross-sectional anatomy for procedures like fasciotomy, tendon repairs, and orthopedic surgeries.
3. Pathology: Conditions such as compartment syndrome, vascular diseases, and nerve entrapments can be evaluated through cross-sectional imaging.

## **Conclusion**

The cross sectional anatomy lower leg is a complex interplay of bones, muscles, nerves, and blood vessels that work together to facilitate movement and support the body. A thorough understanding of this anatomy is essential for medical professionals in various fields, from physical therapy to surgery. By employing advanced imaging techniques, healthcare providers can accurately assess and treat conditions affecting the lower leg, ultimately improving patient outcomes.

## **Frequently Asked Questions**

**What are the primary anatomical structures observed in cross-**

## **sectional anatomy of the lower leg?**

The primary structures include the tibia and fibula bones, muscles such as the gastrocnemius and soleus, blood vessels like the anterior tibial artery, and nerves including the common peroneal nerve.

## **How does cross-sectional imaging aid in diagnosing lower leg injuries?**

Cross-sectional imaging, such as MRI or CT scans, provides detailed views of soft tissue, bone, and vascular structures, helping to identify fractures, muscle tears, and other injuries.

## **What role do the compartments of the lower leg play in cross-sectional anatomy?**

The lower leg is divided into four compartments: anterior, lateral, superficial posterior, and deep posterior, each containing specific muscles, nerves, and blood vessels, which can be assessed in cross-sectional imaging.

## **What is the significance of the anterior tibial artery in lower leg cross-sectional anatomy?**

The anterior tibial artery supplies blood to the anterior compartment of the leg and is crucial for the vascular assessment in lower leg injuries and conditions.

## **How can cross-sectional imaging help in planning surgical interventions in the lower leg?**

It allows surgeons to visualize the relationships between bones, muscles, and vascular structures, aiding in precise planning for procedures like fracture fixation or fasciotomies.

## **What common pathologies can be identified through cross-sectional anatomy of the lower leg?**

Common pathologies include fractures, compartment syndrome, tendon ruptures, muscle strains, and

vascular diseases such as deep vein thrombosis.

## **Why is knowledge of cross-sectional anatomy important for physical therapists treating lower leg injuries?**

Understanding the precise anatomy helps therapists design effective rehabilitation programs and avoid exacerbating injuries during treatment.

## **What imaging techniques are most commonly used for cross-sectional anatomy of the lower leg?**

MRI and CT scans are the most common imaging techniques used, as they provide high-resolution images of both bony and soft tissue structures.

## **How does the location of the fibula impact cross-sectional anatomy considerations?**

The fibula is located laterally and does not bear weight; its position is crucial for understanding ligament attachments and the assessment of lateral ankle stability.

## **What is the importance of identifying the deep vein system in lower leg cross-sectional imaging?**

Identifying the deep veins is essential for diagnosing conditions like deep vein thrombosis, which can lead to serious complications if not treated promptly.

Find other PDF article:

<https://soc.up.edu.ph/06-link/Book?trackid=gxd74-4051&title=ancient-greece-map-worksheet-answer-key.pdf>

## **Cross Sectional Anatomy Lower Leg**

## **Southwest Airlines | Airline Tickets and Low Fares**

Find low fares to top destinations and plan your travel today. Book Southwest flights, rental cars, and hotels on southwest.com.

### *Book a Flight | Southwest Airlines*

Find the best Southwest Airlines flight deals and book cheap flights with flexible travel options and no change fees.

### *Manage Flight Reservation | Southwest Airlines*

Manage your Southwest flight reservation here. Check in online, print your boarding pass, and share your flight itinerary using your confirmation number.

## **Flying With Southwest | Southwest Airlines**

Everything you need to know before your first time flying with Southwest Airlines. Find out what makes us different when you book, board, and fly with Southwest.

## **Check Flight Status | Southwest Airlines**

Get up-to-date flight information and sign up for flight status alerts.

### *Check in for your Flight Reservation | Southwest Airlines*

Check in to your Southwest Airlines flight online or with our mobile app. Find information about your upcoming flight reservation here.

### *Low Fare Calendar - Southwest Airlines*

Visit Southwest.com to view the Southwest low fare calendar and find the cheapest airfare of the season. Book your next flight with Southwest Airlines and save.

## **Online Booking | Southwest Airlines**

You can book one-way or roundtrip flights on Southwest.com ® for up to nine Passengers at a time. Enter your origin, destination, and date (s) of travel to view available flights and fares.

### *My Account | Southwest Airlines*

Manage your Southwest Airlines account, view rewards, and update personal information all in one place.

## **Southwest Mobile App | Southwest Airlines**

Download the Southwest mobile app, which makes it easy to check in for your flight, get your mobile boarding pass, access Live Chat, and more.

### How to Get Help in Windows 11 (12 Ways) - oTechWorld

Apr 14, 2024 · Here are 12 ways with a detailed guide on how to get help in Windows 11 to solve Windows OS-related problems, issues, and errors.

## **How to Get Help in Windows 11 ( 10 Ways ) [ Solved ] - Techworm**

Oct 23, 2024 · Learn to troubleshoot your Windows problems with onboard support using the following ways that we have gathered from the Microsoft support team, different help forums, ...

## **How to get help in Windows - Microsoft Support**

Search for help on the taskbar, use the Tips app, select the Get help link in the Settings app, or go to support.microsoft.com/windows.



*How to Get Help in Windows 11 (6 Methods) - Beebom*

Jul 22, 2022 · In this guide, we have added six different ways to get help with your Windows 11 PC. You can chat with the Windows 11 support team, get a call from them, or make an in ...

How To Get Help In Windows 11 (All Methods)

Jul 4, 2025 · Learn how to get help in Windows 11 with built-in support tools, troubleshooting guides, and Microsoft's virtual assistant for quick problem resolution

**How to Get Help in Windows 11: A Step-by-Step Guide**

May 9, 2024 · Need help with Windows 11? Our guide walks you through the steps to get the assistance you need, whether it's technical support or tutorials.

**How to Get Help in Windows 11 [Quick Guide] - geekinter.com**

Jul 18, 2025 · Having trouble with Windows 11? Here are 8 expert-backed methods to troubleshoot and get help—from live support to reset tools and secret shortcuts.

**How to Get Help in Windows 11 & 10 - (12 Proven Methods)**

May 18, 2025 · Use the built-in Get Help app for guided solutions and to contact Microsoft support directly. Run Windows Troubleshooters for automated fixes to common problems like network ...

*How to get Help in Windows 11 [Fast] - MSPoweruser*

Jul 15, 2025 · Whether it's a system error, missing feature, or setup issue, this guide shows you exactly where to find answers, tools, and live support – fast. Follow these steps to solve any ...

*How to Get Help in Windows 11: A Comprehensive Guide to ...*

Mar 18, 2025 · Discover the essential ways to get help in Windows 11, from using the built-in support features to accessing online resources and professional assistance.

Explore the intricacies of cross sectional anatomy lower leg. Understand its structures and functions in detail. Discover how this knowledge enhances your studies!

[Back to Home](#)