# Compact Bone Microscopic Anatomy



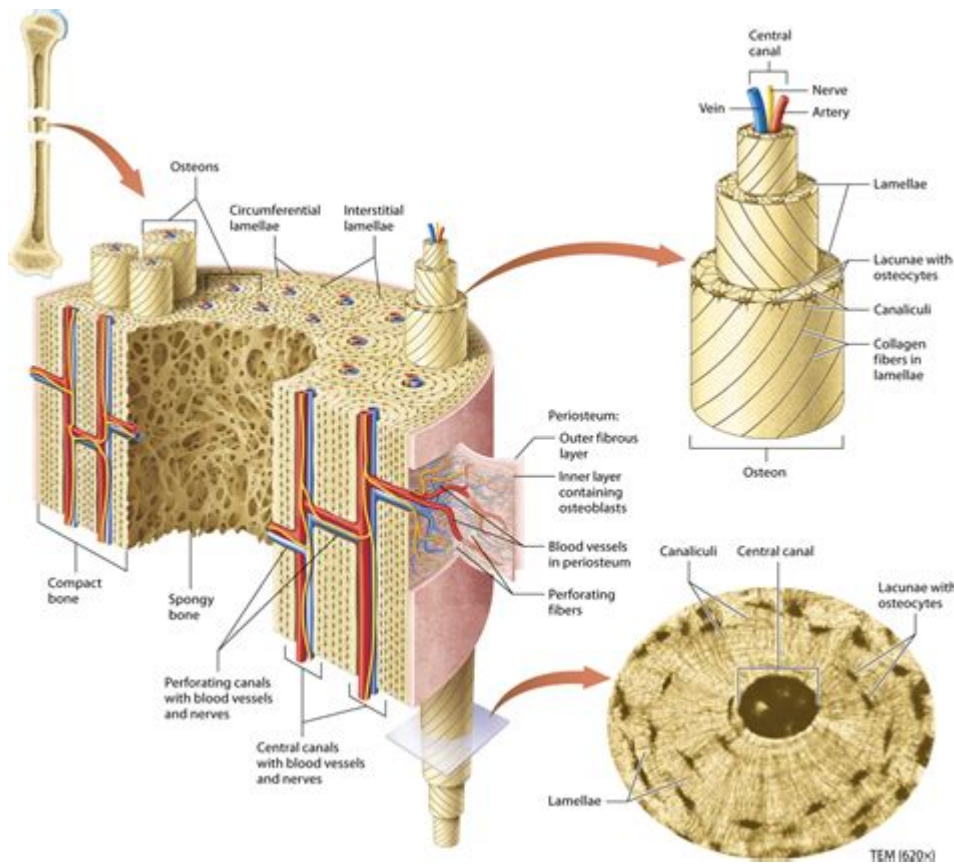

**Compact bone microscopic anatomy** is a fascinating subject that delves into the intricate structure and organization of this essential component of the skeletal system. Understanding the microscopic anatomy of compact bone is crucial for appreciating its role in providing strength, support, and protection to the body. In this article, we will explore the various cellular and structural elements of compact bone, their functions, and how they contribute to overall bone health.

## Overview of Compact Bone

Compact bone, also known as cortical bone, is the dense and solid outer layer of bone tissue. It forms the hard exterior of bones and is primarily found in long bones, such as the femur and humerus. Unlike spongy bone, which is porous and found in the interior of bones, compact bone is tightly packed and provides a sturdy framework for the skeletal system.

## Key Functions of Compact Bone

The primary functions of compact bone include:

1. **Support:** It provides structural support to the body, allowing for the maintenance of posture and the ability to perform physical activities.

2. Protection: Compact bone encases and protects vital organs, such as the brain and heart.
3. Mineral Storage: It serves as a reservoir for essential minerals, particularly calcium and phosphorus, which are crucial for various physiological processes.
4. Base for Muscle Attachment: Muscles attach to compact bone, enabling movement and locomotion.

## Microscopic Structure of Compact Bone

The microscopic structure of compact bone is highly organized, consisting of several key components that work together to provide its strength and functionality.

### Osteons: The Fundamental Units

The basic structural unit of compact bone is the osteon, also known as Haversian system. Each osteon is a cylindrical structure that runs parallel to the long axis of the bone and consists of several components:

- Central Canal (Haversian Canal): This is the innermost part of the osteon, containing blood vessels and nerves that supply the bone tissue.
- Lamellae: Concentric layers of matrix that surround the central canal. Lamellae are composed of collagen fibers and inorganic mineral salts, providing tensile strength and rigidity.
- Lacunae: Small cavities located between the lamellae that house osteocytes, the mature bone cells.
- Canaliculi: Tiny channels that connect lacunae to each other and to the central canal, allowing for communication and nutrient exchange among osteocytes.

### Interstitial and Circumferential Lamellae

In addition to osteons, compact bone contains:

- Interstitial Lamellae: These are remnants of old osteons that have been partially reabsorbed during the bone remodeling process. They help fill the spaces between adjacent osteons.
- Circumferential Lamellae: These are layers of bone matrix that encircle the entire bone, located just beneath the periosteum. They provide additional strength and support.

## Cells of Compact Bone

The microscopic anatomy of compact bone is also characterized by three main types of cells, each with distinct functions:

### Osteoblasts

Osteoblasts are bone-forming cells responsible for synthesizing the bone matrix. They play a crucial

role in the growth and repair of bone tissue. Once osteoblasts become trapped in the matrix they produce, they differentiate into osteocytes.

## **Osteocytes**

Osteocytes are mature bone cells that maintain the bone matrix and monitor its health. They reside in lacunae and extend their long, hair-like processes through canaliculi to communicate with other osteocytes and exchange nutrients. Osteocytes are vital for the maintenance of bone density and structure.

## **Osteoclasts**

Osteoclasts are large, multinucleated cells responsible for bone resorption. They break down bone tissue by secreting enzymes and acids that dissolve the mineralized matrix. This process is essential for remodeling bones and regulating calcium levels in the bloodstream.

## **Bone Remodeling and its Importance**

Bone remodeling is a dynamic process in which old bone tissue is replaced with new bone tissue. This cycle involves the coordinated action of osteoblasts, osteocytes, and osteoclasts. The process can be broken down into several key phases:

1. Activation: Osteoclasts are stimulated to begin bone resorption, often in response to mechanical stress or hormonal signals.
2. Resorption: Osteoclasts break down bone tissue, creating small cavities in the bone matrix.
3. Reversal: After resorption, the process transitions to a reversal phase where the surface prepares for new bone formation.
4. Formation: Osteoblasts fill the cavities with new bone matrix, which eventually mineralizes to form new bone.
5. Quiescence: The bone tissue enters a resting phase until the next remodeling cycle begins.

## **Factors Affecting Compact Bone Health**

Several factors can influence the health and integrity of compact bone:

### **Nutrition**

- Calcium and Vitamin D: Adequate intake of calcium and vitamin D is crucial for maintaining bone density and strength.
- Protein: Sufficient protein intake supports the synthesis of bone matrix components.

## Physical Activity

Regular weight-bearing exercises stimulate bone remodeling and promote the deposition of new bone tissue, enhancing overall bone strength.

## Hormonal Regulation

Hormones such as parathyroid hormone (PTH), calcitonin, and estrogen play significant roles in regulating bone metabolism. Imbalances in these hormones can lead to conditions such as osteoporosis.

## Conclusion

In summary, **compact bone microscopic anatomy** reveals a complex and highly organized structure that is essential for the strength and functionality of the skeletal system. Understanding the intricacies of osteons, various bone cells, and the dynamics of bone remodeling provides valuable insight into how bones maintain their integrity and adapt to changes in the body's demands. By recognizing the importance of nutrition, physical activity, and hormonal balance, individuals can take proactive steps to promote their bone health throughout their lives.

## Frequently Asked Questions

### What are the basic structural units of compact bone?

The basic structural units of compact bone are called osteons or Haversian systems, which consist of concentric lamellae arranged around a central Haversian canal.

### How do osteocytes maintain the health of compact bone?

Osteocytes maintain the health of compact bone by communicating with other bone cells through tiny channels called canaliculi, allowing for nutrient exchange and signaling.

### What role do Haversian canals play in compact bone?

Haversian canals contain blood vessels and nerves, providing essential nutrients and signaling for the maintenance and health of the bone tissue.

### What is the significance of lamellae in compact bone structure?

Lamellae are layers of mineralized matrix in osteons that provide strength and support, arranged in concentric circles around Haversian canals.

## What types of cells are found in compact bone, and what are their functions?

The main types of cells in compact bone are osteoblasts (produce new bone), osteocytes (maintain bone matrix), and osteoclasts (break down bone tissue).

## How does the microscopic structure of compact bone relate to its mechanical properties?

The microscopic structure of compact bone, with tightly packed osteons and aligned collagen fibers, provides high strength and resistance to bending and torsion.

Find other PDF article:

<https://soc.up.edu.ph/18-piece/files?ID=Gaj78-5586&title=dog-training-hand-signals-chart.pdf>

## Compact Bone Microscopic Anatomy

### **COMPACT | English meaning - Cambridge Dictionary**

COMPACT definition: 1. consisting of parts that are positioned together closely or in a tidy way, using very little.... Learn more.

### *COMPACT (詞) 詞典 - Cambridge Dictionary*

COMPACT 詞典, 詞, 詞典, 詞典, 詞, 詞, 詞; 詞; 詞, 詞... 詞... 詞

### *COMPACT in Simplified Chinese - Cambridge Dictionary*

COMPACT translate: 詞, 詞, 詞, 詞, 詞, 詞; 詞; 詞 ...

### **COMPACT (詞) 詞典 - Cambridge Dictionary**

COMPACT 詞典, 詞, 詞典, 詞典, 詞, 詞, 詞; 詞; 詞, 詞... 詞... 詞

### **COMPACT 詞典 - Cambridge Dictionary**

COMPACT 詞典 1. consisting of parts that are positioned together closely or in a tidy way, using very little... 詞

### *COMPACT | English meaning - Cambridge Dictionary*

COMPACT definition: 1. consisting of parts that are positioned together closely or in a tidy way, using very little.... Learn more.

### *COMPACT (詞) 詞典 - Cambridge Dictionary*

COMPACT 詞典, 詞, 詞典, 詞典, 詞, 詞, 詞; 詞; 詞, 詞... 詞... 詞

### **COMPACT in Simplified Chinese - Cambridge Dictionary**

COMPACT translate: 詞, 詞, 詞, 詞, 詞, 詞; 詞; 詞 ...

### **COMPACT (詞) 詞典 - Cambridge Dictionary**

COMPACT 紧凑型, 紧凑, 紧凑型, 紧凑式, 紧凑化, 紧凑化, 紧凑化... 紧凑化... 紧凑化...

COMPACT 紧凑型 - Cambridge Dictionary

COMPACT 紧凑型 1. consisting of parts that are positioned together closely or in a tidy way, using very little... 紧凑型

COMPACT | traducir al español - Cambridge Dictionary

traducir COMPACT: compacto, polvera, compacto/ta [masculine-feminine]. Más información en el diccionario inglés-español.

COMPACT | definition in the Cambridge Learner's Dictionary

COMPACT meaning: 1. small and including many things in a small space 2. to press something together so that it.... Learn more.

compact | translate English to Polish - Cambridge Dictionary

compact translate: niewielki, niewielkich rozmiarów, kompresować, zwarty, puderniczka, porozumienie. Learn more in the Cambridge English-Polish Dictionary.

compact/紧凑型 紧凑型 ...

紧凑型“compact”紧凑型? 紧凑型 (compact) 紧凑型——紧凑型 紧凑型 ...

COMPACT | Cambridge 紧凑型 - Cambridge ...

COMPACT - 紧凑型, COMPACT 紧凑型: 1. small and including many things in a small space 2. smaller than average: Cambridge 紧凑型 - Cambridge Dictionary

Explore the intricate details of compact bone microscopic anatomy. Discover how its structure supports strength and function. Learn more about this essential tissue!

[Back to Home](#)