Bone Anatomy Of Knee



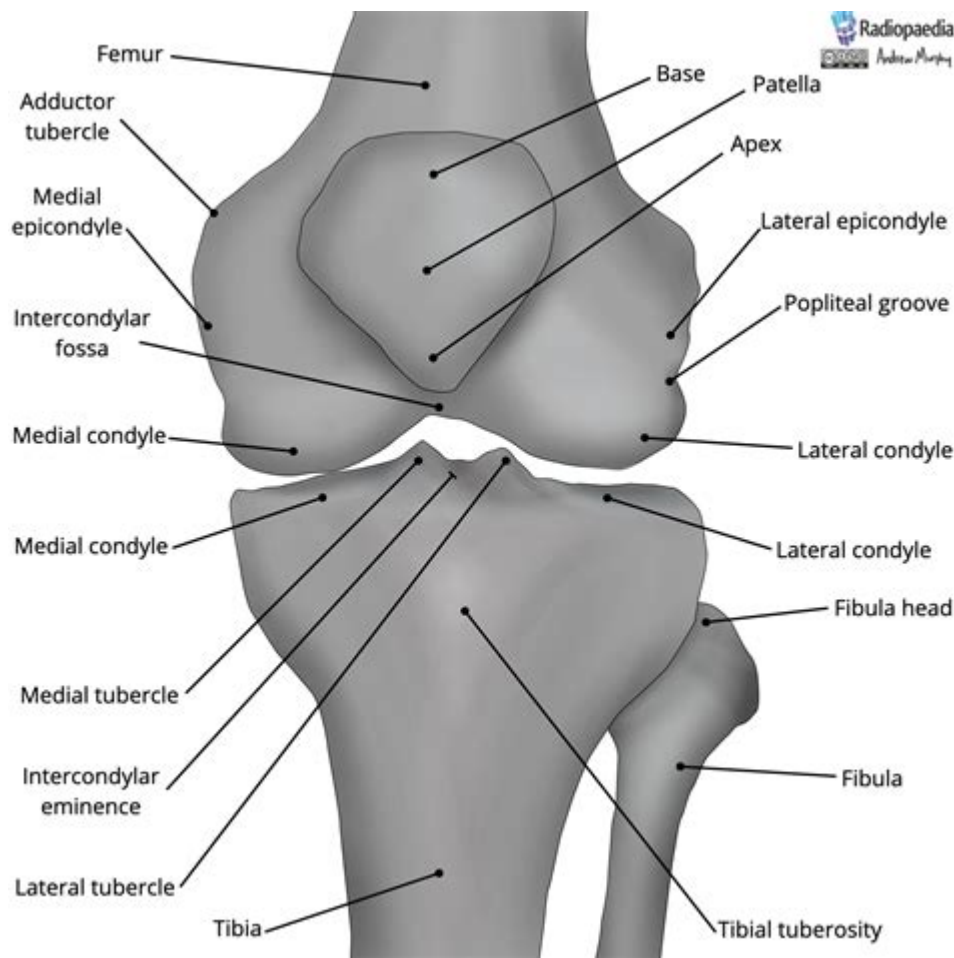

Introduction to the Bone Anatomy of the Knee

The **bone anatomy of the knee** is a complex structure that plays a crucial role in human mobility and stability. The knee joint, one of the largest and most important joints in the body, is essentially a hinge joint that connects the thigh bone to the shin bone. Understanding the anatomy of the knee is vital for both healthcare professionals and individuals interested in sports medicine, orthopedics, and rehabilitation. This article will delve into the various bones that comprise the knee joint, their functions, and their relationships with surrounding structures.

Key Bones of the Knee Joint

The knee joint consists of four primary bones:

- **Femur (Thigh Bone)**

- **Tibia (Shin Bone)**
- **Fibula**
- **Patella (Kneecap)**

Each of these bones plays a specific role in the structure and function of the knee joint.

Femur

The femur is the longest and strongest bone in the human body, extending from the hip to the knee. At the knee joint, the femur has two critical features:

1. **Femoral Condyles:** The distal end of the femur has two rounded surfaces known as the medial and lateral condyles. These condyles articulate with the tibia, allowing for smooth movement during flexion and extension of the knee.
2. **Intercondylar Notch:** Located between the femoral condyles, the intercondylar notch provides space for the cruciate ligaments (anterior and posterior), which are essential for stabilizing the knee joint.

Tibia

The tibia, or shin bone, is the larger of the two bones located in the lower leg. It bears most of the body's weight and is crucial for knee stability. Key features of the tibia include:

1. **Tibial Plateau:** This is the flat surface at the top of the tibia, which contains the medial and lateral condyles that articulate with the femoral condyles. The tibial plateau plays a significant role in weight-bearing.
2. **Tibial Tuberosity:** Located on the anterior aspect of the tibia, this bony prominence serves as the attachment point for the patellar ligament, connecting the patella to the tibia.

Fibula

The fibula is the thinner, smaller bone located alongside the tibia. It does not bear significant weight but serves essential functions:

1. **Stability:** The fibula contributes to the overall stability of the knee joint and the ankle joint.
2. **Muscle Attachment:** Several muscles of the lower leg attach to the fibula, aiding in movement and function.

Patella

The patella, commonly known as the kneecap, is a small, flat, triangular bone located in front of the knee joint. Its primary functions include:

1. Protection: The patella protects the anterior aspect of the knee joint from trauma and injury.
2. Mechanical Advantage: It enhances the leverage of the quadriceps muscle during knee extension, improving the efficiency of movement.

Joint Structure and Functionality

The knee joint is not merely a connection of bones; it is a well-structured complex that includes various components working together to facilitate movement.

Articular Cartilage

Articular cartilage is a smooth, white tissue that covers the ends of the femur and tibia at the joint surfaces. This cartilage provides:

- A low-friction surface for smooth movement.
- Shock absorption during weight-bearing activities.

Menisci

The knee joint contains two menisci—medial and lateral—that serve as shock absorbers and stabilize the joint. They are crescent-shaped fibrocartilaginous structures that provide:

- Increased surface area for load distribution.
- Improved joint stability by deepening the articulation between the femur and tibia.

Ligaments

Several ligaments surround and support the knee joint, providing stability and limiting excessive motion. The key ligaments include:

1. Cruciate Ligaments
 - Anterior Cruciate Ligament (ACL): Prevents forward sliding of the tibia and provides rotational stability.

- Posterior Cruciate Ligament (PCL): Prevents backward sliding of the tibia and stabilizes the knee during flexion.

2. Collateral Ligaments

- Medial Collateral Ligament (MCL): Provides stability against forces that push the knee inward.
- Lateral Collateral Ligament (LCL): Provides stability against forces that push the knee outward.

Vascular and Nerve Supply

Understanding the vascular and nerve supply to the knee joint is essential for comprehending its function and potential injuries.

Vascular Supply

The knee receives its blood supply from several arteries, primarily:

- Popliteal Artery: The major blood vessel that branches into several arteries supplying the knee joint.
- Genicular Arteries: These branches provide a rich blood supply to the knee structures, ensuring adequate nourishment and healing.

Nerve Supply

The knee joint is innervated by branches from the following nerves:

- Femoral Nerve: Supplies the quadriceps muscle and provides sensation to the anterior aspect of the thigh.
- Tibial Nerve: Supplies the posterior compartment of the leg.
- Common Peroneal Nerve: Supplies the lateral compartment of the leg.

Common Injuries and Conditions

Due to its complex structure and weight-bearing functions, the knee is susceptible to various injuries and conditions, including:

- **ACL Tears:** Often caused by sudden stops or changes in direction.
- **Meniscus Tears:** Frequently occur during twisting motions while bearing weight.

- **Patellar Tendonitis:** Also known as “jumper’s knee,” it results from overuse.
- **Osteoarthritis:** Degenerative joint disease that affects cartilage and can lead to pain and stiffness.

Conclusion

The **bone anatomy of the knee** is intricate and essential for overall mobility and stability. Understanding the various components, including the femur, tibia, fibula, and patella, as well as the surrounding ligaments, cartilage, and vascular and nerve supplies, is crucial for diagnosing and treating knee-related injuries and conditions. By appreciating this complex anatomy, individuals can better understand the importance of maintaining knee health and the implications of injuries that may occur.

Frequently Asked Questions

What are the main bones that make up the knee joint?

The main bones that make up the knee joint are the femur (thigh bone), tibia (shin bone), and patella (kneecap).

What is the role of the patella in the knee anatomy?

The patella protects the knee joint and improves the leverage of the quadriceps muscle, enhancing the efficiency of knee extension.

How does the structure of the femur contribute to knee stability?

The femur has a rounded distal end that articulates with the tibia, allowing for smooth movement while providing stability due to its large surface area and the surrounding ligaments.

What is the significance of the menisci in knee anatomy?

The menisci are C-shaped cartilaginous structures that cushion the knee joint, distribute weight, and enhance stability by improving the fit between the femur and tibia.

What are the common injuries associated with the knee bones?

Common injuries include fractures of the femur or tibia, dislocation of the patella, and damage to the menisci due to sports or trauma.

How do ligaments interact with the bones of the knee?

Ligaments connect bones to other bones, providing stability to the knee joint, with key ligaments including the anterior cruciate ligament (ACL) and posterior cruciate ligament (PCL).

What is the function of the tibia in the knee joint?

The tibia serves as the primary weight-bearing bone of the lower leg and forms the main connection with the femur at the knee joint.

What is osteoarthritis, and how does it affect knee bone anatomy?

Osteoarthritis is a degenerative joint disease that can lead to the deterioration of cartilage, changes in bone structure, and the formation of bone spurs in the knee joint.

What imaging techniques are used to assess knee bone anatomy?

Common imaging techniques include X-rays, MRI, and CT scans, which provide detailed images of the knee bones and surrounding structures.

Find other PDF article:

<https://soc.up.edu.ph/19-theme/Book?trackid=KEb45-0257&title=easy-moist-chocolate-cake-recipe.pdf>

[Bone Anatomy Of Knee](#)

[Bone - Wikipedia](#)

Bone is actively constructed and remodeled throughout life by specialized bone cells known as osteoblasts and osteoclasts. Within any single bone, the tissue is woven into two main ...

Bone | Definition, Anatomy, & Composition | Britannica

Jul 11, 2025 · Bone, rigid body tissue consisting of cells embedded in an abundant hard intercellular material. Bone tissue makes up the individual bones of the skeletons of ...

Bones: Types, structure, and function - Medical News Today

Jan 26, 2024 · Bones form the scaffolding that hold the body together and allow it to move. They also help protect vital organs, store minerals, and provide an environment for creating bone ...

Anatomy of the Bone - Johns Hopkins Medicine

Bones are classified by their shape. They may be long (like the femur and forearm), short (like the wrist and ankle), flat (like the skull), or irregular (like the spine). Primarily, they are referred to ...

Bones: Anatomy, function, types and clinical aspects | Kenhub

Oct 30, 2023 · Bone is a living, rigid tissue of the human body that makes up the body's skeletal system. What is a bone? A bone is a somatic structure that is composed of calcified ...

What Are Bones? - Cleveland Clinic

Following a diet and exercise plan that's healthy for you will help you maintain your bone (and overall) health. Seeing a healthcare provider for regular checkups can also help catch any ...

Bone Anatomy | Ask A Biologist

Feb 4, 2011 · About 80% of the bone in your body is compact. It makes up the outer layer of the bone and also helps protect the more fragile layers inside. If you were to look at a piece of ...

Physiology, Bone - StatPearls - NCBI Bookshelf

Sep 10, 2024 · Bone is a metabolically active connective tissue that provides structural support, facilitates movement, and protects vital organs; this tissue plays an important role in regulating ...

6.3 Bone Structure - Anatomy & Physiology

Bone tissue (osseous tissue) differs greatly from other tissues in the body. Bone is hard and many of its functions depend on that characteristic hardness. Later discussions in this chapter will ...

Bone - Physiopedia

Bone is a specialised connective tissue that forms most of the skeleton, providing the structural foundation for the human body. Bone is a metabolically active connective tissue that ...

Bone - Wikipedia

Bone is actively constructed and remodeled throughout life by specialized bone cells known as osteoblasts and osteoclasts. Within any single bone, the tissue is woven into two main patterns: cortical and cancellous bone, each with a distinct appearance and characteristics.

Bone | Definition, Anatomy, & Composition | Britannica

Jul 11, 2025 · Bone, rigid body tissue consisting of cells embedded in an abundant hard intercellular material. Bone tissue makes up the individual bones of the skeletons of vertebrates. Its two principle components are collagen and calcium phosphate. Learn more about the composition and function of bone.

Bones: Types, structure, and function - Medical News Today

Jan 26, 2024 · Bones form the scaffolding that hold the body together and allow it to move. They also help protect vital organs, store minerals, and provide an environment for creating bone ...

Anatomy of the Bone - Johns Hopkins Medicine

Bones are classified by their shape. They may be long (like the femur and forearm), short (like the wrist and ankle), flat (like the skull), or irregular (like the spine). Primarily, they are referred to ...

[Bones: Anatomy, function, types and clinical aspects | Kenhub](#)

Oct 30, 2023 · Bone is a living, rigid tissue of the human body that makes up the body's skeletal system. What is a bone? A bone is a somatic structure that is composed of calcified ...

What Are Bones? - Cleveland Clinic

Following a diet and exercise plan that's healthy for you will help you maintain your bone (and overall) health. Seeing a healthcare provider for regular checkups can also help catch any issues or symptoms that affect your bones as soon as possible.

[Bone Anatomy | Ask A Biologist](#)

Feb 4, 2011 · About 80% of the bone in your body is compact. It makes up the outer layer of the bone and also helps protect the more fragile layers inside. If you were to look at a piece of compact bone without the help of a microscope, it would seem to ...

Physiology, Bone - StatPearls - NCBI Bookshelf

Sep 10, 2024 · Bone is a metabolically active connective tissue that provides structural support, facilitates movement, and protects vital organs; this tissue plays an important role in regulating mineral and acid-base balance homeostasis and also provides the environment for hematopoiesis (blood cell production) within the bone marrow.

6.3 Bone Structure - Anatomy & Physiology

Bone tissue (osseous tissue) differs greatly from other tissues in the body. Bone is hard and many of its functions depend on that characteristic hardness. Later discussions in this chapter will show that bone is also dynamic in that its shape adjusts to accommodate stresses.

Bone - Physiopedia

Bone is a specialised connective tissue that forms most of the skeleton, providing the structural foundation for the human body. Bone is a metabolically active connective tissue that constantly remodels and repairs. It is capable of restoring itself to full function after injury.

Explore the intricate bone anatomy of the knee

[Back to Home](#)