Brain Anatomy Axial Mri



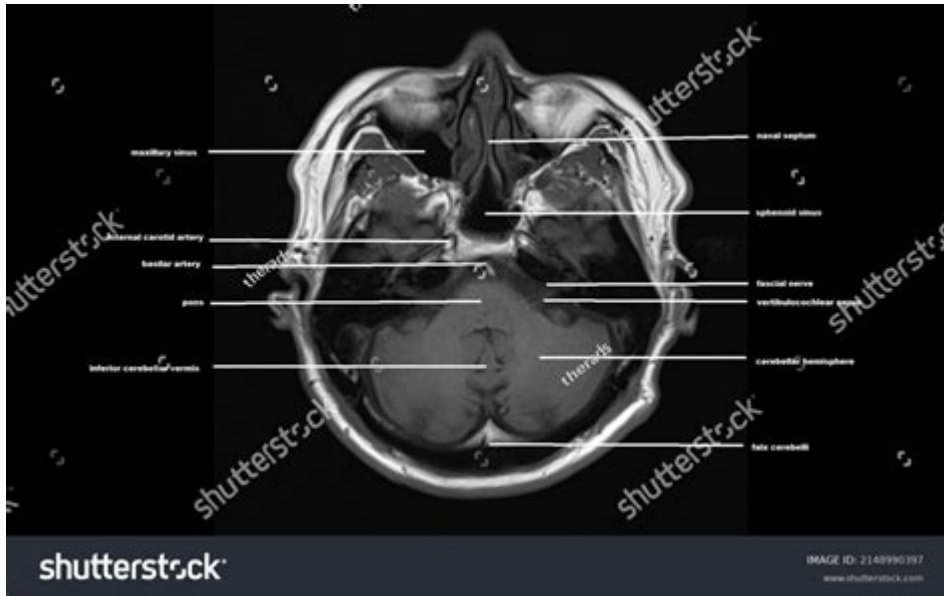

Brain anatomy axial MRI is a crucial aspect of neuroimaging that allows clinicians and researchers to visualize the intricate structures of the brain. Understanding brain anatomy through axial MRI can provide vital insights into various neurological conditions, aiding in diagnosis and treatment planning. This article will delve into the fundamentals of axial MRI, the anatomy of the brain as visualized through this imaging technique, and its clinical applications.

Understanding Axial MRI

What is MRI?

Magnetic Resonance Imaging (MRI) is a non-invasive imaging technology that produces detailed images of organs and tissues inside the body. Unlike X-rays or CT scans, MRI uses powerful magnets and radio waves to create images, making it an excellent tool for visualizing soft tissues, including the brain.

Axial MRI Explained

Axial MRI refers to a specific orientation of MRI imaging. The term "axial" indicates that the images are taken in horizontal slices of the body, allowing for a cross-sectional view of the brain. Axial images are crucial for identifying lesions, tumors, or other abnormalities within the brain's structure.

Advantages of Axial MRI

- High Resolution: MRI provides high-resolution images that can reveal small structural changes.
- No Ionizing Radiation: Unlike CT scans, MRI does not expose patients to ionizing radiation, making it safer for repeated use.
- Tissue Differentiation: MRI excels in differentiating between different types of brain tissues, such as gray matter, white matter, and cerebrospinal fluid (CSF).
- Functional Imaging: Advanced MRI techniques, such as fMRI, can assess brain activity by measuring changes in blood flow.

Brain Anatomy in Axial MRI

Understanding brain anatomy through axial MRI requires familiarity with the brain's complex structures. The brain can be divided into several key regions, each with distinct functional and anatomical characteristics.

Major Brain Regions

1. Cerebrum: The largest part of the brain, responsible for higher cognitive functions, sensory perception, and motor control.
2. Cerebellum: Located at the back of the brain, it coordinates voluntary movements and maintains posture and balance.
3. Brainstem: Connecting the brain to the spinal cord, it regulates vital functions such as heart rate, breathing, and sleeping.
4. Limbic System: Plays a crucial role in emotions and memory; includes structures such as the hippocampus and amygdala.

Cerebral Cortex and Lobes

The cerebral cortex is the outer layer of the cerebrum and is divided into four main lobes:

- Frontal Lobe: Involved in reasoning, planning, problem-solving, and emotional regulation. It encompasses the prefrontal cortex, which is crucial for executive functions.
- Parietal Lobe: Processes sensory information such as touch, temperature, and pain. It plays a role in spatial awareness and navigation.
- Temporal Lobe: Associated with auditory processing and memory. The hippocampus, vital for forming new memories, is located here.
- Occipital Lobe: Primarily responsible for visual processing. The visual cortex interprets signals from the eyes.

Subcortical Structures

In addition to the cerebral cortex, axial MRI can visualize several important subcortical structures:

- Thalamus: Acts as a relay station for sensory information, transmitting signals to the appropriate areas of the cortex.
- Hypothalamus: Regulates autonomic functions, including temperature, hunger, and thirst, and maintains homeostasis.
- Basal Ganglia: Involved in movement regulation and procedural learning. Disorders in this area are linked to conditions such as Parkinson's disease.
- Amygdala: Key in processing emotions, particularly fear and pleasure.

Clinical Applications of Axial MRI

Axial MRI is widely used in clinical practice to diagnose and monitor various neurological disorders. Here are some primary applications:

1. Tumor Detection and Characterization

Axial MRI is instrumental in identifying brain tumors. The contrast-enhanced MRI can help distinguish between benign and malignant tumors based on their characteristics, such as enhancement patterns and edema (swelling due to fluid accumulation).

2. Stroke Diagnosis

In cases of acute stroke, axial MRI can quickly reveal areas of ischemia (reduced blood flow) or hemorrhage (bleeding). This rapid assessment is vital for determining appropriate treatment, such as thrombolysis for ischemic strokes.

3. Neurodegenerative Diseases

Conditions like Alzheimer's disease, multiple sclerosis, and Parkinson's disease can be evaluated using axial MRI. The imaging can help track disease progression, assess brain atrophy, and identify pathologies such as plaques or lesions.

4. Traumatic Brain Injury (TBI)

Axial MRI is critical in assessing patients with TBI. It can identify contusions, hemorrhages, and other structural damage that may not be visible on CT scans.

5. Epilepsy Evaluation

Patients with epilepsy often undergo axial MRI to identify structural abnormalities that may contribute to seizure activity, such as cortical dysplasia or hippocampal sclerosis.

Techniques and Protocols in Axial MRI

To obtain optimal images, specific MRI techniques and protocols are employed:

1. T1 and T2 Weighted Imaging

- T1-weighted images provide excellent anatomical detail, making them useful for visualizing the structure of brain tissues.
- T2-weighted images are more sensitive to edema and lesions, making them critical for identifying abnormalities in brain tissue.

2. Contrast-Enhanced MRI

The use of gadolinium-based contrast agents enhances the visibility of certain brain structures and abnormalities, particularly in tumor imaging and vascular assessments.

3. Diffusion Weighted Imaging (DWI)

DWI is a specialized MRI technique that assesses the movement of water molecules in brain tissues. It is particularly useful in early stroke diagnosis, as it can detect changes within minutes of ischemic events.

4. Advanced Techniques

Emerging techniques such as functional MRI (fMRI) and diffusion tensor imaging (DTI) allow for the exploration of brain function and white matter pathways, respectively.

Conclusion

Brain anatomy axial MRI is an invaluable tool in modern medicine, providing insights into the complex architecture of the brain. By utilizing various MRI techniques, healthcare professionals can diagnose, monitor, and treat a wide range of neurological conditions effectively. The continued advancement of MRI technology promises to enhance our understanding of brain function and pathology, paving the way for improved patient outcomes. As research

progresses, axial MRI will remain at the forefront of neuroimaging, contributing significantly to the field of neuroscience and clinical practice.

Frequently Asked Questions

What is axial MRI in the context of brain anatomy?

Axial MRI refers to a specific imaging technique that captures cross-sectional images of the brain in a horizontal plane. This allows for detailed visualization of brain structures and identification of any abnormalities.

How does axial MRI differ from other MRI orientations?

Axial MRI slices the brain horizontally, providing a view from the top down. This contrasts with sagittal MRI, which slices vertically from side to side, and coronal MRI, which slices from front to back.

What are the advantages of using axial MRI for brain imaging?

Axial MRI offers clear images of brain structures, making it easier to detect tumors, lesions, and other anomalies. It also helps in assessing conditions such as stroke and multiple sclerosis by providing comprehensive views of the brain.

What key structures can be evaluated using axial MRI of the brain?

Axial MRI allows for the evaluation of critical brain structures such as the cerebral cortex, thalamus, basal ganglia, ventricles, and cerebellum, aiding in diagnosing various neurological conditions.

Are there any limitations to axial MRI in brain anatomy studies?

While axial MRI is highly effective, limitations include potential artifacts from patient movement and difficulty in visualizing certain structures in isolation due to overlapping images. Additionally, it may not provide the best view for all types of brain abnormalities.

Find other PDF article:

<https://soc.up.edu.ph/49-flash/Book?dataid=kBK51-5125&title=python-in-easy-steps-mike-mcgrath.pdf>

Brain Anatomy Axial Mri

La Iglesia de Jesucristo de los Santos de los Últimos Días

Sitio web oficial de La Iglesia de Jesucristo de los Santos de los Últimos Días en México. Encuentra mensajes sobre Jesucristo que elevarán tu espíritu y conoce las noticias de la Iglesia en México.

Homepage - The Church of Jesus Christ of Latter-day Saints

Discover a service-oriented, globally-connected Christian church that is led by a prophet of God and seeks to follow Jesus Christ and His restored gospel.

Los Últimos Días - Iglesia de Cristo de La Vista

El tiempo de preparación previo a la venida de Jesús en la carne para presentarnos sus grandes riquezas y bendiciones espirituales, armándonos en la batalla contra el pecado y la condenación, duró aproximadamente 4,000 años. Los "últimos días" en los que entramos desde su venida en la carne han durado casi 2,000 años. Estos "últimos días" involucrarían... edades por venir ...

LDS Last Days

A collection of quotes from prominent leaders of The Church of Jesus Christ of Latter-day Saints concerning the last days, as well as predictions from ancient and modern scripture.

The Last Days - La Vista Church of Christ

3 days ago · by Ron Boatwright The apostle Peter says in Acts 2:16-17, "But this is what was spoken by the prophet Joel: ' And it shall come to pass in the last days, says God, That I will pour out ...

The Last Days - Cartersville church of Christ

Aug 10, 2024 · When some read the title of this article, they may have a misunderstanding. It is quite possible that many will think that I am referring to the immediate days prior to the Lord's return. However, that is not completely accurate. On different occasions, the Bible has references to the "last days", and we should diligently study so that we can understand what is meant. ...

La Iglesia de Jesucristo de los Santos de los Últimos Días

Para los Santos de los Últimos Días, un templo es diferente a otros edificios de la Iglesia. El templo es un lugar donde los Santos de los Últimos Días reciben instrucción especial en cuanto a Dios y Jesucristo. En el templo, los miembros hacen convenios (o promesas) eternos con Dios. Estos incluyen las promesas de guardar los mandamientos, vivir el Evangelio de Jesucristo, ...

Last Days, Latter Days - The Church of Jesus Christ of Latter-day ...

Last Days, Latter DaysSee also Second Coming of Jesus Christ; Signs of the Times The time in which we now live. The days (or dispensation of time) just before the Second Coming of the Lord. I tell you what shall befall you in the last days, Gen. 49:1. The Redeemer shall stand at the latter day upon the earth, Job 19:25. In the last days, the Lord's house shall be established, Isa. 2:2. ...

Gospel Library Online - Church of Jesus Christ

Find, study, apply, and share Church teachings from the full digital Gospel Library. Discover gospel principles and explore teachings to enrich your life and the lives of those you love.

Last Days - The Church of Jesus Christ of Latter-day Saints

Last DaysSee also Abomination of Desolation; Day of the Lord; Jesus Christ, Second Coming; Millennium, Preparing a People for; Restoration of the Gospel; World, End of tell you that which

shall befall you in the last days, Gen. 49:1. even in the latter days, if thou turn to the Lord, Deut. 4:30. he shall stand at the latter day upon the earth, Job 19:25. in the last days, that the ...

Mapa Interativo Distrital - Portal Institucional

Mar 8, 2023 · Desenvolvido pela CIMAC, com o apoio e participação dos municípios do distrito de Évora, o Portal caminhos de Évora é um serviço webgis que oferece informação territorial ...

Évora - Mapa - Distrito de Évora, Portugal

Descubra locais selecionados pelo seu caráter único e encanto duradouro. Évora é uma cidade de Portugal, capital do Distrito de Évora. Évora merece uma visita apaixonada e oferece ...

caminhosdeévora | o distrito em mapas

Estes pontos indicam locais de interesse levantados em todo o Distrito de Évora, divididos por categorias. Pode ver os Pontos de Interesse que lhe interessa, e pode também pesquisá-los e ...

Mapas Evora, Portugal - Municipios e Distâncias

Mapas e planos de Evora, Portugal, com informação de ruas e distâncias de rotas, estradas, mapas satelitales e lugares para viajar a Evora.

Distrito de Évora - Wikipédia, a enciclopédia livre

O distrito de Évora é um distrito português, localizado no sudeste do país. Limita a norte com o distrito de Portalegre, a leste com a Espanha, a sul com o distrito de Beja, a oeste com o ...

Mapa de Évora detalhado - a rua, a área eo mapa de satélite de ...

Ver mapa da cidade de Évora detalhado ruas, estradas e direcções mapa, bem como mapa de satélite.

Mapa do Distrito de Evora Portugal

Mapa do distrito de Evora mostra todas as cidades, capital e linhas de fronteira etc.

Município de Évora: Mapas Interativo Distrital de Évora - Geoportais

Pode CLICAR AQUI para apoiar este projeto com um donativo. Obrigado!

Mapa del distrito de Évora | Gifex

El distrito de Évora se encuentra en el Alentejo, en el sur de Portugal. La capital del distrito es la ciudad de Évora.

Mapa MICHELIN Pianagrande - ViaMichelin

O mapa MICHELIN Pianagrande: mapa da cidade, mapa de estradas e mapa turístico Pianagrande, com os hotéis, as atracções turísticas e os restaurantes MICHELIN Pianagrande

Explore the intricate details of brain anatomy through axial MRI. Discover how this imaging technique enhances our understanding of the brain. Learn more!

[Back to Home](#)