Buccal Fat Pad Anatomy



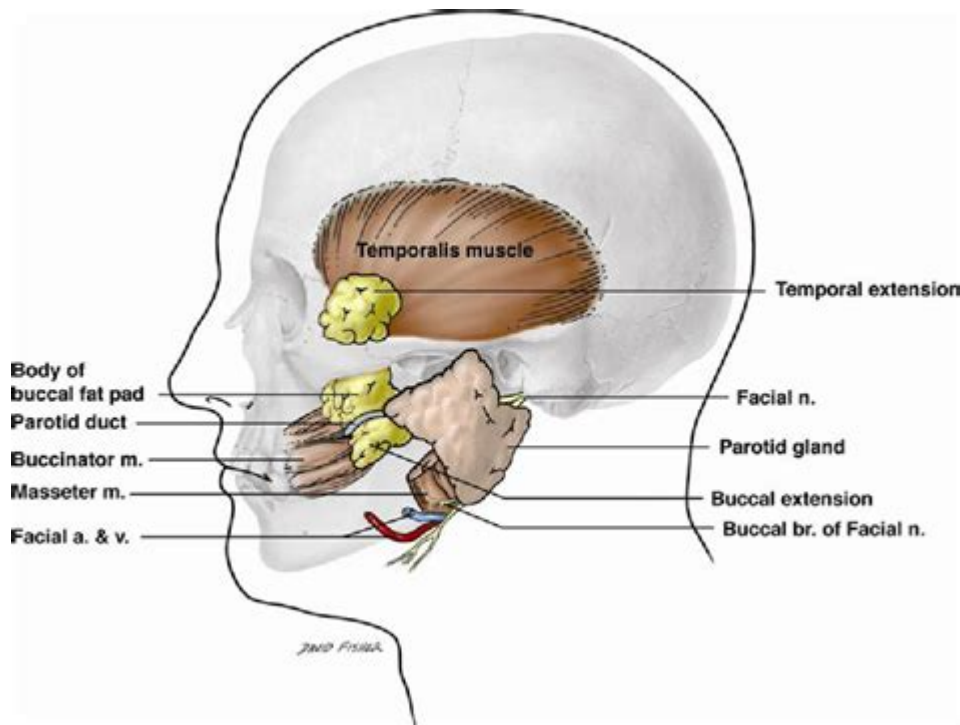

Buccal fat pad anatomy is a crucial aspect of facial structure that plays a significant role in the overall aesthetics and functionality of the human face. This specialized adipose tissue is located in the cheek region and contributes to the contour and fullness of the cheeks. The buccal fat pad is not only important for cosmetic reasons but also plays a role in mastication, providing cushioning during chewing and movement of the jaw. Understanding the anatomy of the buccal fat pad is essential for various medical and dental practices, particularly in cosmetic surgery, maxillofacial surgery, and orthodontics.

Overview of Buccal Fat Pad

The buccal fat pad is a distinct anatomical structure that is primarily composed of adipose tissue. It is situated in the posterior part of the cheek, between the masseter muscle and the buccinator muscle. This unique location makes it an important player in facial aesthetics and functionality.

Location and Structure

- **Anatomical Position:** The buccal fat pad is located deep within the cheek, extending from the zygomatic arch (cheekbone) to the mandible. It is encased within a fascial envelope known as the buccal fascia, which provides support and defines its boundaries.

- **Compartments:** The buccal fat pad can be divided into different compartments:
 1. **Superficial compartment:** This lies beneath the skin and is more anteriorly positioned.
 2. **Deep compartment:** This extends posteriorly and is located above the buccinator muscle.
- **Size and Shape:** The size of the buccal fat pad can vary significantly among individuals, influenced by factors such as age, genetics, and body fat percentage. It generally becomes less prominent with aging, contributing to the appearance of sagging skin and a more gaunt facial appearance.

Composition and Function

- **Adipose Tissue:** The buccal fat pad is primarily made up of adipocytes (fat cells) and is richly vascularized. The blood supply is mainly from branches of the maxillary artery.
- **Functions:**
 - **Cushioning:** Provides cushioning for the facial structures during masticatory movements.
 - **Facial Contour:** Contributes to the fullness and contour of the cheeks, influencing facial aesthetics.
 - **Facilitation of Movement:** Allows for the movement of the jaw without damaging underlying structures, such as muscles and bones.

Clinical Relevance

The buccal fat pad has significant clinical implications in several fields, including dentistry, otolaryngology, and cosmetic surgery.

Cosmetic Surgery

- **Buccal Fat Pad Removal:** One of the most common cosmetic procedures involving the buccal fat pad is buccal lipectomy, which involves the surgical removal of this fat pad to create a more sculpted facial appearance. This procedure is often sought after by individuals desiring a more chiseled jawline or reduced cheek fullness.
- **Considerations:** Surgeons must take care to avoid damaging surrounding structures, such as the facial nerve and salivary glands, during this procedure.

Maxillofacial Surgery and Dentistry

- **Impact on Orthodontics:** The buccal fat pad can influence the positioning of teeth and the overall development of the dental arch. Its presence can affect orthodontic treatment planning, as excessive fat in this region may lead to changes in the positioning of the maxilla and mandible.
- **Recovery from Surgery:** In maxillofacial surgeries, such as those performed for trauma or tumor removal, the buccal fat pad may be repositioned to aid in healing and to restore facial aesthetics.

Buccal Fat Pad in Aging

As individuals age, the buccal fat pad undergoes changes that can significantly affect facial appearance:

- **Volume Loss:** There is a natural reduction in the volume of buccal fat with age, leading to a more sunken appearance of the cheeks.
- **Skin Elasticity:** Decreased skin elasticity and loss of subcutaneous fat can exacerbate the aging appearance, leading to sagging and wrinkles.
- **Restorative Options:** Various restorative treatments, such as fillers or fat grafting, may be employed to restore volume to the cheeks and improve overall facial aesthetics.

Imaging Techniques

Understanding the anatomy of the buccal fat pad is enhanced through various imaging techniques that allow for visualization of this structure. These include:

Ultrasound

- **Use:** Ultrasound imaging can help visualize the buccal fat pad's size and position, particularly during pre-surgical evaluations and postoperative assessments.
- **Benefits:** This non-invasive technique provides real-time imaging without the need for ionizing radiation.

CT and MRI Scans

- Computed Tomography (CT): CT scans provide detailed cross-sectional images of the facial structures, allowing for comprehensive assessments of the buccal fat pad and surrounding tissues.
- Magnetic Resonance Imaging (MRI): MRI is particularly useful for soft tissue evaluation and can give insight into the composition of the buccal fat pad and its relationship with adjacent structures.

Conclusion

The buccal fat pad anatomy plays a vital role in the overall aesthetics and functionality of the face. Its unique positioning and composition contribute to both the contour of the cheeks and the mechanics of mastication. Understanding this anatomical structure is crucial for various medical and cosmetic practices, particularly in surgery and orthodontics. As the body ages, changes in the buccal fat pad can lead to noticeable shifts in facial appearance, making it an important consideration in cosmetic and restorative procedures. Imaging techniques such as ultrasound, CT, and MRI provide valuable insights into the buccal fat pad, aiding in both diagnosis and treatment planning. As research continues to evolve, further insights into the buccal fat pad may enhance our understanding of facial aesthetics and function.

Frequently Asked Questions

What is the buccal fat pad and where is it located?

The buccal fat pad is a rounded mass of fat located in the cheek area, specifically between the buccinator muscle and the facial muscles. It plays a crucial role in facial contour and aesthetics.

What are the functions of the buccal fat pad?

The buccal fat pad serves several functions, including providing cushioning for the facial structures, aiding in the movement of the cheeks during chewing and speaking, and contributing to the overall shape and contour of the face.

How does the buccal fat pad change with age?

With age, the buccal fat pad can undergo changes such as volume loss and displacement, which may lead to a more hollowed appearance in the cheeks and contribute to the aging face.

What are the implications of buccal fat pad removal in cosmetic surgery?

Buccal fat pad removal, often performed in cosmetic surgery for facial contouring, can enhance cheekbone prominence and create a more sculpted look. However, it may also lead to complications such as asymmetry or an overly gaunt appearance if not done carefully.

What imaging techniques are commonly used to study the buccal fat pad?

Common imaging techniques for studying the buccal fat pad include magnetic resonance imaging (MRI) and computed tomography (CT) scans, which provide detailed views of the fat pad's size, shape, and relationship with surrounding structures.

Are there any medical conditions associated with the buccal fat pad?

Yes, conditions such as buccal fat pad hypertrophy can occur, leading to an abnormally enlarged buccal fat pad, which may require surgical intervention for aesthetic or functional reasons.

Find other PDF article:

<https://soc.up.edu.ph/51-grid/pdf?docid=UBt83-8140&title=rocky-mountain-rancher-silhouette-special-edition-no-951.pdf>

Buccal Fat Pad Anatomy

BUCCAL Definition & Meaning - Merriam-Webster

The meaning of BUCCAL is of, relating to, near, involving, or supplying a cheek. How to use buccal in a sentence.

BUCCAL | English meaning - Cambridge Dictionary

BUCCAL definition: 1. relating to the inside of the mouth, especially the cheek 2. relating to the inside of the.... Learn more.

Buccal | definition of buccal by Medical dictionary

buccal relating to the mouth cavity. For example, buccal epithelium lines the inside of the cheeks.

buccal, n. & adj. meanings, etymology and more | Oxford English ...

buccal, n. & adj. meanings, etymology, pronunciation and more in the Oxford English Dictionary

buccal - Wiktionary, the free dictionary

Jun 18, 2025 · buccal (feminine buccale, masculine plural buccaux, feminine plural buccales) buccal

(of, relating to, or lying in the mouth)

BUCCAL definition and meaning | Collins English Dictionary

2 meanings: 1. of or relating to the cheek 2. of or relating to the mouth; oral.... Click for more definitions.

Buccal - Definition, Meaning & Synonyms | Vocabulary.com

of or relating to or toward the cheek adjective oriented toward the inside of the cheek “the buccal aspect of the gum” synonyms: oral of or involving the mouth or mouth region or the surface on ...

BUCCAL Definition & Meaning | Dictionary.com

Buccal is a technical anatomical term used in the context of medicine. When it means located in the mouth, buccal is synonymous with oral, which is a much more common term.

About Sublingual and Buccal Medication Administration - Healthline

Jun 7, 2017 · Taking a medication buccally involves placing it between your gums and cheek. With both, the drug absorbs into your blood. Sublingual and buccal medication administration are two different ways...

What does buccal mean? - Definitions.net

buccal adjective Administered in the mouth, not by swallowing but by absorption through the skin of the cheek; often by placing between the top gum and the inside of the lip.

BUCCAL Definition & Meaning - Merriam-Webster

The meaning of BUCCAL is of, relating to, near, involving, or supplying a cheek. How to use buccal in a sentence.

BUCCAL | English meaning - Cambridge Dictionary

BUCCAL definition: 1. relating to the inside of the mouth, especially the cheek 2. relating to the inside of the.... Learn more.

Buccal | definition of buccal by Medical dictionary

buccal relating to the mouth cavity. For example, buccal epithelium lines the inside of the cheeks.

buccal, n. & adj. meanings, etymology and more | Oxford English ...

buccal, n. & adj. meanings, etymology, pronunciation and more in the Oxford English Dictionary

buccal - Wiktionary, the free dictionary

Jun 18, 2025 · buccal (feminine buccale, masculine plural buccaux, feminine plural buccales) buccal (of, relating to, or lying in the mouth)

BUCCAL definition and meaning | Collins English Dictionary

2 meanings: 1. of or relating to the cheek 2. of or relating to the mouth; oral.... Click for more definitions.

Buccal - Definition, Meaning & Synonyms | Vocabulary.com

of or relating to or toward the cheek adjective oriented toward the inside of the cheek “the buccal aspect of the gum” synonyms: oral of or involving the mouth or mouth region or the surface on ...

BUCCAL Definition & Meaning | Dictionary.com

Buccal is a technical anatomical term used in the context of medicine. When it means located in the

mouth, buccal is synonymous with oral, which is a much more common term.

About Sublingual and Buccal Medication Administration - Healthline

Jun 7, 2017 · Taking a medication buccally involves placing it between your gums and cheek. With both, the drug absorbs into your blood. Sublingual and buccal medication administration ...

What does buccal mean? - Definitions.net

buccal adjective Administered in the mouth, not by swallowing but by absorption through the skin of the cheek; often by placing between the top gum and the inside of the lip.

Explore the intricate buccal fat pad anatomy and its role in facial aesthetics. Discover how this unique structure impacts your appearance. Learn more!

[Back to Home](#)