Base Of Skull Ct Anatomy



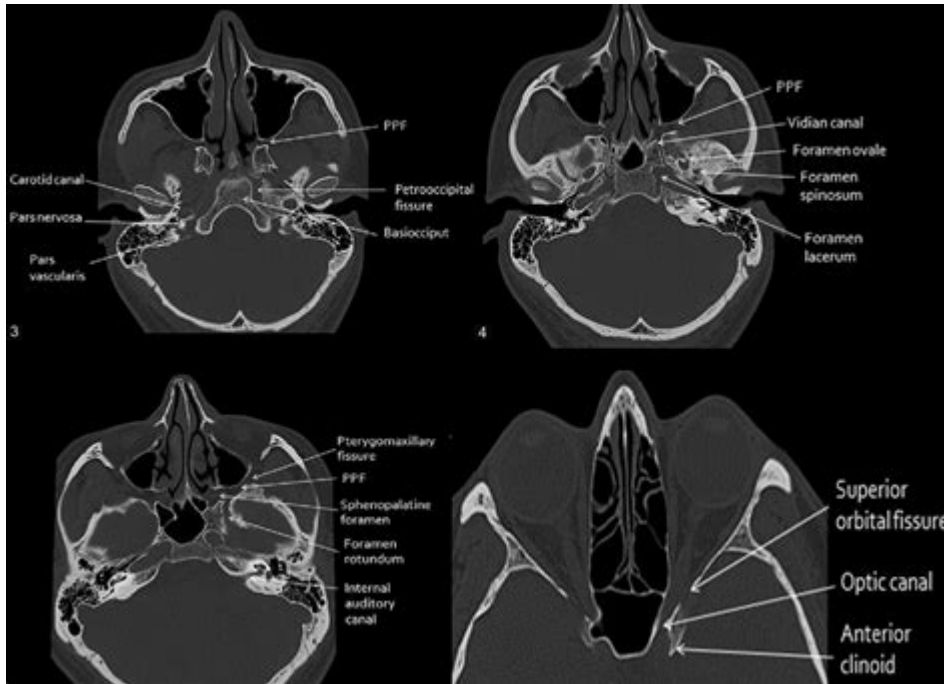

Base of skull CT anatomy is a crucial topic in radiology and anatomy, particularly for clinicians and radiologists dealing with head trauma, tumors, and various neurological conditions. The base of the skull, also known as the cranial base, forms the floor of the cranial cavity and provides structural support for the brain while serving as an important passageway for several critical neurovascular structures. Understanding the complex anatomy of this region is essential for accurate diagnosis and treatment planning. This article will delve into the base of skull CT anatomy, discussing its key components, relevant imaging techniques, and clinical implications.

Understanding the Base of Skull Anatomy

The base of the skull is composed of several bones that contribute to its overall structure and function. These bones include parts of the frontal, temporal, sphenoid, occipital, and ethmoid bones. The base of the skull can be divided into three main regions: the anterior cranial fossa, the middle cranial fossa, and the posterior cranial fossa.

1. Anterior Cranial Fossa

The anterior cranial fossa is the front portion of the base of the skull. It is shallow and is primarily formed by the frontal bone, the ethmoid bone, and the lesser wings of the sphenoid bone.

- **Frontal Bone:** This bone forms the forehead and the upper part of the eye sockets. In CT imaging, the frontal bone is easily identifiable and provides essential landmarks for orientation.
- **Ethmoid Bone:** Located between the nasal cavity and the orbits, the ethmoid bone contains the cribriform plate, which is perforated for the passage of olfactory nerves.

- Lesser Wings of the Sphenoid Bone: These wings are positioned laterally and form part of the anterior cranial fossa, providing a passage for the optic nerves.

The anterior cranial fossa houses important structures such as the frontal lobes of the brain and the olfactory bulbs. Pathologies like meningiomas or fractures in this region can be assessed using CT scans.

2. Middle Cranial Fossa

The middle cranial fossa is deeper than the anterior fossa and primarily formed by the sphenoid and temporal bones.

- Sphenoid Bone: This bone is centrally located and resembles a butterfly. The sella turcica, a depression in the sphenoid bone, houses the pituitary gland. The foramen rotundum, foramen ovale, and foramen spinosum are also found in this region, allowing passage for various cranial nerves and blood vessels.

- Temporal Bone: This bone contains the petrous part, which houses the inner ear structures. The middle cranial fossa contains the temporal lobes of the brain and is critical for auditory and vestibular functions.

Key features in this region include:

- Foramina: Specific holes in the skull base, such as the foramen rotundum and foramen ovale, facilitate the exit and entry of cranial nerves and vessels.
- Cavernous Sinus: A venous sinus located laterally to the sella turcica, it is important for understanding vascular conditions affecting cranial nerves.

3. Posterior Cranial Fossa

The posterior cranial fossa is the most inferior of the three fossa and is formed by the occipital bone and parts of the temporal bones.

- Occipital Bone: This bone contains the foramen magnum, which is the large opening through which the spinal cord passes. The occipital condyles articulate with the first cervical vertebra (atlas).
- Temporal Bone: The petrous and mastoid parts of the temporal bone contribute to this region, housing the cerebellum and brainstem.

The posterior cranial fossa contains vital structures, including:

- Cerebellum: Responsible for coordination and balance.
- Brainstem: This structure regulates vital functions, including heartbeat and respiration.

CT Imaging of the Base of Skull

CT imaging is a valuable tool for evaluating the base of the skull due to its ability to provide detailed

cross-sectional images of bone and soft tissues.

1. Imaging Protocols

When performing a CT scan of the base of the skull, specific protocols are used to ensure clarity and detail. These may include:

- Positioning: The patient is typically positioned supine with the head in a neutral position.
- Slice Thickness: Thin slices (typically 1-2 mm) are acquired to enhance the visualization of intricate structures.
- Contrast Administration: In some cases, intravenous contrast is used to distinguish vascular structures and enhance visualization of lesions.

2. Key Imaging Findings

CT scans of the base of the skull can reveal various conditions, including:

- Fractures: Assessing for fractures in the cranial base, especially following trauma.
- Tumors: Identifying primary brain tumors or metastases that may impact the base of the skull.
- Infections: Detecting conditions such as osteomyelitis or abscesses that can arise from sinus disease.

Common signs to look for in CT imaging include:

- Bony Defects: Areas of discontinuity in the bone may indicate fractures.
- Soft Tissue Masses: Hyperdense or hypodense areas can represent tumors or infections.
- Air-fluid Levels: These may suggest the presence of an infection or fracture.

Clinical Implications

Understanding the CT anatomy of the base of the skull has significant clinical implications, particularly in emergency medicine and neurosurgery.

1. Trauma Management

In cases of head trauma, knowledge of the base of skull anatomy is critical for identifying possible injuries and associated complications. Management may involve:

- Surgical Intervention: In cases of significant fractures or hematomas.
- Monitoring for Complications: Such as cerebrospinal fluid leaks or infections.

2. Tumor Evaluation and Treatment

Tumors in the base of the skull can present unique challenges in diagnosis and treatment. CT imaging assists in:

- Characterizing Tumor Extent: Determining whether a tumor is invading surrounding structures.
- Surgical Planning: Assisting neurosurgeons in planning approaches for resection.

3. Vascular Considerations

The base of the skull is home to critical vascular structures, including the internal carotid arteries and the vertebral arteries. Conditions like carotid-cavernous fistulas and vertebrobasilar insufficiency necessitate thorough evaluation through imaging.

Conclusion

The base of skull CT anatomy encompasses a complex interplay of bony structures and soft tissues that play a vital role in cranial support and function. Understanding the anatomy and imaging characteristics of this region is essential for accurate diagnosis and effective management of various clinical conditions. As technology advances, the role of CT imaging continues to evolve, enhancing our ability to visualize and diagnose conditions affecting the base of the skull. A thorough grasp of this anatomy is invaluable for healthcare professionals involved in the treatment of neurological and head-related disorders, ensuring optimal patient care and outcomes.

Frequently Asked Questions

What structures are typically evaluated in a CT scan of the base of the skull?

A CT scan of the base of the skull typically evaluates the clivus, foramen magnum, cranial base, sphenoid bone, temporal bones, and surrounding vascular structures.

Why is a CT scan preferred over an MRI for evaluating acute head trauma at the base of the skull?

CT scans are preferred for acute head trauma because they are faster, more widely available, and excellent for detecting acute hemorrhages and fractures.

What are common pathologies that can be diagnosed with base of skull CT?

Common pathologies include fractures, tumors, infections like osteomyelitis, and vascular anomalies such as carotid-cavernous fistulas.

What is the significance of the foramen magnum in base of skull CT anatomy?

The foramen magnum is significant as it is the opening where the spinal cord passes into the skull, and its evaluation is crucial for assessing potential brainstem compression.

How does the orientation of the CT scan affect the visualization of base of skull structures?

The orientation of the CT scan, whether axial, coronal, or sagittal, can affect how well certain structures are visualized, with axial providing the best view of the foramina and coronal aiding in the assessment of tumors.

What role does contrast material play in a CT scan of the base of the skull?

Contrast material can enhance the visualization of vascular structures, tumors, and inflammatory processes, providing better delineation of lesions and surrounding anatomy.

What anatomical landmarks should be identified in a base of skull CT?

Key anatomical landmarks include the clivus, occipital condyles, petrous ridges of the temporal bones, and the internal auditory canals.

How can congenital abnormalities at the base of the skull be detected via CT?

Congenital abnormalities can be detected through careful evaluation of the bony structures and foramina, looking for variations in shape, size, or positioning that differ from normal anatomy.

Find other PDF article:

<https://soc.up.edu.ph/24-mark/pdf?ID=FdA01-1653&title=general-science-praxis-study-guide.pdf>

Base Of Skull Ct Anatomy

base -

Jul 25, 2024 · base"1. ...

basebasicbasis? -

Aug 7, 2020 · Base 8. He acted from base motives. •
basebasis“ ...

SDXL FLUX Pony ... SDXL Stable Diffusion ...

base basis basic base basis basic 1 base
" " " " " ...

```
base[""] = ""
Base["base"] = ""
...
```

Feb 8, 2025 · apexacebaseApexACE-BASEACE-BASECtrl+Shift+Esc ...

Feb 4, 2023 · baseXXXXXXXXXXXX“”XXXXbaseXXXXXXXXXXXX
XXXXXXXXXXXX ...

Aug 4, 2024 · base.apk.1 1. base.apk.1 " " .1 ...

XXXXXXXXXX "XXXXXXbaseXX12kXXXXX15XXXX10kSigning bonusXXXXXXX "XXXXXXXXXXXXoffer
packageXXXXXXXX19XX

2011 1

Jul 25, 2024 · base"base"1. ...

Aug 7, 2020 · Base 8. He acted from base motives. • basis

SDXL FLUX Pony SDXL Stable Diffusion ...

base basis basis basic base basis basic 1 base
" " " " " " ...

```
base["base"] = Base["base"]
...

```

apexacebase -

Feb 8, 2025 · apexacebaseApexACE-BASEACE-BASECtrl+Shift+Esc ...

baseXXbaseXX ...

Feb 4, 2023 · base“”baseXXXX

base.apk.1_

Aug 4, 2024 · base.apk.1 1. base.apk.1“” .1 ...

ssp ...

“XXbase12k1510kSigning bonus ”offer package19

-

2011 1

Explore the intricate base of skull CT anatomy in our detailed guide. Understand key structures and their relevance. Learn more to enhance your knowledge!

[Back to Home](#)