Axial Brain Mri Anatomy



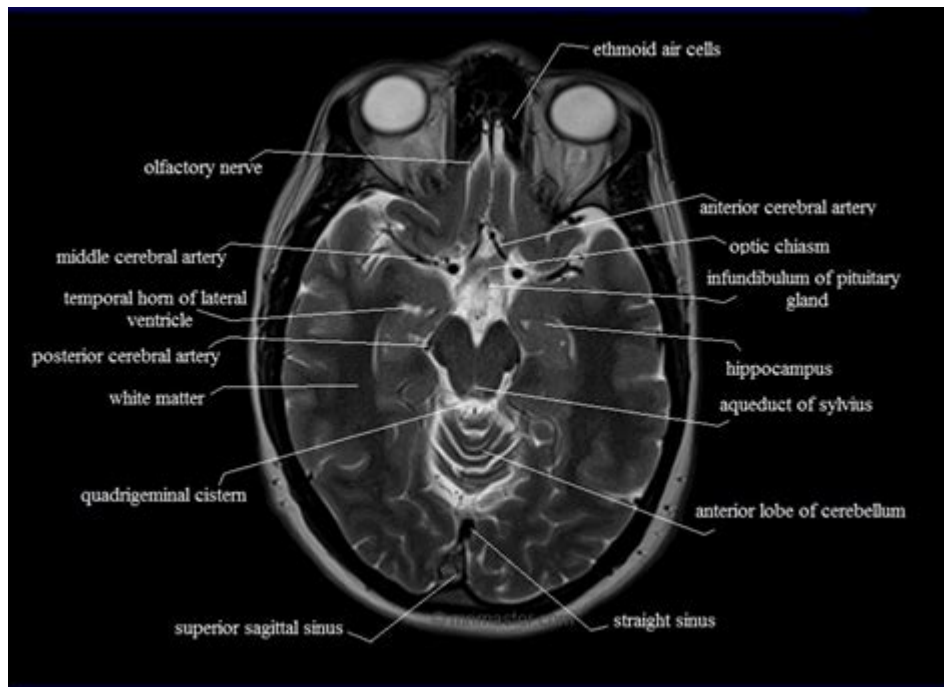

Axial brain MRI anatomy is a critical aspect of neuroimaging that allows clinicians and radiologists to visualize and analyze the intricate structures of the brain. Magnetic Resonance Imaging (MRI) utilizes strong magnetic fields and radio waves to generate detailed images of the brain's anatomy. Understanding axial brain MRI anatomy is essential for accurate diagnosis and treatment of various neurological conditions, including tumors, strokes, and neurodegenerative diseases. This article will delve into the anatomy visualized in axial brain MRI, discussing the various sections and structures, as well as their clinical significance.

Understanding Axial MRI Imaging

Axial MRI images are slices of the brain taken in a horizontal plane, parallel to the ground. This imaging technique provides a cross-sectional view of the brain, allowing for detailed examination of both cortical and subcortical structures.

Advantages of Axial MRI

1. **High Resolution:** MRI provides superior contrast resolution compared to CT scans, making it easier to differentiate between different types of tissues.
2. **Multiplanar Imaging:** Axial images can be reformatted to produce coronal and sagittal views, providing comprehensive information about brain anatomy.
3. **No Ionizing Radiation:** Unlike CT scans, MRI does not use ionizing radiation, making it safer for repeated imaging.

Key Anatomical Structures Visualized in Axial Brain MRI

In an axial brain MRI, several critical structures can be identified. Understanding these structures is essential for interpreting imaging results accurately.

Cerebral Cortex

The cerebral cortex is the outer layer of the brain and is responsible for various higher-order functions, including sensory perception, cognition, and motor control.

- Frontal Lobe: Located at the front of the brain, associated with reasoning, planning, and motor functions.
- Parietal Lobe: Positioned behind the frontal lobe, involved in processing sensory information.
- Temporal Lobe: Located beneath the frontal and parietal lobes, essential for auditory processing and memory.
- Occipital Lobe: Found at the back of the brain, primarily responsible for visual processing.

Subcortical Structures

Beneath the cerebral cortex are several critical subcortical structures visible in axial brain MRI.

- Basal Ganglia: A group of nuclei involved in motor control and learning. Key components include:
 - Caudate nucleus
 - Putamen
 - Globus pallidus
- Thalamus: Positioned at the top of the brainstem, this structure acts as a relay station for sensory information.
- Hypothalamus: Located below the thalamus, it regulates essential functions such as temperature control, hunger, and the sleep-wake cycle.
- Amygdala: Part of the limbic system, involved in emotion regulation and memory.
- Hippocampus: Critical for the formation of new memories and spatial navigation, located in the medial temporal lobe.

Ventricular System

The ventricular system consists of interconnected cavities filled with cerebrospinal fluid (CSF) that cushions the brain and removes waste.

- Lateral Ventricles: The largest cavities situated within each hemisphere of the brain.

- Third Ventricle: Located between the two thalami, it connects the lateral ventricles to the fourth ventricle.
- Fourth Ventricle: Positioned between the brainstem and the cerebellum, it drains CSF into the spinal canal.

Brainstem and Cerebellum in Axial MRI

The brainstem and cerebellum are critical areas of the central nervous system, visible in axial MRI scans.

Brainstem

The brainstem is responsible for regulating vital functions such as heart rate and breathing. It consists of three main parts:

1. Midbrain: The uppermost section, involved in vision, hearing, and motor control.
2. Pons: Positioned below the midbrain, it serves as a communication hub between different parts of the brain.
3. Medulla Oblongata: The lower section, which regulates autonomic functions including heart rate and respiration.

Cerebellum

Located at the back of the brain, the cerebellum is crucial for coordination, balance, and fine motor control. In axial MRI, it appears as a series of folds, known as folia, and is divided into two hemispheres, as well as a central vermis.

Clinical Applications of Axial Brain MRI Anatomy

Understanding axial brain MRI anatomy is vital for diagnosing and managing various neurological conditions. Below are some clinical applications.

Identifying Tumors

Axial MRI can help in locating brain tumors by visualizing their size, shape, and relationship to surrounding structures. Tumors can appear as hyperintense (bright) or hypointense (dark) areas depending on their composition.

Assessment of Stroke

In patients suspected of having a stroke, axial brain MRI can quickly identify areas of ischemia or hemorrhage. Diffusion-weighted imaging (DWI) is particularly useful in detecting early ischemic changes.

Evaluation of Neurodegenerative Diseases

Conditions such as Alzheimer's disease and Parkinson's disease can be assessed through axial MRI. Characteristic patterns of atrophy can be identified, such as hippocampal atrophy in Alzheimer's disease.

Trauma Assessment

In cases of head injury, axial brain MRI can reveal contusions, hematomas, and other structural changes that may not be apparent on CT scans.

Conclusion

Axial brain MRI anatomy is a fundamental area of study that enhances our understanding of the brain's structure and function. By providing detailed images of various brain regions, axial MRI plays a crucial role in diagnosing and managing numerous neurological conditions. Clinicians and radiologists must be adept at interpreting these images to ensure accurate patient care. Advances in MRI technology continue to improve our ability to visualize and understand the complex anatomy of the brain, ultimately enhancing our diagnostic capabilities and treatment outcomes.

Frequently Asked Questions

What is the primary purpose of an axial brain MRI?

The primary purpose of an axial brain MRI is to provide detailed cross-sectional images of the brain to help diagnose various neurological conditions and assess brain anatomy.

What anatomical structures can be visualized in an axial brain MRI?

An axial brain MRI can visualize structures such as the cerebral cortex, basal ganglia, thalamus, ventricles, brainstem, and cerebellum.

How does axial imaging differ from sagittal and coronal imaging in MRI?

Axial imaging provides horizontal slices of the brain, while sagittal imaging gives side views and coronal imaging provides frontal views, allowing for comprehensive assessment of brain structures.

What are common indications for performing an axial brain MRI?

Common indications include evaluating brain tumors, strokes, traumatic brain injuries, multiple sclerosis, and neurodegenerative diseases.

How does MRI differ from CT scans in visualizing brain anatomy?

MRI provides superior soft tissue contrast compared to CT scans, making it better for visualizing brain structures and abnormalities without radiation exposure.

What sequences are commonly used in axial brain MRI?

Common sequences include T1-weighted, T2-weighted, FLAIR, and diffusion-weighted imaging, each providing different contrasts and information about brain tissues.

What role does contrast agent play in axial brain MRI?

A contrast agent, typically gadolinium, enhances the visibility of blood vessels and certain lesions, making it easier to identify tumors and areas of inflammation.

What are the advantages of using axial brain MRI for diagnosing neurological disorders?

Advantages include high-resolution images, non-invasive nature, no ionizing radiation, and the ability to assess multiple types of brain tissue.

How is the axial view oriented during a brain MRI scan?

In an axial brain MRI, the images are oriented as if the patient is lying down, with the top of the image representing the anterior (front) and the bottom representing the posterior (back) of the brain.

What precautions should be taken before undergoing an axial brain MRI?

Patients should inform their doctor about any implants, pacemakers, or claustrophobia, as well as remove any metal objects that may interfere with the MRI.

Find other PDF article:

<https://soc.up.edu.ph/57-chart/files?trackid=XgT83-0176&title=telecaster-3-way-switch-wiring-diagram.pdf>

[Axial Brain Mri Anatomy](#)

Top 25 Lower Middle Market Investment Banks | Q1 2025 - axial.net

Axial is excited to release our Q1 2025 Lower Middle Market Investment Banking League Tables. To assemble this list, we reviewed the deal-making activities of 400+ investment banks and ...

142 Texas M&A Advisory Firms - Active Deal History | Axial

142 Texas M&A Advisory Firms with recent deal activity. 11k+ deals/year on our matching platform. Join funds, sponsors, owners, and advisors.

64 New York Business Brokers - Active Deal History | Axial

64 New York Business Brokers with recent deal activity. 11k+ deals/year on our matching platform. Join funds, sponsors, owners, and advisors.

19 Chicago Family Offices - Active Deal History | Axial

Top Family Offices in Chicago - Axial There are 19 Top Family Offices in Chicago included in Axial's lower middle market Directory. This Directory is populated with data from Axial's digital ...

17 Houston Private Equity Firms - Active Deal History | Axial

17 Houston Private Equity Firms with recent deal activity. 11k+ deals/year on our matching platform. Join funds, sponsors, owners, and advisors.

13 Washington, DC Investment Banks - Active Deal History - Axial

Axial's lower middle market M&A directory includes information on 13 Top Investment Banks in Washington, DC. All of the Top Investment Banks in Washington, DC featured in this Directory ...

Top 25 Lower Middle Market Investment Banks of 2023 - Axial

Axial is excited to release our 2023 Lower Middle Market Investment Banking League Tables. To assemble this list, we reviewed the 2023 deal-making activities of 807 investment banks and ...

63 Texas Investment Banks - Active Deal History | Axial

63 Texas Investment Banks with recent deal activity. 11k+ deals/year on our matching platform. Join funds, sponsors, owners, and advisors.

11 Missouri Investment Banks - Active Deal History | Axial

11 Missouri Investment Banks with recent deal activity. 11k+ deals/year on our matching platform. Join funds, sponsors, owners, and advisors.

Advisor Industry Awards: The Top 12 Deals of 2024 - Axial

Axial first introduced quarterly League Tables in 2019 to recognize the top Investment Banks and M&A Advisory Firms on Axial based on platform data and activity. Now, for the second year in ...

Top 25 Lower Middle Market Investment Banks | Q1 2025 - axial.net

Axial is excited to release our Q1 2025 Lower Middle Market Investment Banking League Tables. To assemble this list, we reviewed the deal-making activities of 400+ investment banks and advisory firms that met the qualifications to be considered for league tables last quarter.

142 Texas M&A Advisory Firms - Active Deal History | Axial

142 Texas M&A Advisory Firms with recent deal activity. 11k+ deals/year on our matching platform.

Join funds, sponsors, owners, and advisors.

64 New York Business Brokers - Active Deal History | Axial

64 New York Business Brokers with recent deal activity. 11k+ deals/year on our matching platform. Join funds, sponsors, owners, and advisors.

19 Chicago Family Offices - Active Deal History | Axial

Top Family Offices in Chicago - Axial There are 19 Top Family Offices in Chicago included in Axial's lower middle market Directory. This Directory is populated with data from Axial's digital deal marketing and deal sourcing platform. You can access more profiles of Top Family Offices in Chicago like these, by becoming a member of Axial.

17 Houston Private Equity Firms - Active Deal History | Axial

17 Houston Private Equity Firms with recent deal activity. 11k+ deals/year on our matching platform. Join funds, sponsors, owners, and advisors.

13 Washington, DC Investment Banks - Active Deal History - Axial

Axial's lower middle market M&A directory includes information on 13 Top Investment Banks in Washington, DC. All of the Top Investment Banks in Washington, DC featured in this Directory were populated with information from Axial's digital M&A platform. You can access more profiles of Top Investment Banks in Washington, DC like these, by becoming a member of Axial. No ...

Top 25 Lower Middle Market Investment Banks of 2023 - Axial

Axial is excited to release our 2023 Lower Middle Market Investment Banking League Tables. To assemble this list, we reviewed the 2023 deal-making activities of 807 investment banks and advisory firms that met the qualifications to be considered for league tables. In 2023, the sell-side membership brought 9,957 deals to market via the Axial ...

63 Texas Investment Banks - Active Deal History | Axial

63 Texas Investment Banks with recent deal activity. 11k+ deals/year on our matching platform. Join funds, sponsors, owners, and advisors.

11 Missouri Investment Banks - Active Deal History | Axial

11 Missouri Investment Banks with recent deal activity. 11k+ deals/year on our matching platform. Join funds, sponsors, owners, and advisors.

Advisor Industry Awards: The Top 12 Deals of 2024 - Axial

Axial first introduced quarterly League Tables in 2019 to recognize the top Investment Banks and M&A Advisory Firms on Axial based on platform data and activity. Now, for the second year in a row, we're spotlighting individual Axial sell-side members with the Advisor Industry Awards, celebrating the top closed deals of 2024 across 12 unique industries. Nominations came from ...

Explore the intricacies of axial brain MRI anatomy in our detailed guide. Understand key structures and their significance. Learn more to enhance your knowledge!

[Back to Home](#)