Anatomy Of Lateral Incisor



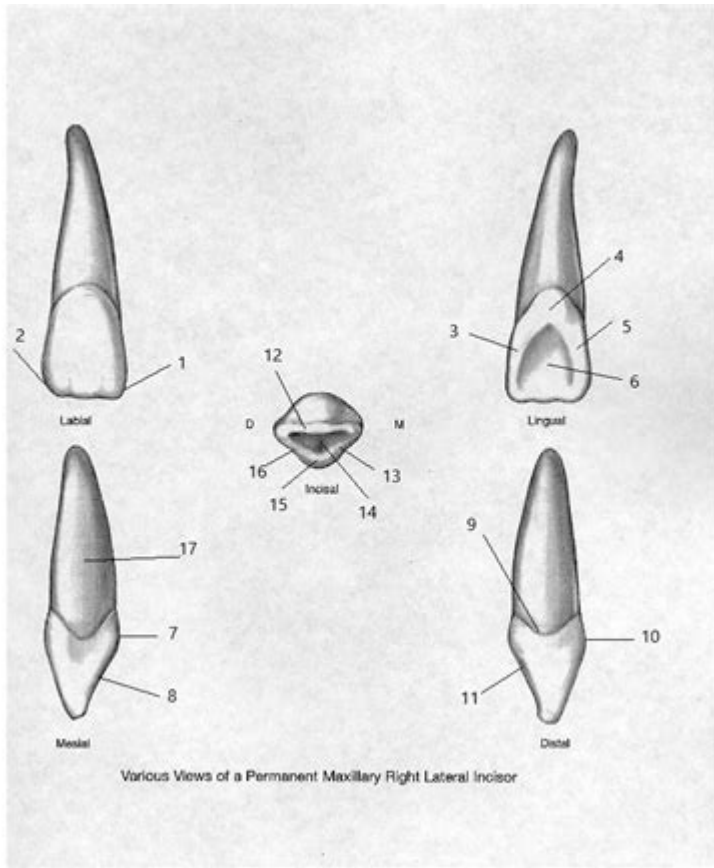

Anatomy of Lateral Incisor is a fascinating topic within the field of dentistry and dental anatomy. The lateral incisor is a critical component of the human dentition, playing a significant role in both aesthetics and functionality. Understanding its anatomy is essential for dental professionals and students alike, as it provides insights into dental health, orthodontics, and restorative practices. This article will delve into the detailed anatomy of the lateral incisor, exploring its structure, function, variations, and clinical significance.

Overview of Lateral Incisors

The lateral incisor is one of the four incisor teeth present in each quadrant of the dental arch. It is located next to the central incisor and is classified as a permanent tooth. Each person typically has four lateral incisors, two in the upper jaw (maxillary) and two in the lower jaw (mandibular).

Location and Eruption

1. Maxillary Lateral Incisors:

- Eruption Age: Generally erupts between 8 to 9 years of age.

- Position: Located to the right and left of the maxillary central incisors.

2. Mandibular Lateral Incisors:

- Eruption Age: Typically erupts between 7 to 8 years of age.
- Position: Situated to the right and left of the mandibular central incisors.

The lateral incisor is slightly smaller than the central incisor and plays a pivotal role in the alignment and spacing of teeth.

External Anatomy of Lateral Incisors

The external anatomy of the lateral incisor includes various surfaces, contours, and features that contribute to its overall appearance and function.

Tooth Surfaces

The lateral incisor has five distinct surfaces:

1. Facial Surface: The front surface that is visible when smiling.
2. Lingual Surface: The tongue-facing side, which is often less visible.
3. Mesial Surface: The surface facing the midline of the dental arch.
4. Distal Surface: The surface facing away from the midline.
5. Incisal Edge: The biting edge of the tooth, which is typically straight or slightly rounded.

Shape and Contours

The shape of the lateral incisor varies, but it typically exhibits the following characteristics:

- Crown Shape: The crown of the lateral incisor is generally more rounded compared to the central incisor. It may appear more tapered at the incisal edge.
- Incisal View: From an incisal view, the lateral incisor is often oval or rectangular in shape.

Dimensions and Measurements

The dimensions of the lateral incisor can vary among individuals, but typical measurements include:

- Crown Height: Approximately 22-25 mm for maxillary lateral incisors and slightly smaller for mandibular.
- Crown Width: Typically 6-8 mm at the widest point.
- Root Length: Generally ranges from 12-16 mm.

Internal Anatomy of Lateral Incisors

The internal anatomy of the lateral incisor comprises the pulp chamber, root canals, and associated structures, which play a vital role in tooth vitality and health.

Pulp Chamber and Canals

1. Pulp Chamber: The pulp chamber houses the dental pulp, which contains nerves and blood vessels.
 - The pulp chamber in lateral incisors tends to be smaller than that in central incisors.
2. Root Canals:
 - Maxillary lateral incisors typically have a single canal, although variations can occur.
 - Mandibular lateral incisors may also have a single canal, but two canals have been reported in some cases.

Dental Pulp and Its Functions

The dental pulp serves several crucial functions:

- Nourishment: Supplies nutrients to the tooth through blood vessels.
- Sensation: Provides the sensation of heat, cold, and pressure.
- Defense: Helps in the formation of secondary and tertiary dentin in response to damage.

Variations in Lateral Incisors

Lateral incisors exhibit some variability in terms of size, shape, and number of roots or canals. Understanding these variations is important for diagnosis and treatment.

Size and Shape Variations

- Peg-shaped Lateral Incisors: Some individuals may have lateral incisors that are smaller and conical in shape, often referred to as "peg-shaped" incisors. This condition is often genetic and can affect aesthetics.
- Widely Spaced Lateral Incisors: In some cases, lateral incisors may be spaced farther apart due to anatomical variations or crowding.

Root and Canal Variations

- Multiple Canals: Although rare, maxillary lateral incisors can occasionally present with two canals. Proper endodontic treatment must consider these variations.
- Root Morphology: Root shapes can vary, with some lateral incisors exhibiting curved or dilacerated roots, which can complicate dental procedures.

Clinical Significance

The anatomy of the lateral incisor holds significant clinical relevance for dental professionals, especially in restorative and orthodontic dentistry.

Restorative Dentistry

1. Crown Preparation: Understanding the size and shape of the lateral incisor is crucial for proper crown preparation, ensuring a good fit and aesthetic result.
2. Composite Fillings: Knowledge of the tooth's anatomy aids in the placement of composite materials to restore carious lesions effectively.

Orthodontics

- Alignment: The position and shape of lateral incisors are vital in orthodontic planning and treatment, particularly in cases of crowding or spacing.
- Extraction Decisions: In some orthodontic treatments, lateral incisors may be considered for extraction to create space for proper alignment of other teeth.

Conclusion

The anatomy of lateral incisor is complex yet essential for understanding the overall structure and function

of the dentition. From its external features to its internal composition, each aspect plays a crucial role in dental health and aesthetics. Variations in size, shape, and root morphology highlight the importance of personalized dental care. For dental professionals, a thorough understanding of the lateral incisor's anatomy is imperative for effective diagnosis, treatment planning, and successful outcomes in restorative and orthodontic practices. As research and technology continue to advance in dentistry, the appreciation for the intricate design of dental anatomy will only deepen, enhancing the ability to provide comprehensive patient care.

Frequently Asked Questions

What are the key anatomical features of the lateral incisor?

The lateral incisor typically has a single root, a rounded crown with a narrower mesial and distal profile compared to the central incisor, and a prominent cingulum on the lingual surface.

How does the anatomy of the lateral incisor differ between primary and permanent teeth?

Primary lateral incisors are smaller and have a more bulbous crown with thinner enamel compared to their permanent counterparts, which are larger and have more defined anatomical features.

What is the typical eruption timeline for lateral incisors?

Permanent lateral incisors usually erupt between the ages of 8 and 9 years, while primary lateral incisors typically emerge around 7 to 8 months of age.

What role do lateral incisors play in occlusion and aesthetics?

Lateral incisors contribute to the overall aesthetic of the smile, assist in proper alignment of the bite, and help guide the movement of the jaw during chewing.

What are common dental issues associated with lateral incisors?

Common issues include hypoplasia, where the enamel is underdeveloped, and impaction, where the tooth fails to erupt properly, often leading to orthodontic treatment needs.

How does the lateral incisor's anatomy influence restorative procedures?

The unique shape and positioning of the lateral incisor require careful consideration during restorative procedures, as their narrower size and proximity to other teeth can affect material selection and technique.

Find other PDF article:

[https://soc.up.edu.ph/64-frame/pdf?dataid=XoR76-3342&title=ver-historias-en-instagram-anonimo.p
df](https://soc.up.edu.ph/64-frame/pdf?dataid=XoR76-3342&title=ver-historias-en-instagram-anonimo.pdf)

[Anatomy Of Lateral Incisor](#)

[1.68](#) - [52pojie.cn](#)

Apr 24, 2022 · [https://pan ...](#)

2020 - [52pojie.cn](#)

Mar 24, 2020 · 2020 app v2020.0.73 802M 4.X [hr] 2020 ...

human anatomy atlas - ...

Apr 14, 2020 · human anatomy atlas

[52pojie.cn](#)

Jun 2, 2021 · [] []

body Human Anatomy Atlas -

Nov 10, 2018 · visible body Human Anatomy Atlas 3D app ...

Organon Anatomy -

Jul 25, 2019 · 3D ...

Complete Anatomy windows - [52pojie.cn](#)

Apr 2, 2021 · Complete Anatomy windows [] ... » 1 2 / 2

[52pojie.cn](#)

Mar 21, 2016 · PC iPhone

[1.68](#) - [52pojie.cn](#)

Apr 24, 2022 · [https://pan ...](#)

2020 - [52pojie.cn](#)

Mar 24, 2020 · 2020 app v2020.0.73 802M 4.X [hr] 2020 ...

human anatomy atlas - ...

Apr 14, 2020 · human anatomy atlas

[52pojie.cn](#)

Jun 2, 2021 · [] []

body Human Anatomy Atlas -

Nov 10, 2018 · visible body Human Anatomy Atlas 3D app
...

Organon Anatomy - 0000

Jul 25, 2019 · 3D

Complete Anatomy windows - - 52pojie.cn

Apr 2, 2021 · Complete Anatomy windows [] [] ... » 1 2 / 2 [] []

Android - 面试题 - 52pojie.cn

Mar 21, 2016 · PC iPhone

Explore the anatomy of lateral incisor teeth

[Back to Home](#)