Anatomy Of Central Incisor



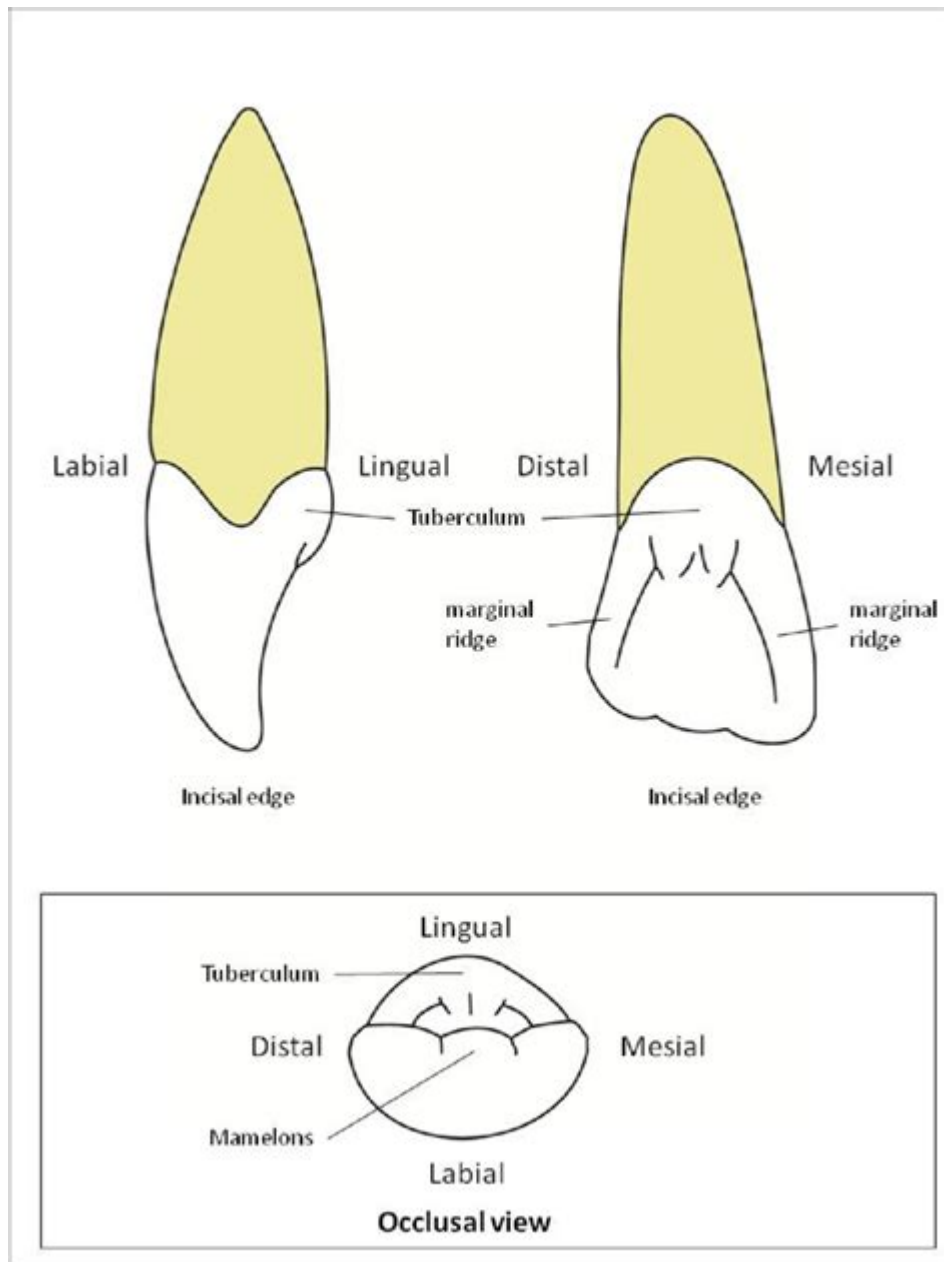

ANATOMY OF CENTRAL INCISOR IS A FASCINATING SUBJECT THAT DELVES INTO THE STRUCTURE AND FUNCTION OF ONE OF THE MOST PROMINENT TEETH IN THE HUMAN MOUTH. CENTRAL INCISORS ARE THE FIRST TEETH TO EMERGE IN THE DENTAL ARCH, PLAYING A CRUCIAL ROLE IN BOTH AESTHETICS AND FUNCTION. THIS ARTICLE WILL EXPLORE THE ANATOMY OF THE CENTRAL INCISOR, DETAILING ITS EXTERNAL AND INTERNAL FEATURES, DEVELOPMENT, VARIATIONS, AND ITS IMPORTANCE IN DENTAL HEALTH.

WHAT ARE CENTRAL INCISORS?

CENTRAL INCISORS ARE THE TWO FRONT TEETH LOCATED IN THE UPPER AND LOWER JAWS. IN ADULTS, THERE ARE FOUR CENTRAL INCISORS—TWO IN THE MAXILLARY (UPPER) ARCH AND TWO IN THE MANDIBULAR (LOWER) ARCH. THEIR PRIMARY FUNCTIONS INCLUDE:

- CUTTING AND SLICING FOOD
- FACILITATING SPEECH
- CONTRIBUTING TO FACIAL AESTHETICS

EXTERNAL ANATOMY OF CENTRAL INCISORS

THE EXTERNAL ANATOMY OF CENTRAL INCISORS INCLUDES SEVERAL KEY FEATURES THAT CONTRIBUTE TO THEIR FUNCTION AND APPEARANCE.

CROWN

THE CROWN IS THE VISIBLE PART OF THE TOOTH ABOVE THE GUM LINE. IT IS CHARACTERIZED BY:

- SHAPE: THE CROWN OF A CENTRAL INCISOR IS TYPICALLY WIDER MESIODISTALLY (FROM THE MIDDLE TO THE SIDE) THAN IT IS BUCCOLINGUALLY (FROM THE FRONT TO THE BACK). THIS SHAPE ALLOWS FOR EFFECTIVE CUTTING.
- SURFACE: THE ENAMEL, WHICH IS THE OUTERMOST LAYER OF THE CROWN, IS SMOOTH AND SHINY, PROVIDING A PROTECTIVE BARRIER AGAINST DECAY.

Root

THE ROOT ANCHORS THE TOOTH INTO THE JAWBONE AND COMPRISES:

- LENGTH: THE ROOT OF A CENTRAL INCISOR IS GENERALLY LONGER IN THE MAXILLARY ARCH THAN IN THE MANDIBULAR ARCH.
- SHAPE: IT IS USUALLY CONICAL AND SINGLE-ROOTED, ALTHOUGH SOME INDIVIDUALS MAY HAVE VARIATIONS.

INCISAL EDGE

THE INCISAL EDGE IS THE BITING SURFACE OF THE CENTRAL INCISOR. IT IS:

- STRAIGHT: THE INCISAL EDGE IS TYPICALLY STRAIGHT, PROVIDING A SHARP EDGE THAT AIDS IN CUTTING FOOD.
- WEAR: OVER TIME, THE INCISAL EDGE MAY SHOW SIGNS OF WEAR DUE TO THE FORCES EXERTED DURING CHEWING.

INTERNAL ANATOMY OF CENTRAL INCISORS

THE INTERNAL STRUCTURE OF CENTRAL INCISORS IS JUST AS IMPORTANT AS THE EXTERNAL FEATURES. UNDERSTANDING THIS ANATOMY IS VITAL FOR DENTAL PROFESSIONALS WHEN DIAGNOSING AND TREATING DENTAL ISSUES.

PULP CAVITY

THE PULP CAVITY IS THE INNERMOST PART OF THE TOOTH AND CONTAINS:

- NERVES: THE PULP CONTAINS NERVE FIBERS THAT PROVIDE SENSATION.

- BLOOD VESSELS: THESE VESSELS SUPPLY NUTRIENTS TO THE TOOTH.

DENTIN

DENTIN IS THE LAYER SURROUNDING THE PULP CAVITY AND IS:

- YELLOWISH: DENTIN HAS A YELLOWISH TINT AND IS LESS DENSE THAN ENAMEL.
- SENSITIVE: IT IS SENSITIVE AND CAN TRANSMIT SENSATIONS FROM THE OUTER LAYERS TO THE PULP.

ENAMEL

ENAMEL IS THE HARDEST SUBSTANCE IN THE HUMAN BODY AND SERVES TO:

- PROTECT: IT PROTECTS THE UNDERLYING DENTIN AND PULP FROM BACTERIA AND DECAY.
- AESTHETICS: THE ENAMEL GIVES THE TOOTH ITS WHITE APPEARANCE.

DEVELOPMENT OF CENTRAL INCISORS

THE DEVELOPMENT OF CENTRAL INCISORS OCCURS IN STAGES, STARTING FROM THE EMBRYONIC PHASE AND CONTINUING INTO EARLY CHILDHOOD.

TOOTH ERUPTION

CENTRAL INCISORS TYPICALLY ERUPT IN THE FOLLOWING TIMELINE:

- MAXILLARY CENTRAL INCISORS: ERUPT BETWEEN 7-8 YEARS OF AGE.
- MANDIBULAR CENTRAL INCISORS: ERUPT SLIGHTLY EARLIER, BETWEEN 6-7 YEARS OF AGE.

FORMATION

THE FORMATION OF CENTRAL INCISORS INVOLVES SEVERAL STEPS:

1. BUD STAGE: THE INITIAL FORMATION OF THE TOOTH BEGINS WITH THE DENTAL LAMINA, WHICH LEADS TO THE FORMATION OF A TOOTH BUD.
2. CAP STAGE: THE BUD DEVELOPS INTO A CAP SHAPE AS IT GROWS AND DIFFERENTIATES INTO VARIOUS DENTAL TISSUES.
3. BELL STAGE: THE TOOTH TAKES ON A BELL SHAPE, AND THE ENAMEL ORGAN FORMS, SETTING THE STAGE FOR ENAMEL PRODUCTION.
4. MATURATION: AFTER THE TOOTH ERUPTS, IT CONTINUES TO MATURE AND HARDEN.

VARIATIONS IN CENTRAL INCISORS

WHILE CENTRAL INCISORS GENERALLY HAVE A STANDARD ANATOMY, VARIATIONS CAN OCCUR DUE TO GENETICS, ENVIRONMENTAL FACTORS, AND DENTAL HEALTH.

SHAPE VARIATIONS

CENTRAL INCISORS CAN EXHIBIT DIFFERENT SHAPES, INCLUDING:

- PEG-SHAPED: SOME INDIVIDUALS MAY HAVE NARROWER, PEG-SHAPED INCISORS.
- DOUBLE-ROOTED: IN RARE CASES, A CENTRAL INCISOR MAY DEVELOP WITH TWO ROOTS INSTEAD OF ONE.

COLOR VARIATIONS

CENTRAL INCISORS CAN ALSO SHOW COLOR VARIATIONS, WHICH MAY RESULT FROM:

- DIET: FOODS AND BEVERAGES CAN STAIN TEETH.
- GENETICS: SOME INDIVIDUALS HAVE NATURALLY DARKER OR LIGHTER TEETH.

THE IMPORTANCE OF CENTRAL INCISORS IN DENTAL HEALTH

CENTRAL INCISORS PLAY A SIGNIFICANT ROLE IN OVERALL DENTAL HEALTH AND SHOULD BE CARED FOR PROPERLY TO PREVENT DECAY AND OTHER ISSUES.

COMMON DENTAL ISSUES

SEVERAL DENTAL PROBLEMS CAN AFFECT CENTRAL INCISORS, INCLUDING:

- CAVITIES: DECAY CAN OCCUR IF PROPER ORAL HYGIENE IS NOT MAINTAINED.
- SENSITIVITY: EXPOSED DENTIN MAY LEAD TO INCREASED SENSITIVITY TO HOT OR COLD STIMULI.
- ALIGNMENT ISSUES: MISALIGNMENT CAN AFFECT CHEWING AND SPEECH.

PREVENTIVE CARE

TO MAINTAIN HEALTHY CENTRAL INCISORS, CONSIDER THE FOLLOWING PREVENTIVE MEASURES:

- REGULAR BRUSHING: BRUSH AT LEAST TWICE A DAY WITH FLUORIDE TOOTHPASTE.
- FLOSSING: DAILY FLOSSING HELPS REMOVE PLAQUE BETWEEN TEETH.
- DENTAL CHECK-UPS: REGULAR VISITS TO THE DENTIST FOR CHECK-UPS AND CLEANINGS ARE ESSENTIAL.

CONCLUSION

UNDERSTANDING THE **ANATOMY OF CENTRAL INCISOR** TEETH IS CRUCIAL FOR APPRECIATING THEIR ROLE IN OUR ORAL HEALTH. FROM THEIR EXTERNAL FEATURES TO THEIR INTERNAL STRUCTURES, CENTRAL INCISORS SERVE VITAL FUNCTIONS IN OUR DAILY LIVES. BY BEING AWARE OF THEIR DEVELOPMENT, VARIATIONS, AND IMPORTANCE IN DENTAL HEALTH, INDIVIDUALS CAN TAKE PROACTIVE STEPS TO CARE FOR THEIR INCISORS, ENSURING A HEALTHY AND FUNCTIONAL SMILE FOR YEARS TO COME.

FREQUENTLY ASKED QUESTIONS

WHAT IS THE BASIC STRUCTURE OF A CENTRAL INCISOR?

THE CENTRAL INCISOR CONSISTS OF A CROWN, ROOT, ENAMEL, DENTIN, PULP CHAMBER, AND PERIODONTAL LIGAMENT. THE CROWN IS VISIBLE ABOVE THE GUM LINE, WHILE THE ROOT ANCHORS THE TOOTH IN THE JAWBONE.

HOW MANY CENTRAL INCISORS DOES AN ADULT HUMAN TYPICALLY HAVE?

AN ADULT HUMAN TYPICALLY HAS FOUR CENTRAL INCISORS, TWO IN THE UPPER JAW (MAXILLARY) AND TWO IN THE LOWER JAW (MANDIBULAR).

WHAT IS THE ROLE OF THE CENTRAL INCISOR IN DENTAL FUNCTION?

THE CENTRAL INCISOR PLAYS A CRUCIAL ROLE IN CUTTING FOOD DUE TO ITS SHARP EDGE. IT IS ALSO IMPORTANT FOR ARTICULATION AND AESTHETICS IN THE SMILE.

WHAT ARE THE KEY DIFFERENCES BETWEEN MAXILLARY AND MANDIBULAR CENTRAL INCISORS?

MAXILLARY CENTRAL INCISORS ARE GENERALLY LARGER, BROADER, AND HAVE A MORE PROMINENT CURVATURE THAN MANDIBULAR CENTRAL INCISORS, WHICH ARE SMALLER AND HAVE A FLATTER SHAPE.

WHAT IS THE TYPICAL AGE FOR THE ERUPTION OF CENTRAL INCISORS?

MAXILLARY CENTRAL INCISORS TYPICALLY ERUPT BETWEEN 7 TO 8 YEARS OF AGE, WHILE MANDIBULAR CENTRAL INCISORS USUALLY ERUPT BETWEEN 6 TO 7 YEARS.

WHAT CONDITIONS CAN AFFECT THE HEALTH OF CENTRAL INCISORS?

CONDITIONS SUCH AS DENTAL CARIES, GUM DISEASE, TRAUMA, AND CONGENITAL ANOMALIES LIKE HYPOPLASIA CAN SIGNIFICANTLY AFFECT THE HEALTH OF CENTRAL INCISORS.

HOW ARE CENTRAL INCISORS DIFFERENT IN PRIMARY (BABY) TEETH COMPARED TO PERMANENT TEETH?

PRIMARY CENTRAL INCISORS ARE SMALLER, HAVE THINNER ENAMEL, AND ARE MORE ROUNDED COMPARED TO PERMANENT CENTRAL INCISORS, WHICH ARE LARGER AND HAVE A MORE DEFINED SHAPE.

WHAT IS THE SIGNIFICANCE OF THE PULP CHAMBER IN CENTRAL INCISORS?

THE PULP CHAMBER CONTAINS NERVES AND BLOOD VESSELS THAT SUPPLY THE TOOTH. IT PLAYS A VITAL ROLE IN TOOTH VITALITY AND SENSITIVITY.

HOW CAN CENTRAL INCISORS BE RESTORED IF DAMAGED?

DAMAGED CENTRAL INCISORS CAN BE RESTORED USING VARIOUS METHODS SUCH AS DENTAL BONDING, CROWNS, VENEERS, OR ROOT CANAL TREATMENT, DEPENDING ON THE EXTENT OF THE DAMAGE.

Find other PDF article:

<https://soc.up.edu.ph/15-clip/Book?docid=ZYB96-5671&title=core-values-in-physical-therapy.pdf>

[Anatomy Of Central Incisor](#)

[1.68 - - 52pojie.cn](#)

Apr 24, 2022 · [https://pan ...](https://pan...)

2020 - - 52pojie.cn

Mar 24, 2020 · 2020 app v2020.0.73 802M 4.X [hr] 2020 ...

[human anatomy atlas - ...](#)

Apr 14, 2020 · human anatomy atlas

- - 52pojie.cn

Jun 2, 2021 · [] []

body Human Anatomy Atlas -

Nov 10, 2018 · visible body Human Anatomy Atlas 3D app

[Organon Anatomy -](#)

Jul 25, 2019 · 3D

[Complete Anatomy windows - - 52pojie.cn](#)

Apr 2, 2021 · Complete Anatomy windows [] ... » 1 2 / 2

[Android - - 52pojie.cn](#)

Mar 21, 2016 · PC iPhone

1.68 - - 52pojie.cn

Apr 24, 2022 · [https://pan ...](https://pan...)

2020 - - 52pojie.cn

Mar 24, 2020 · 2020 app v2020.0.73 802M 4.X [hr] 2020 ...

[human anatomy atlas - ...](#)

Apr 14, 2020 · human anatomy atlas

- - 52pojie.cn

Jun 2, 2021 · [] []

body Human Anatomy Atlas -

Nov 10, 2018 · visible body Human Anatomy Atlas 3D app

[Organon Anatomy -](#)

Jul 25, 2019 · 3D

https://www.52 ...

Complete Anatomy windows - - 52pojie.cn

Apr 2, 2021 · Complete Anatomy windows [] ... » 1 2 / 2

Android - - 52pojie.cn

Mar 21, 2016 · PCiPhone

Explore the anatomy of central incisor teeth

[Back to Home](#)