Anatomy Of A Male Bird



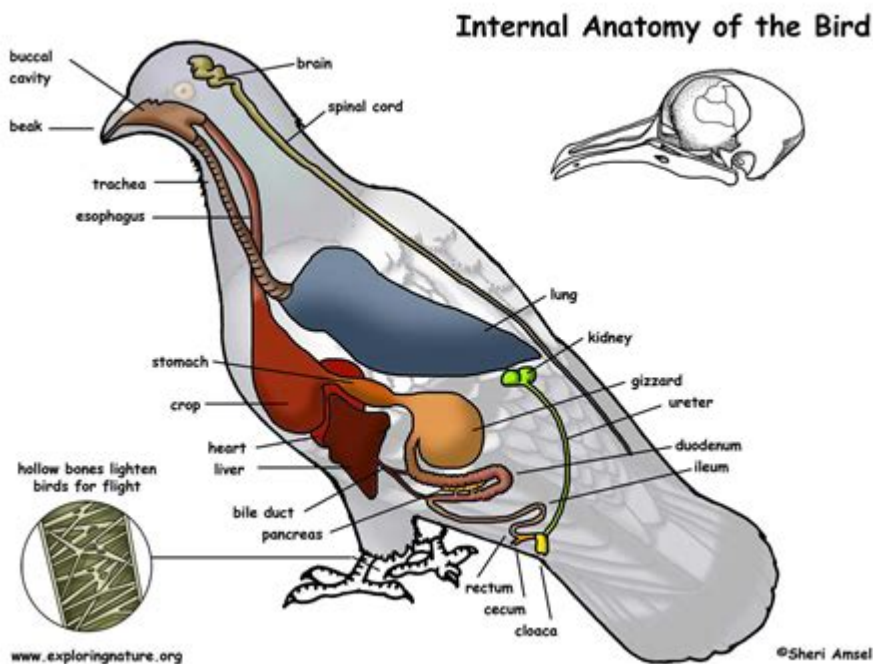

Anatomy of a male bird is a fascinating subject that combines aspects of biology, evolution, and environmental adaptation. Birds, with their diverse sizes, colors, and behaviors, exhibit unique anatomical features that are crucial for their survival and reproduction. This article will delve into the intricate anatomy of male birds, exploring their skeletal structure, musculature, respiratory system, and reproductive anatomy, among other aspects.

The Skeletal Structure of Male Birds

The skeletal system of male birds is specially adapted for flight, which differentiates them from mammals. Here are some key features:

- **Hollow Bones:** Male birds possess lightweight, hollow bones that reduce their overall body weight, allowing for efficient flight.
- **Fused Bones:** Certain bones, such as the collarbone (furcula), are fused together to create a strong yet lightweight framework.
- **Keel:** The keel, or carina, is an extension of the breastbone that provides an attachment point for powerful flight muscles.
- **Flexible Joints:** The joints in a bird's skeleton are often more flexible than those of mammals, allowing for a greater range of motion during flight.

The skeletal structure not only supports flight but also protects vital organs. In male birds, certain adaptations can be observed, especially in species known for elaborate mating displays or aggressive territorial behaviors.

Musculature of Male Birds

Muscle structure in male birds plays a critical role in their ability to fly, mate, and defend territories. The major muscle groups include:

Flight Muscles

The flight muscles are predominantly located in the breast region. They include:

- **Pectoralis Major:** This muscle is crucial for the downstroke of the wing, providing the thrust necessary for lift.
- **Supracoracoideus:** This muscle aids in the upstroke of the wing, allowing the bird to lift its wings after the downstroke.

Leg Muscles

The muscles in the legs of male birds are adapted for various functions, including perching, walking, and fighting. Key muscle groups include:

- **Flexor Muscles:** These muscles allow for gripping and perching on branches.
- **Extensor Muscles:** Important for movement and takeoff.

The balance of muscle mass in male birds can also be influenced by their mating strategies; for example, some species may develop stronger leg muscles for combat during courtship.

The Respiratory System of Male Birds

The respiratory system of male birds is highly specialized and efficient, allowing for the high metabolic demands of flight. The key features include:

- **Air Sacs:** Male birds possess a system of air sacs that facilitate continuous airflow through the lungs, ensuring a high level of oxygen exchange.
- **Efficient Lungs:** The lungs of birds are structured to provide a more efficient gas exchange than those of mammals, enabling sustained activity.
- **Bronchi and Parabronchi:** These structures allow for the passage of air in a one-way system, enhancing the efficiency of breathing.

The ability to maintain high levels of oxygen is particularly important during mating displays or territorial fights, where energy expenditure can be significant.

The Digestive System of Male Birds

The digestive system of male birds is adapted to their diets, which can vary widely from seeds to insects and fruits. Key components include:

- **Beak:** The beak shape is often a reflection of the bird's diet, with some males possessing larger or differently shaped beaks for foraging or mating displays.
- **Gizzard:** This muscular organ grinds food, especially important for seed-eating birds.
- **Crop:** The crop serves as a storage pouch, allowing birds to eat quickly and digest later.

The digestive adaptations of male birds can significantly affect their reproductive success, as access to food impacts energy levels during mating seasons.

Reproductive Anatomy of Male Birds

The reproductive system of male birds is particularly interesting, as it has evolved distinct features to enhance mating success. Key components include:

Testes

In male birds, the testes are located internally and are typically small in size. During the breeding season, they can increase significantly in size to produce sperm efficiently.

Copulatory Organs

Unlike mammals, most male birds do not have a penis. Instead, they have a cloacal protuberance that aids in sperm transfer during mating. This unique system can include:

- **Cloaca:** A shared opening for excretion and reproduction.
- **Fertilization:** Internal fertilization occurs, requiring precise alignment during mating.

The reproductive anatomy of male birds is often influenced by sexual selection, with some species exhibiting elaborate courtship behaviors to attract females.

Behavioral and Environmental Adaptations

The anatomy of male birds is not just about physical structures; behavior and environment also play significant roles. Males often engage in various activities that showcase their physical attributes:

- **Courtship Displays:** Many male birds perform elaborate dances, songs, or displays to attract females, which can highlight their physical condition and genetic quality.
- **Territorial Defense:** Males will often defend territories against rivals, showcasing their strength and fitness.
- **Nesting Behaviors:** Some males take an active role in nest building, which can also influence female choice.

These behaviors, combined with their anatomical features, help male birds navigate their environments and improve their chances of reproductive success.

Conclusion

The **anatomy of a male bird** is a complex interplay of physical structures and behaviors adapted for survival and reproduction. From their lightweight skeletons and powerful flight muscles to their specialized respiratory systems and reproductive anatomy, male birds have evolved unique characteristics that enhance their fitness in the wild. Understanding these anatomical features not only enriches our knowledge of avian biology but also highlights the intricate relationships between form, function, and behavior in the natural world. Whether through flight, song, or courtship displays, the anatomy of male

birds plays a vital role in their survival and success, making them one of nature's most intriguing creatures.

Frequently Asked Questions

What are the primary external features of a male bird's anatomy?

The primary external features include feathers, beak, legs, and feet. Male birds often display brighter plumage compared to females, especially during the breeding season.

How do male birds reproduce anatomically?

Male birds reproduce through a process called cloacal copulation, where the male's cloaca comes into contact with the female's cloaca to transfer sperm.

What role do the testes play in male birds?

The testes produce sperm and hormones, particularly testosterone, which influences male secondary sexual characteristics and behaviors.

What is the significance of the syrinx in male birds?

The syrinx is the vocal organ of birds, located at the junction of the trachea and bronchi. In male birds, it allows for complex vocalizations used in mating calls and territory defense.

How does the anatomy of male birds differ during the breeding season?

During the breeding season, male birds may exhibit increased testicular size, enhanced coloration, and more pronounced courtship behaviors, all driven by hormonal changes.

What adaptations do male birds have for attracting mates?

Male birds often possess vibrant colors, elaborate plumage, and engaging courtship displays or songs, which are adaptations to attract females and establish dominance.

Find other PDF article:

<https://soc.up.edu.ph/42-scope/pdf?ID=pKe39-4168&title=my-heart-is-filled-with-thankfulness-sheet-music.pdf>

Anatomy Of A Male Bird

1.68 - 52pojie.cn

Apr 24, 2022 · <https://pan ...>

2020年11月11日app - 11月11日 - 52pojie.cn

Mar 24, 2020 · appv2020.0.73 802M 4.X [hr] 2020 ...

human anatomy atlas - ...

Apr 14, 2020 · [human anatomy atlas](#)

□□□□□□□□ - □□□□ - 52pojie.cn

Jun 2, 2021 · [] [] [] [] [] [] [] [] [] []

body Human Anatomy Atlas -

Nov 10, 2018 · visible body Human Anatomy Atlas 3D app

Organon Anatomy -

Jul 25, 2019 · 3D

Complete Anatomy windows - - 52pojie.cn

Apr 2, 2021 · Complete Anatomy windows [] ... » 1 2 / 2 []

Android - 面试题 - 52pojie.cn

Mar 21, 2016 · [PC](#) [iPhone](#)

1.68 - pojie.cn

Apr 24, 2022 · [https://pan ...](#)

2020 蓝桥杯省赛 app - pojie - 52pojie.cn

Mar 24, 2020 · 2020 app v2020.0.73 802M 4.X [hr] 2020 ...

human anatomy atlas - ...

Apr 14, 2020 · [human anatomy atlas](#)

52pojie.cn

[illegible]

body Human Anatomy Atlas -

Nov 10, 2018 · visible body Human Anatomy Atlas [3D] app

□□□□□*Organon Anatomy*□□□□□ - □□□□

Jul 25, 2019 · 3D

https://www.52 ...

Complete Anatomy windows - - 52pojie.cn

Apr 2, 2021 · Complete Anatomy windows [] ... » 1 2 / 2

Android - - 52pojie.cn

Mar 21, 2016 · PCiPhone

Explore the fascinating anatomy of a male bird

[Back to Home](#)