

Anatomy Of Lower Limb Muscles



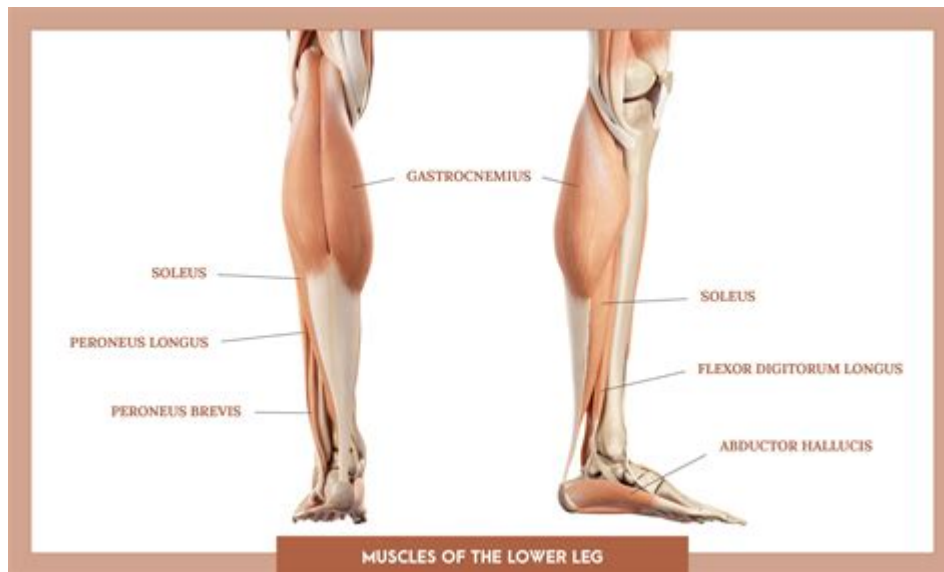

Anatomy of Lower Limb Muscles is a complex and fascinating subject that plays a crucial role in human movement and function. The lower limb is divided into several regions, including the hip, thigh, knee, leg, and foot, each containing a unique set of muscles responsible for various actions such as walking, running, jumping, and maintaining balance. Understanding the anatomy of these muscles not only provides insights into biomechanics but also aids in diagnosing and treating injuries and disorders related to the lower extremities.

Overview of Lower Limb Muscles

The muscles of the lower limb can be classified based on their locations and functions. They can be grouped into three main categories:

1. Hip and Thigh Muscles
2. Knee Muscles
3. Leg and Foot Muscles

Each category encompasses various muscle groups contributing to the overall functionality of the lower limb.

Hip and Thigh Muscles

The muscles in the hip and thigh region are primarily responsible for movements such as flexion, extension, abduction, adduction, and rotation of the thigh. This section discusses the major muscle groups found in this area.

Anterior Compartment Muscles

The anterior compartment primarily contains the quadriceps femoris muscle group, which is crucial for knee extension.

- Rectus Femoris: This muscle originates from the anterior inferior iliac spine and the superior rim of the acetabulum. It extends the knee and aids in hip flexion.
- Vastus Lateralis: Located on the outer side of the thigh, it originates from the greater trochanter and the linea aspera of the femur, contributing to knee extension.
- Vastus Medialis: This muscle is situated on the inner thigh, originating from the linea aspera and stabilizing the patella during movement.
- Vastus Intermedius: Found beneath the rectus femoris, it originates from the anterior and lateral surfaces of the femur.

Posterior Compartment Muscles

The posterior compartment includes muscles that primarily facilitate hip extension and knee flexion.

- Hamstrings: This group consists of three major muscles:
- Biceps Femoris: Has two heads (long and short); the long head originates from the ischial tuberosity, while the short head originates from the linea aspera, both inserting on the head of the fibula. It flexes the knee and extends the hip.
- Semitendinosus: Originating from the ischial tuberosity, it inserts into the upper part of the tibia and aids in knee flexion and hip extension.
- Semimembranosus: Also originating from the ischial tuberosity, it inserts into the posterior part of the medial condyle of the tibia, serving similar functions as the semitendinosus.

Medial Compartment Muscles

The medial compartment primarily consists of adductor muscles responsible for adducting the thigh.

- Adductor Longus: It originates from the pubis and inserts into the middle third of the linea aspera.
- Adductor Brevis: Originates from the inferior ramus of the pubis and assists in adduction and flexion of the thigh.
- Adductor Magnus: This large muscle has both adductor and hamstring components, originating from the ischial tuberosity and inserting into the linea aspera and adductor tubercle.
- Gracilis: A long, thin muscle that originates from the pubis and inserts into the upper part of the tibia, aiding in hip adduction.

Knee Muscles

The knee joint is primarily stabilized and moved by the muscles of the thigh and the lower leg. However, it is essential to understand the role of additional knee muscles.

Muscles Involved in Knee Movement

- Quadriceps Femoris: As previously mentioned, this group is the primary extensor of the knee.
- Hamstrings: Responsible for flexing the knee, as discussed in the previous section.
- Popliteus: A small muscle located at the back of the knee, it functions to unlock the knee by initiating flexion from a fully extended position.
- Gastrocnemius: While primarily a calf muscle, it crosses the knee joint and assists in knee flexion.

Leg and Foot Muscles

The muscles in the leg and foot are crucial for locomotion, stability, and balance. This section covers the muscle compartments of the leg.

Anterior Compartment Muscles of the Leg

The anterior compartment is primarily responsible for dorsiflexion of the foot.

- Tibialis Anterior: This muscle originates from the lateral condyle of the tibia and the interosseous membrane, inserting into the medial cuneiform and the first metatarsal. It dorsiflexes and inverts the foot.
- Extensor Hallucis Longus: It extends the big toe and aids in dorsiflexion.
- Extensor Digitorum Longus: This muscle extends the lateral four toes and dorsiflexes the foot.
- Fibularis Tertius: An extension of the extensor digitorum longus, it aids in dorsiflexion and eversion of the foot.

Lateral Compartment Muscles

The lateral compartment is responsible for foot eversion.

- Fibularis Longus: This muscle originates from the head and upper two-thirds of the fibula and inserts into the base of the first metatarsal and medial

cuneiform.

- **Fibularis Brevis:** It originates from the lower two-thirds of the fibula and inserts into the base of the fifth metatarsal, assisting in eversion and plantarflexion.

Posterior Compartment Muscles

The posterior compartment is divided into superficial and deep groups, primarily responsible for plantarflexion.

- **Superficial Group:**

- **Gastrocnemius:** This muscle has two heads and is the main muscle for plantarflexion.

- **Soleus:** Located beneath the gastrocnemius, it also contributes significantly to plantarflexion.

- **Plantaris:** A small muscle that assists in knee flexion and plantarflexion.

- **Deep Group:**

- **Tibialis Posterior:** It plays a key role in foot inversion and supports the arch.

- **Flexor Hallucis Longus:** This muscle flexes the big toe and assists in plantarflexion.

- **Flexor Digitorum Longus:** It flexes the lateral four toes and aids in plantarflexion.

Functional Significance of Lower Limb Muscles

Understanding the anatomy and function of lower limb muscles is pivotal for several reasons:

1. **Movement:** These muscles enable a wide range of movements vital for daily activities, sports, and overall mobility.

2. **Stability:** Muscles provide necessary stability to the knee and ankle joints, preventing injuries and improving posture.

3. **Injury Prevention:** Knowledge of muscle function aids in designing rehabilitation programs and injury prevention strategies.

4. **Biomechanics:** Understanding muscle interactions helps in assessing gait and movement patterns, essential in fields such as physical therapy and sports medicine.

Conclusion

The anatomy of lower limb muscles is a multifaceted subject that encompasses various muscle groups with distinct functions. From the hip to the foot, each muscle plays a critical role in facilitating movement, stability, and overall

functionality of the lower limb. A thorough understanding of these muscles is essential for healthcare professionals, athletes, and anyone interested in human movement, as it provides valuable insights into how we move and how to maintain the health of our lower extremities. Whether for rehabilitation, performance enhancement, or general knowledge, the study of lower limb muscles remains an integral aspect of anatomy and physiology.

Frequently Asked Questions

What are the primary muscle groups in the lower limb?

The primary muscle groups in the lower limb include the quadriceps, hamstrings, gluteal muscles, calf muscles (gastrocnemius and soleus), and the muscles of the foot.

How do the hamstring muscles contribute to leg movement?

The hamstring muscles, located at the back of the thigh, are primarily responsible for knee flexion and hip extension, playing a crucial role in activities like running and jumping.

What is the role of the quadriceps muscle?

The quadriceps muscle group, located at the front of the thigh, is primarily responsible for knee extension and is essential for activities such as walking, running, and squatting.

Can you explain the function of the gluteal muscles?

The gluteal muscles, including the gluteus maximus, medius, and minimus, are pivotal for hip movement, stabilization of the pelvis, and are heavily involved in activities such as climbing and sprinting.

What muscles make up the calf, and what are their functions?

The calf is primarily made up of the gastrocnemius and soleus muscles, which work together to facilitate plantarflexion of the foot at the ankle joint, essential for walking, running, and jumping.

How do the intrinsic muscles of the foot contribute to movement?

The intrinsic muscles of the foot, located within the foot itself, help with fine motor movements, support the arches, and aid in maintaining balance during activities such as walking and running.

What is the significance of the iliopsoas muscle in lower limb anatomy?

The iliopsoas muscle, composed of the psoas major and iliacus, is crucial for hip flexion and plays an important role in stabilizing the pelvis during movement.

Find other PDF article:

<https://soc.up.edu.ph/17-scan/Book?dataid=pjV65-8765&title=denis-waitley-the-psychology-of-winnipeg.pdf>

Anatomy Of Lower Limb Muscles

1.68 - 52pojie.cn

Apr 24, 2022 · 1.68 - 52pojie.cn

2020 - 52pojie.cn

Mar 24, 2020 · 2020 - 52pojie.cn

human anatomy atlas - 52pojie.cn

Apr 14, 2020 · human anatomy atlas

52pojie.cn

Jun 2, 2021 · 52pojie.cn

body Human Anatomy Atlas - 52pojie.cn

Nov 10, 2018 · visible body Human Anatomy Atlas

1.68 - 52pojie.cn

Apr 24, 2022 · 1.68 - 52pojie.cn

2020 - 52pojie.cn

Mar 24, 2020 · 2020 - 52pojie.cn

human anatomy atlas - 52pojie.cn

Apr 14, 2020 · human anatomy atlas

52pojie.cn

Jun 2, 2021 · 52pojie.cn

body Human Anatomy Atlas - 52pojie.cn

Nov 10, 2018 · visible body Human Anatomy Atlas

Explore the anatomy of lower limb muscles

[Back to Home](#)