# Anatomy Of Sheep Brain



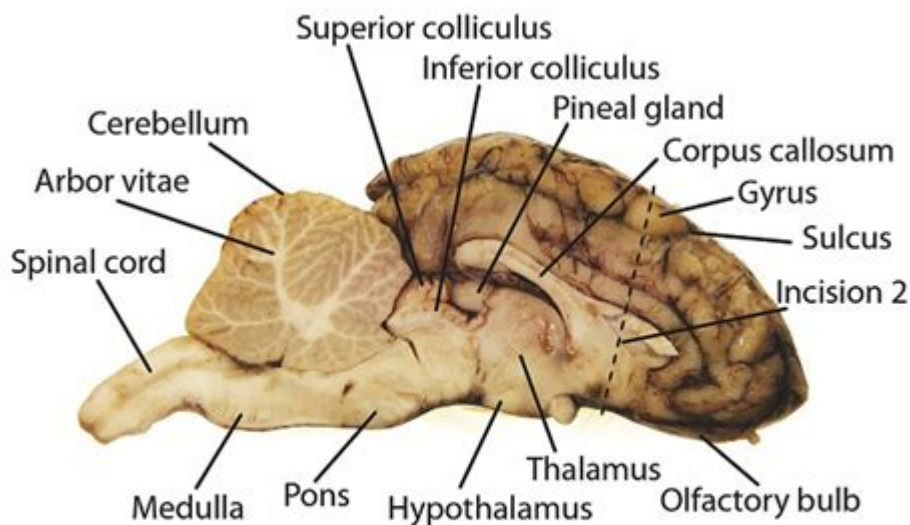

## Anatomy of Sheep Brain

The anatomy of the sheep brain provides a fascinating insight into the complexities of the nervous system and its evolution across different species. As a member of the mammalian class, the sheep brain shares many similarities with the human brain, making it an excellent model for understanding fundamental neurological structures and functions. In this article, we will explore the various regions and components of the sheep brain, their functions, and how they compare to the human brain.

## Overview of the Sheep Brain

The sheep brain is a compact organ that weighs approximately 140 to 160 grams and has a distinct structure that allows for efficient processing of sensory information, motor coordination, and higher cognitive functions. It is protected by the skull and surrounded by cerebrospinal fluid (CSF), which provides cushioning and support.

## Basic Structure

The sheep brain can be divided into several major regions:

1. Cerebrum: The largest part of the brain, responsible for higher cognitive functions, sensory perception, and voluntary motor activity.
2. Cerebellum: Located at the back of the brain, it plays a crucial role in

balance, coordination, and motor learning.

3. Brainstem: Connecting the brain to the spinal cord, it regulates vital functions such as heart rate, breathing, and consciousness.

4. Limbic System: Involved in emotions, memory, and motivation, this system includes structures such as the hippocampus and amygdala.

## Detailed Anatomy

To understand the specific functions of different brain areas, we will delve deeper into the anatomy of the sheep brain.

### Cerebrum

The cerebrum is divided into two hemispheres, each containing four lobes:

- Frontal Lobe: Associated with reasoning, planning, problem-solving, and motor control. It is also involved in impulse control and emotional regulation.
- Parietal Lobe: Responsible for sensory perception and integration, this lobe processes information related to touch, temperature, and pain.
- Temporal Lobe: Important for auditory processing and memory, the temporal lobe also plays a role in the formation of long-term memories.
- Occipital Lobe: The visual processing center of the brain, it interprets visual stimuli and contributes to visual recognition.

The outer layer of the cerebrum is known as the cerebral cortex, which is composed of gray matter containing neuronal cell bodies. Beneath the cortex lies white matter, consisting of myelinated axons that facilitate communication between different brain regions.

### Cerebellum

The cerebellum, often referred to as the "little brain," is located under the occipital lobe. It is composed of two hemispheres and a central vermis. The cerebellum is essential for:

- Coordination of Movement: Integrating sensory input to fine-tune motor activity.
- Balance: Maintaining posture and equilibrium during movement.
- Motor Learning: Involved in the acquisition of new motor skills.

The surface of the cerebellum is covered with folds called folia, which increase its surface area and enhance its processing capabilities.

# Brainstem

The brainstem consists of three main parts:

1. Midbrain: Responsible for processing visual and auditory information, it plays a role in reflexive movements and the regulation of arousal.
2. Pons: Acting as a bridge between different parts of the brain, it is involved in regulating sleep and respiration.
3. Medulla Oblongata: This crucial structure controls autonomic functions such as heart rate, blood pressure, and digestion.

The brainstem is vital for survival, as it houses centers that regulate essential life functions.

# Limbic System

The limbic system is a complex network of structures located beneath the cerebral cortex. Key components include:

- Hippocampus: Critical for memory formation and spatial navigation.
- Amygdala: Plays a central role in processing emotions, particularly fear and pleasure.
- Cingulate Gyrus: Involved in emotional regulation and pain perception.

The limbic system is often associated with the emotional aspects of behavior as well as the formation and retrieval of memories.

# Blood Supply and Protection

Understanding the blood supply to the sheep brain is essential for comprehending its functionality. The brain receives blood through a network of arteries, primarily the carotid arteries and the vertebral arteries. This rich vascular supply ensures that the brain receives adequate oxygen and nutrients necessary for its complex activities.

# Protection of the Brain

The sheep brain is well-protected by several layers:

1. Skull: The bony structure providing physical protection.
2. Meninges: Three layers of protective tissue (dura mater, arachnoid mater, and pia mater) that encase the brain.
3. Cerebrospinal Fluid (CSF): Acts as a cushion, absorbing shocks and providing a stable environment for the brain.

# Comparative Anatomy: Sheep Brain vs. Human Brain

The sheep brain and human brain exhibit several similarities and differences. While both brains share fundamental structures, the size and complexity vary significantly.

## Similarities

- Both brains have a similar overall organization, including the cerebrum, cerebellum, and brainstem.
- The major lobes (frontal, parietal, temporal, and occipital) are present in both species.
- Basic functions such as sensory processing, motor control, and emotional regulation are conserved.

## Differences

- Size: The human brain is significantly larger, averaging around 1,300 to 1,400 grams compared to the sheep's 140 to 160 grams.
- Cortex Complexity: The human cerebral cortex is more folded (gyrification), allowing for a greater surface area and more advanced cognitive functions.
- Limbic System Development: The human limbic system is more developed, facilitating complex emotional and social behaviors.

## Conclusion

The anatomy of the sheep brain serves as an invaluable resource for understanding the fundamental principles of neuroscience. Its structural similarities to the human brain make it an ideal model for studying brain functions, behaviors, and the effects of various neurological disorders. By examining the sheep brain's anatomy, researchers can gain insights that may lead to advancements in medical science and our understanding of the brain's intricate workings. Whether through anatomical studies, physiological experiments, or behavioral observations, the sheep brain continues to be a critical asset in the field of neuroscience.

## Frequently Asked Questions

## **What are the main parts of the sheep brain?**

The main parts of the sheep brain include the cerebrum, cerebellum, brainstem, and spinal cord.

## **How does the structure of a sheep brain compare to a human brain?**

The sheep brain is smaller than the human brain and has a more pronounced olfactory bulb, which reflects its reliance on smell.

## **What is the function of the cerebellum in the sheep brain?**

The cerebellum is responsible for coordination, balance, and fine motor control in sheep.

## **What role does the brainstem play in the sheep brain?**

The brainstem controls vital functions such as heart rate, breathing, and reflexes in sheep.

## **Can you describe the olfactory bulbs in the sheep brain?**

The olfactory bulbs are large in sheep brains, indicating their strong sense of smell and importance in their behavior.

## **Why is studying the sheep brain important for neuroscience?**

Studying the sheep brain provides insights into mammalian brain structure and function, aiding in comparative neuroscience research.

## **What is the significance of the corpus callosum in the sheep brain?**

The corpus callosum connects the left and right hemispheres of the brain, facilitating communication between them.

## **How is the sheep brain used in educational settings?**

The sheep brain is commonly used in dissection labs for students to learn about mammalian brain anatomy and function.

Find other PDF article:

[https://soc.up.edu.ph/47-print/files?dataid=VqA14-1043&title=pokemon-black-2-walkthrough-guide.](https://soc.up.edu.ph/47-print/files?dataid=VqA14-1043&title=pokemon-black-2-walkthrough-guide)

## [Anatomy Of Sheep Brain](#)

[1.68MB](#) - [52pojie.cn](#)

Apr 24, 2022 · [https://pan ...](#)

[2020](#) - [52pojie.cn](#)

Mar 24, 2020 · [2020](#) app [v2020.0.73](#) [802M](#) [4.X](#) [hr] [2020](#) ...

[human anatomy atlas](#) - [...](#)

Apr 14, 2020 · [human anatomy atlas](#) [...](#)

[52pojie.cn](#)

Jun 2, 2021 · [...](#) [...](#) [...](#)

[body Human Anatomy Atlas](#) - [...](#)

Nov 10, 2018 · visible body Human Anatomy Atlas [3D](#) [app](#) ...

[Organon Anatomy](#) - [...](#)

Jul 25, 2019 · [3D](#) [https://www.52 ...](#)

[Complete Anatomy windows](#) - [52pojie.cn](#)

Apr 2, 2021 · [Complete Anatomy windows](#) [...](#) [1 2 / 2](#) [...](#)

[Android](#) - [52pojie.cn](#)

Mar 21, 2016 · [PC](#) [iPhone](#) [...](#)

[1.68MB](#) - [52pojie.cn](#)

Apr 24, 2022 · [https://pan ...](#)

[2020](#) - [52pojie.cn](#)

Mar 24, 2020 · [2020](#) app [v2020.0.73](#) [802M](#) [4.X](#) [hr] [2020](#) ...

[human anatomy atlas](#) - [...](#)

Apr 14, 2020 · [human anatomy atlas](#) [...](#)

[52pojie.cn](#)

Jun 2, 2021 · [...](#) [...](#) [...](#)

[body Human Anatomy Atlas](#) - [...](#)

Nov 10, 2018 · visible body Human Anatomy Atlas [3D](#) [app](#)

Organon Anatomy - 3D ...

Jul 25, 2019 · Organon Anatomy - 3D

... 3D

**Complete Anatomy windows - 52pojie.cn**

Apr 2, 2021 · Complete Anatomy windows [ ] ... » 1 2 / 2

**Android - 52pojie.cn**

Mar 21, 2016 · PC iPhone

Explore the intricate anatomy of the sheep brain

[Back to Home](#)