Anatomy Of Foot And Lower Leg



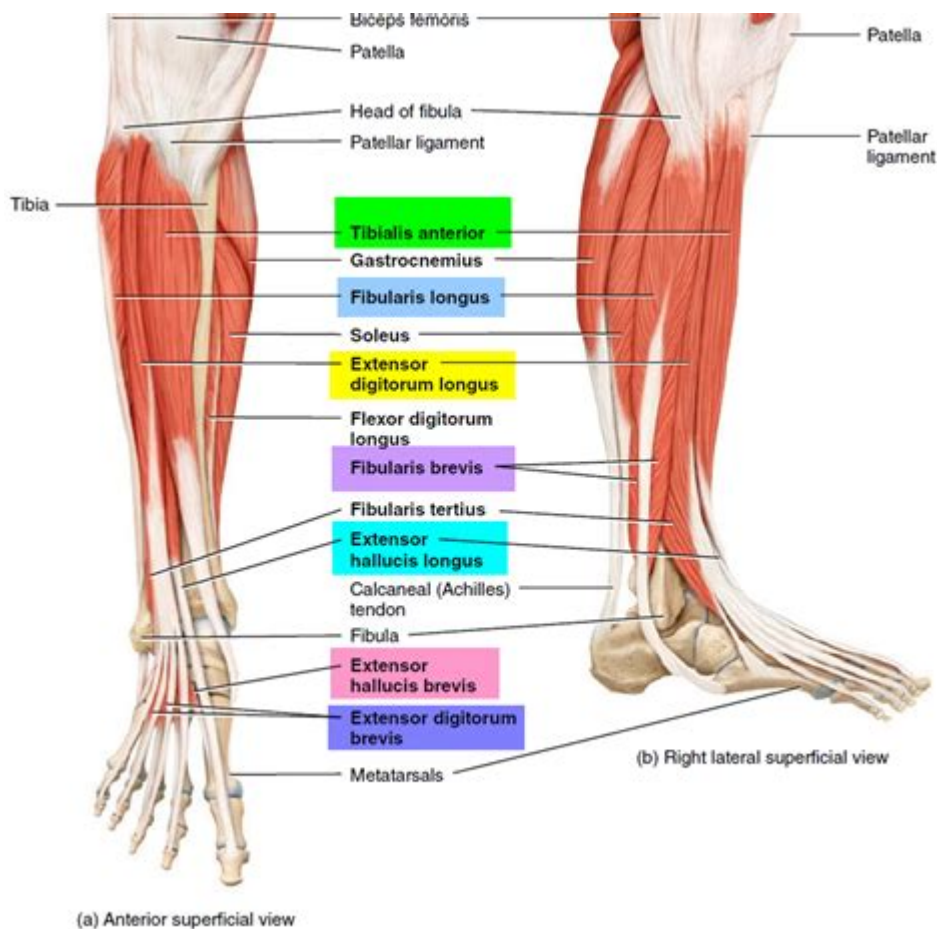

Anatomy of the Foot and Lower Leg is a complex and intricate system that plays a crucial role in our mobility and overall physical health. Understanding the anatomy of the foot and lower leg can provide insights into how these parts of the body work together to support movement, balance, and weight distribution. This article delves into the key components of the foot and lower leg, detailing their structure, function, and significance in human anatomy.

Overview of the Lower Leg

The lower leg consists of two primary bones, the tibia and the fibula, which are essential for stability and movement. The tibia, commonly known as the shinbone, is the larger and stronger of the two, while the fibula runs parallel to the tibia and provides support and balance.

The Tibia

- Location: The tibia is located on the medial (inner) side of the lower leg.

- Function: It bears most of the body's weight and supports the knee and ankle joints.
- Features: The tibia has notable features, including the medial malleolus, which is the bony prominence on the inner ankle.

The Fibula

- Location: The fibula is located on the lateral (outer) side of the lower leg.
- Function: While it is thinner and does not bear significant weight, it provides muscle attachment points and stability to the ankle joint.
- Features: The lateral malleolus is the bony prominence on the outer ankle formed by the distal end of the fibula.

Anatomy of the Foot

The foot consists of 26 bones, 33 joints, and numerous muscles, tendons, and ligaments that work cohesively to allow for a wide range of movements. It can be divided into three main sections: the forefoot, midfoot, and hindfoot.

1. The Forefoot

The forefoot includes the toes and the five metatarsal bones.

- Phalanges: Each toe has three phalanges (except for the big toe, which has two).
- Function: The phalanges help in balance and grip during movement.
- Metatarsals: The five long bones in the midsection of the foot.
- Function: They provide support and bear weight during walking and running.

2. The Midfoot

The midfoot consists of a group of bones that form the arch of the foot.

- Navicular Bone: Located on the medial side of the foot, it connects the hindfoot to the forefoot.
- Cuboid Bone: Found on the lateral side, it connects the foot to the toes.
- Cuneiform Bones: There are three cuneiform bones (medial, intermediate, and lateral) that help form the arch and provide stability.

3. The Hindfoot

The hindfoot is composed of the talus and the calcaneus.

- Talus: The talus sits above the calcaneus and connects to the tibia and fibula at the ankle joint.
- Calcaneus: Commonly known as the heel bone, it is the largest bone in the foot and provides the foundation for the foot's structure.

Muscles of the Foot and Lower Leg

The muscles of the foot and lower leg can be divided into two main groups: extrinsic and intrinsic muscles.

Extrinsic Muscles

These muscles originate from the lower leg and extend into the foot.

- Tibialis Anterior: Located at the front of the lower leg, it helps in dorsiflexion (lifting the foot upwards).
- Gastrocnemius: This calf muscle aids in plantarflexion (pointing the toes) and is crucial for walking, running, and jumping.
- Soleus: Located beneath the gastrocnemius, it also contributes to plantarflexion and stabilizes the ankle.

Intrinsic Muscles

These muscles are located within the foot itself and are responsible for fine motor control.

- Flexor Hallucis Brevis: Helps flex the big toe.
- Abductor Digiti Minimi: Assists in the abduction of the little toe.
- Dorsal Interossei: Aid in spreading the toes apart and help with balance.

Ligaments and Tendons

Ligaments and tendons play a crucial role in the stability and functionality of the foot and lower leg.

Ligaments

Ligaments are connective tissues that connect bones to other bones, providing stability to the joints.

- Deltoid Ligament: Located on the inner side of the ankle, it provides support and stabilizes the joint.
- Lateral Ligaments: Comprising the anterior talofibular, calcaneofibular, and posterior talofibular ligaments, they stabilize the outer ankle.

Tendons

Tendons connect muscles to bones, allowing for movement.

- Achilles Tendon: The largest tendon in the body, it connects the calf muscles to the heel bone and is essential for walking, running, and jumping.
- Tibialis Posterior Tendon: Helps maintain the arch of the foot and assists in inversion (turning the foot inward).

Common Foot and Lower Leg Injuries

Understanding the anatomy of the foot and lower leg can help in identifying and preventing common injuries, which include:

- Ankle Sprains: Resulting from the stretching or tearing of ligaments, often caused by twisting the ankle.
- Achilles Tendinitis: Inflammation of the Achilles tendon due to overuse, common in athletes.
- Plantar Fasciitis: Inflammation of the plantar fascia, causing heel pain, often related to excessive running or standing.
- Stress Fractures: Small cracks in the bones due to repetitive force, commonly seen in the metatarsals.

Maintaining Healthy Feet and Lower Legs

Proper care and attention to the foot and lower leg can prevent injuries and maintain mobility. Here are some tips:

1. Wear Proper Footwear: Choose shoes that provide adequate support and cushioning.
2. Stretch Regularly: Incorporate stretching exercises for the calf and foot muscles to enhance flexibility.
3. Strength Training: Engage in exercises that strengthen the muscles of the foot and lower leg.

4. **Maintain a Healthy Weight:** This can reduce the strain on the feet and lower legs.
5. **Consult a Specialist:** If experiencing persistent pain, consulting a podiatrist or orthopedic specialist is essential.

Conclusion

In summary, the **anatomy of the foot and lower leg** is a remarkable system that supports our weight, allows for movement, and plays a vital role in our overall health. By understanding the various components, including bones, muscles, ligaments, and tendons, individuals can better appreciate the importance of caring for these structures. With proper attention, one can maintain healthy feet and lower legs, contributing to a more active and fulfilling life.

Frequently Asked Questions

What are the main bones of the foot and lower leg?

The main bones of the foot include the tibia, fibula, tarsals (7 bones), metatarsals (5 bones), and phalanges (14 bones).

What is the function of the arch in the foot anatomy?

The arch of the foot helps in weight distribution, shock absorption, and provides stability during walking and running.

What muscles are primarily responsible for foot movement?

The primary muscles responsible for foot movement include the tibialis anterior, gastrocnemius, soleus, and the muscles of the foot such as the flexor and extensor digitorum.

How do the ligaments in the foot contribute to its function?

Ligaments in the foot provide stability and support by connecting bones and maintaining the arch, helping to prevent injuries during movement.

What are common injuries associated with the foot and lower leg?

Common injuries include ankle sprains, fractures (such as to the tibia or

fibula), plantar fasciitis, and Achilles tendonitis.

What role does the Achilles tendon play in foot movement?

The Achilles tendon connects the calf muscles to the heel bone, allowing for powerful movements such as jumping and pushing off the ground.

How does the anatomy of the foot differ between walking and running?

During running, the foot experiences higher impact forces and requires more flexibility and strength in the arch and muscles for propulsion compared to walking.

What is the significance of the plantar fascia in foot health?

The plantar fascia is a thick band of tissue that supports the arch of the foot; its inflammation can lead to conditions like plantar fasciitis, causing heel pain.

Find other PDF article:

<https://soc.up.edu.ph/12-quote/files?dataid=uLo19-3231&title=chapter-14-solids-liquids-and-gases-a-nswer-key.pdf>

Anatomy Of Foot And Lower Leg

1.68 - 52pojie.cn

Apr 24, 2022 · <https://pan ...>

2020 - 52pojie.cn

Mar 24, 2020 · 2020 app v2020.0.73 802M 4.X [hr] 2020 ...

human anatomy atlas - ...

Apr 14, 2020 · human anatomy atlas

- 52pojie.cn

Jun 2, 2021 · [] []

body Human Anatomy Atlas -

Nov 10, 2018 · visible body Human Anatomy Atlas 3D app ...

[Organon Anatomy](#) - [52pojie](#)

Jul 25, 2019 · [Organon Anatomy](#) 3D [https://www.52 ...](#)

[Complete Anatomy windows](#) - [52pojie](#)

Apr 2, 2021 · [Complete Anatomy windows](#) [] ... » 1 2 / 2 []

Android - [52pojie](#)

Mar 21, 2016 · [Android](#) PC iPhone

[1.68](#) - [52pojie](#)

Apr 24, 2022 · [1.68](#) ...

[2020](#) app - [52pojie](#)

Mar 24, 2020 · [2020](#) app v2020.0.73 802M 4.X ...

[human anatomy atlas](#) - ...

Apr 14, 2020 · [human anatomy atlas](#)

[52pojie](#)

Jun 2, 2021 · [] []

[body Human Anatomy Atlas](#) -

Nov 10, 2018 · [visible body Human Anatomy Atlas](#) 3D ...

Explore the intricate anatomy of the foot and lower leg. Understand their structures and functions to enhance your knowledge. Learn more about this essential topic!

[Back to Home](#)