Anatomy Of The Veins In The Arm



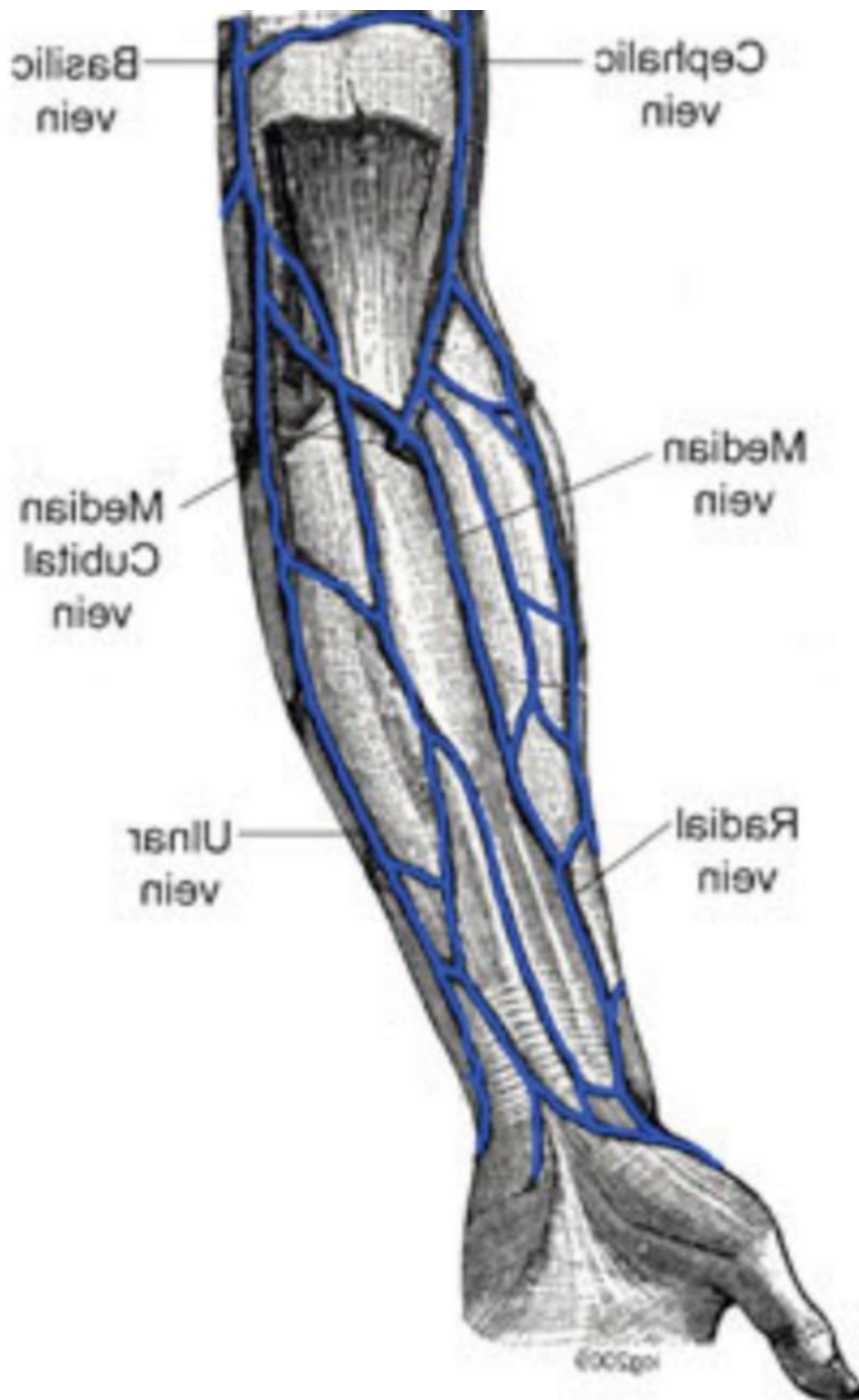

Anatomy of the veins in the arm is a crucial aspect of human physiology, playing a significant role in the circulatory system. The veins in the arm are responsible for returning deoxygenated blood back to the heart after it has delivered oxygen and nutrients to the tissues. This article aims to explore the

anatomy of the veins in the arm, including their structure, function, classification, and clinical significance.

Overview of the Circulatory System

The circulatory system consists of the heart, blood vessels, and blood. It is divided into two primary circuits: the systemic and pulmonary circuits. The systemic circuit delivers oxygen-rich blood to the body's tissues, while the pulmonary circuit carries deoxygenated blood to the lungs for oxygenation. Veins are integral to the systemic circuit, as they return blood from various body parts back to the heart.

Structure of Veins

Veins are a type of blood vessel that carry blood toward the heart. Unlike arteries, which carry oxygenated blood away from the heart, veins generally transport deoxygenated blood. The structure of veins in the arm is distinct and includes several layers:

1. Tunica Intima

The innermost layer of the vein, the tunica intima, is composed of a thin layer of endothelial cells. This layer provides a smooth surface for blood flow, reducing friction and preventing clot formation.

2. Tunica Media

The tunica media is the middle layer, consisting of smooth muscle and elastic fibers. This layer is generally thinner in veins than in arteries, as veins do not need to withstand high pressure. The

smooth muscle in this layer allows veins to constrict and regulate blood flow.

3. Tunica Externa (Adventitia)

The outer layer, or tunica externa, is made up of connective tissue that provides structural support and elasticity to the vein. This layer contains larger blood vessels (vasa vasorum) that supply the walls of larger veins.

Types of Veins in the Arm

The veins in the arm can be categorized into two main types: superficial veins and deep veins. Each type has distinct characteristics and functions.

1. Superficial Veins

Superficial veins are located just beneath the skin's surface and are often visible. They play a key role in thermoregulation and are responsible for draining blood from the skin and subcutaneous tissues.

Key superficial veins in the arm include:

- Cephalic Vein: This vein runs along the lateral (outer) side of the arm and is often used for venipuncture.
- Basilic Vein: Located on the medial (inner) side of the arm, this vein is larger than the cephalic vein and can also be used for blood draws.
- Median Cubital Vein: This vein is situated in the antecubital fossa (the crease of the elbow) and serves as a common site for venipuncture due to its accessibility.

2. Deep Veins

Deep veins are located deeper within the arm, accompanying arteries and generally having the same names as the arteries they accompany. Deep veins are critical for returning blood to the heart under higher pressure. The primary deep veins in the arm include:

- Brachial Veins: These veins run alongside the brachial artery and are formed by the merging of smaller veins in the arm.
- Radial Vein: This vein runs along the radius bone on the lateral side of the forearm.
- Ulnar Vein: Located alongside the ulna bone on the medial side of the forearm, this vein drains blood from the ulnar aspect of the hand and forearm.

Venous Valves

Veins, particularly those in the legs and arms, contain one-way valves that prevent the backflow of blood. These valves are essential for maintaining proper blood circulation, especially in the extremities where blood must travel against gravity. The presence of valves in veins aids in the following:

- Promoting Unidirectional Blood Flow: Valves ensure that blood flows toward the heart and not back down the vein.
- Assisting with Venous Return: Muscle contractions during movement compress the veins, and the valves prevent blood from flowing backward.
- Reducing Venous Pressure: By preventing backflow, valves help maintain lower pressure in the venous system compared to the arterial system.

Blood Flow through the Arm Veins

The process of blood flow through the veins of the arm is essential for ensuring that deoxygenated

blood returns to the heart efficiently. The flow typically follows this pathway:

1. Capillary Exchange: Blood loses oxygen and nutrients in the capillaries.
2. Formation of Venous Blood: Deoxygenated blood enters the venules, which merge to form larger veins.
3. Superficial to Deep Veins: Blood from the superficial veins drains into the deep veins.
4. Brachial Veins: The brachial veins collect blood from the forearm and merge to form the axillary vein.
5. Axillary Vein: The axillary vein continues into the subclavian vein as it approaches the thoracic region.
6. Return to the Heart: Blood from the subclavian vein drains into the brachiocephalic vein and ultimately returns to the heart via the superior vena cava.

Clinical Significance

Understanding the anatomy of the veins in the arm is vital for healthcare professionals, especially when it comes to procedures like venipuncture, intravenous therapy, and diagnosing vascular diseases. Some key clinical considerations include:

1. Venipuncture

- Common Sites: The median cubital vein is the most commonly used site for blood draws due to its size and accessibility.
- Complications: Improper technique can lead to complications such as hematoma, phlebitis, or infection.

2. Varicose Veins

- Description: Varicose veins occur when veins become enlarged, twisted, and overfilled with blood, often due to valve incompetence.
- Symptoms: Symptoms may include pain, swelling, and a feeling of heaviness in the legs and arms.

3. Deep Vein Thrombosis (DVT)

- Definition: DVT is a condition where a blood clot forms in a deep vein, usually in the legs, but can occur in the arms.
- Risks: Risks include prolonged immobility, certain medical conditions, and even genetic predisposition.

Conclusion

The anatomy of the veins in the arm is a complex yet fascinating aspect of human physiology. From the superficial and deep veins to the valvular system that ensures proper blood flow, understanding this anatomy is crucial for medical practice and patient care. As we advance in medical science, continued research into venous diseases and treatments will further enhance our understanding of circulatory health. The veins in the arm may seem simple, but their role in overall cardiovascular health and their implications in various medical conditions cannot be overstated.

Frequently Asked Questions

What are the main veins in the arm?

The main veins in the arm include the cephalic vein, basilic vein, and brachial veins, which are further divided into radial and ulnar veins.

What is the function of the veins in the arm?

The primary function of the veins in the arm is to return deoxygenated blood from the hand and forearm back to the heart.

How do the superficial and deep veins in the arm differ?

Superficial veins, such as the cephalic and basilic veins, are located closer to the skin and are more visible, while deep veins, like the brachial veins, are situated deeper within the arm and accompany arteries.

What role do valves play in the veins of the arm?

Valves in the veins of the arm prevent the backflow of blood, ensuring that it moves toward the heart, especially against gravity.

What is the significance of the median cubital vein?

The median cubital vein is significant as it is commonly used for venipuncture due to its superficial location and accessibility, making it ideal for blood draws.

Can vein anatomy vary between individuals?

Yes, the anatomy of veins in the arm can vary significantly between individuals, including variations in size, location, and the presence of additional veins.

What conditions can affect the veins in the arm?

Conditions such as thrombophlebitis, varicose veins, and deep vein thrombosis can affect the veins in the arm, leading to pain, swelling, and other complications.

Find other PDF article:

<https://soc.up.edu.ph/19-theme/files?docid=Hwe32-4701&title=emblems-of-the-holy-spirit.pdf>

[Anatomy Of The Veins In The Arm](#)

[1.68MB - 52pojie.cn](#)

Apr 24, 2022 · [https://pan ...](#)

2020 anatomy app - 52pojie.cn

Mar 24, 2020 · 2020 anatomy app v2020.0.73 802M 4.X [hr] 2020 ...

[human anatomy atlas - 52pojie.cn](#)

Apr 14, 2020 · human anatomy atlas ...

[52pojie.cn](#)

Jun 2, 2021 · [] [] []

body Human Anatomy Atlas - 52pojie.cn

Nov 10, 2018 · visible body Human Anatomy Atlas 3D app ...

[Organon Anatomy - 52pojie.cn](#)

Jul 25, 2019 · 3D ...

[Complete Anatomy windows - 52pojie.cn](#)

Apr 2, 2021 · Complete Anatomy windows [] ... » 1 2 / 2 []

[Android - 52pojie.cn](#)

Mar 21, 2016 · PC iPhone ...

[1.68MB - 52pojie.cn](#)

Apr 24, 2022 · [https://pan ...](#)

2020 anatomy app - 52pojie.cn

Mar 24, 2020 · 2020 anatomy app v2020.0.73 802M 4.X [hr] 2020 ...

[human anatomy atlas - 52pojie.cn](#)

Apr 14, 2020 · human anatomy atlas ...

[52pojie.cn](#)

Jun 2, 2021 · [] [] []

body Human Anatomy Atlas - 52pojie.cn

Nov 10, 2018 · visible body Human Anatomy Atlas 3D app
...

□□□□□*Organon Anatomy*□ □□□□□ - □□□□

Jul 25, 2019 · 3D <https://www.52 ...>

Complete Anatomy windows - - 52pojie.cn

Apr 2, 2021 · Complete Anatomy windows [] [] ... » 1 2 / 2 [] []

Android - 面试题 - 52pojie.cn

Mar 21, 2016 · PCiPhone

Explore the anatomy of the veins in the arm

[Back to Home](#)