Anatomy Of The Lower Limb



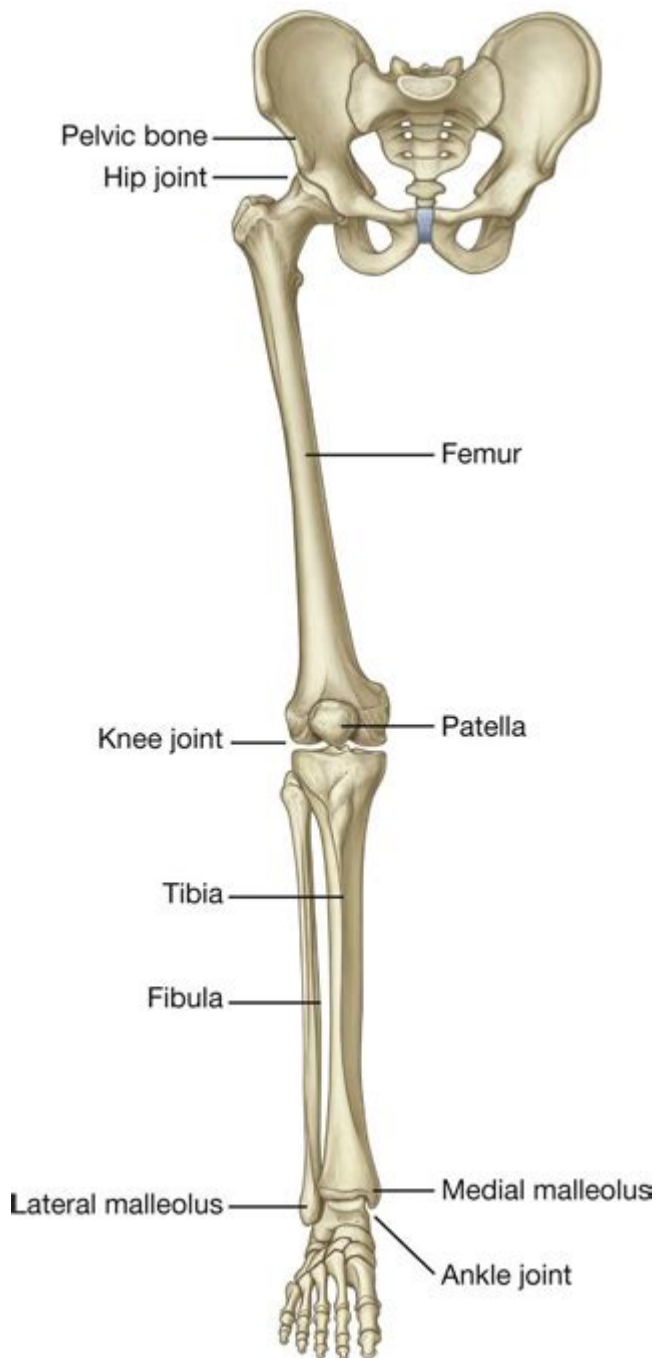

Anatomy of the lower limb is a complex and fascinating subject that encompasses the intricate structures and functions of the leg, ankle, and foot. Understanding the anatomy of the lower limb is crucial for various fields, including medicine, physiotherapy, sports science, and orthopedics. The lower limb is responsible for supporting the weight of the body, facilitating locomotion, and maintaining balance. In this article, we will explore the various components of the lower limb, including bones, muscles, joints, blood vessels, and nerves.

1. Overview of the Lower Limb Anatomy

The lower limb consists of several key components:

- **Bones:** The lower limb is comprised of the femur, patella, tibia, fibula, tarsal bones, metatarsal bones, and phalanges.
- **Muscles:** Numerous muscles are responsible for movement, stability, and support.
- **Joints:** Joints allow for the mobility and flexibility of the lower limb.
- **Blood Vessels:** Arteries and veins supply blood to and from the lower limb.
- **Nerves:** A complex network of nerves provides sensory and motor functions.

2. Bones of the Lower Limb

The bones of the lower limb can be categorized into three main regions: the thigh, the leg, and the foot.

2.1 Thigh

- **Femur:** The longest and strongest bone in the body, the femur connects the hip to the knee. It plays a critical role in supporting the weight of the body during standing and walking. Key features include:
 - **Head:** The rounded upper end that articulates with the acetabulum of the pelvis.
 - **Neck:** The region just below the head, susceptible to fractures.
 - **Greater and Lesser Trochanters:** Bony prominences for muscle attachment.
- **Patella:** Also known as the kneecap, the patella is a small, triangular bone that protects the knee joint and improves the leverage of the quadriceps muscle.

2.2 Leg

- **Tibia:** The larger of the two bones in the lower leg, the tibia bears most of the body's weight. It has:
 - **Medial and lateral condyles:** Articulate with the femur at the knee joint.
 - **Tibial tuberosity:** A prominent bump for patellar ligament attachment.
- **Fibula:** The smaller bone located alongside the tibia, the fibula provides lateral stability to the ankle and serves as a site for muscle attachment. Key aspects include:
 - **Head:** The proximal end that articulates with the tibia.
 - **Lateral malleolus:** The bony prominence on the outer ankle.

2.3 Foot

The foot consists of 26 bones, divided into three groups:

- Tarsal Bones: There are seven tarsal bones that form the ankle and heel:
- Talus: The bone that articulates with the tibia and fibula.
- Calcaneus: The heel bone.
- Navicular, cuboid, and three cuneiform bones: These bones help form the arch of the foot.
- Metatarsal Bones: Five metatarsal bones are located in the middle of the foot, playing a vital role in walking and balance.
- Phalanges: The toes consist of 14 phalanges (three for each toe and two for the big toe) that provide flexibility and dexterity.

3. Muscles of the Lower Limb

The muscles of the lower limb are categorized based on their location and function:

3.1 Muscles of the Thigh

- Quadriceps Femoris: A group of four muscles located at the front of the thigh, responsible for extending the knee.
- Hamstrings: Located at the back of the thigh, the hamstrings are responsible for flexing the knee and extending the hip.
- Adductors: These muscles are responsible for bringing the thigh toward the midline of the body.

3.2 Muscles of the Leg

- Gastrocnemius: The largest muscle in the calf, responsible for plantar flexion of the foot and flexion of the knee.
- Soleus: Located beneath the gastrocnemius, it also aids in plantar flexion.
- Tibialis Anterior: Responsible for dorsiflexion (lifting the foot) and inversion of the foot.

3.3 Muscles of the Foot

- Intrinsic Muscles: These small muscles are located within the foot and help with fine motor movements and maintaining the arches of the foot.

4. Joints of the Lower Limb

The lower limb contains several important joints that allow for movement:

4.1 Hip Joint

- A ball-and-socket joint formed by the acetabulum of the pelvis and the head of the femur, allowing for a wide range of motion.

4.2 Knee Joint

- A hinge joint formed between the femur, tibia, and patella, allowing for flexion and extension of the leg.

4.3 Ankle Joint

- A hinge joint formed by the tibia, fibula, and talus, enabling dorsiflexion and plantar flexion of the foot.

4.4 Intertarsal and Metatarsophalangeal Joints

- These joints allow for movement between the tarsal bones and between the metatarsals and phalanges, contributing to the flexibility of the foot.

5. Blood Supply of the Lower Limb

The blood supply to the lower limb is primarily provided by the femoral artery, which branches off into several key arteries:

- Popliteal Artery: The continuation of the femoral artery behind the knee, branching into the anterior and posterior tibial arteries.
- Anterior Tibial Artery: Supplies blood to the anterior compartment of the leg and foot.
- Posterior Tibial Artery: Supplies blood to the posterior compartment of the leg and plantar surface of the foot.

Veins accompany these arteries and are responsible for returning deoxygenated blood to the heart.

6. Nerve Supply of the Lower Limb

The lower limb is innervated by several key nerves:

- Femoral Nerve: Supplies the anterior compartment of the thigh.
- Sciatic Nerve: The largest nerve in the body, it branches into the tibial and common peroneal (fibular) nerves, supplying the posterior and lateral compartments of the leg, respectively.
- Saphenous Nerve: A branch of the femoral nerve, it provides sensory innervation to the skin of the medial leg and foot.

7. Functional Importance of the Lower Limb Anatomy

Understanding the anatomy of the lower limb is essential for several reasons:

- Locomotion: The lower limb is crucial for walking, running, and jumping, as it provides the necessary support and propulsion.
- Balance and Stability: The intricate structure of the foot and ankle allows for stability on various surfaces and during movement.
- Injury Prevention and Rehabilitation: Knowledge of the anatomical structures aids in diagnosing and treating injuries, such as fractures, sprains, and strains.

8. Conclusion

The anatomy of the lower limb is a remarkable composition of bones, muscles, joints, blood vessels, and nerves that work in harmony to enable movement and support the body. A thorough understanding of this complex structure is essential for healthcare professionals, athletes, and anyone interested in human anatomy. Awareness of the anatomy of the lower limb not only enhances our appreciation of the body's capabilities but also serves as a foundation for improving physical performance and preventing injuries.

Frequently Asked Questions

What are the main bones that constitute the lower limb?

The main bones of the lower limb include the femur, patella, tibia, fibula, tarsals, metatarsals, and phalanges.

What is the function of the patella in the lower limb anatomy?

The patella, or kneecap, serves to protect the knee joint and improves the leverage of the quadriceps muscle during knee extension.

How do the muscles of the lower limb contribute to locomotion?

The muscles of the lower limb, such as the quadriceps, hamstrings, and calf muscles, play crucial roles in activities like walking, running, jumping, and maintaining balance.

What are the major arteries supplying blood to the lower limb?

The major arteries include the femoral artery, popliteal artery, anterior tibial artery, posterior tibial artery, and fibular artery.

What is the significance of the Achilles tendon in lower limb anatomy?

The Achilles tendon connects the calf muscles to the heel bone, providing the necessary force for walking, running, and jumping, and is essential for proper foot mechanics.

Find other PDF article:

<https://soc.up.edu.ph/51-grid/files?docid=RrX45-3633&title=rolling-stone-magazine-history.pdf>

[Anatomy Of The Lower Limb](#)

1.68 - 52pojie.cn

Apr 24, 2022 · <https://pan ...>

2020 app - 52pojie.cn

Mar 24, 2020 · 2020 app v2020.0.73 802M 4.X [hr] 2020 ...

human anatomy atlas - ...

Apr 14, 2020 · human anatomy atlas

52pojie.cn

Jun 2, 2021 · [] []

visible body Human Anatomy Atlas - 52poj

Nov 10, 2018 · visible body Human Anatomy Atlas 3D app
...

1.68 - 52poj

Apr 24, 2022 · ...

2020 app - 52poj

Mar 24, 2020 · 2020 app v2020.0.73 802M 4.X ...

human anatomy atlas - ...

Apr 14, 2020 · human anatomy atlas ...

- 52poj

Jun 2, 2021 · [] [] ...

visible body Human Anatomy Atlas - 52poj

Nov 10, 2018 · visible body Human Anatomy Atlas 3D ...

Explore the detailed anatomy of the lower limb

[Back to Home](#)