Anatomy Of Ear Images



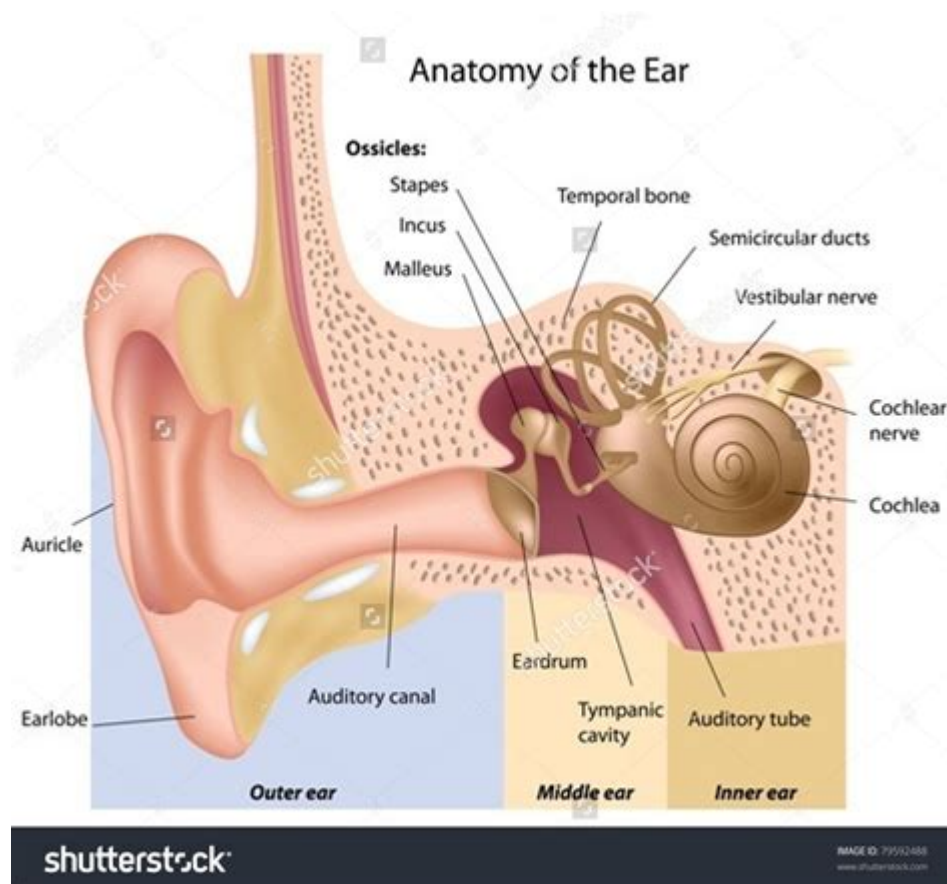

Anatomy of ear images is a fascinating field that merges biology, health science, and technology. The ear is a complex organ responsible for hearing and balance, and understanding its anatomy is crucial for diagnosing and treating various auditory conditions. This article will delve into the intricate structures of the ear, the significance of ear images in medical diagnostics, and the various imaging techniques utilized.

Understanding the Ear's Structure

The ear can be broadly divided into three main parts: the outer ear, middle ear, and inner ear. Each segment plays a distinct role in the process of hearing and balance.

1. Outer Ear

The outer ear consists of two primary structures:

- Pinna (Auricle): The visible part of the ear that helps to collect sound waves and directs them into the ear canal.
- External Auditory Canal: A tube-like structure that channels sound waves from the pinna to the eardrum.

The outer ear is essential for capturing sound waves and funneling them toward the inner structures.

2. Middle Ear

The middle ear is an air-filled cavity that includes:

- Eardrum (Tympanic Membrane): A thin membrane that vibrates in response to sound waves.
- Ossicles: Three tiny bones known as the malleus (hammer), incus (anvil), and stapes (stirrup). These bones amplify sound vibrations and transmit them to the inner ear.
- Eustachian Tube: A canal that connects the middle ear to the back of the throat, helping to equalize air pressure.

The middle ear's role is vital for amplifying sound and protecting the inner ear from loud noises.

3. Inner Ear

The inner ear is a complex structure responsible for both hearing and balance, composed of:

- Cochlea: A spiral-shaped organ that converts sound vibrations into neural signals.
- Vestibular System: Includes the semicircular canals and otolith organs, which are crucial for maintaining balance.

The inner ear converts sound into electrical impulses that the brain interprets as sound, and it provides information about body position and spatial orientation.

The Importance of Ear Images in Medical Diagnostics

Ear images are essential for diagnosing various conditions affecting the auditory system. They provide valuable insights into the anatomy of the ear, helping healthcare professionals identify abnormalities, infections, or structural issues. The primary imaging techniques used to visualize the anatomy of the ear include:

1. Otoscopy

Otoscopy is a direct visualization technique that uses an instrument called an otoscope. This device allows healthcare providers to examine the outer ear and eardrum closely. Key features of otoscopy include:

- Visual Inspection: Enables the detection of earwax buildup, infections, or perforations in the eardrum.
- Real-Time Assessment: Immediate feedback based on visual findings.

Otoscopy is often the first step in evaluating ear-related complaints and is commonly used in primary

care settings.

2. Audiometry

Audiometry is a series of tests used to assess hearing ability. While it does not provide direct images of ear anatomy, it reveals functional information about the auditory system. Different tests include:

- Pure-Tone Audiometry: Measures the faintest tones a person can hear at various frequencies.
- Speech Audiometry: Evaluates the ability to understand speech at different volumes.

Audiometry results can help identify specific types of hearing loss, prompting further imaging studies if necessary.

3. CT and MRI Scans

Computed Tomography (CT) and Magnetic Resonance Imaging (MRI) scans provide detailed images of the ear's anatomy. These techniques are particularly useful for diagnosing complex conditions. Their features include:

- CT Scans: Offer cross-sectional images of the ear, useful for evaluating bone structures and detecting issues like cholesteatoma (abnormal skin growth in the middle ear).
- MRI Scans: Provide detailed images of soft tissues, allowing for assessment of tumors or infections affecting the inner ear and surrounding structures.

Both imaging modalities are invaluable for planning surgical interventions and assessing post-operative outcomes.

Common Conditions Diagnosed with Ear Imaging

There are several conditions that can be diagnosed or evaluated through ear imaging. Some of the most common include:

- **Otitis Media:** Middle ear infections that may require imaging to assess fluid levels or structural damage.
- **Cholesteatoma:** A destructive and expanding growth that can erode surrounding structures; often diagnosed through CT imaging.
- **Tympanic Membrane Perforation:** A hole in the eardrum that can be visualized through otoscopy.
- **Acoustic Neuroma:** A benign tumor on the vestibulocochlear nerve that can affect hearing and balance; diagnosed through MRI.

- **Meniere's Disease:** A disorder causing vertigo and hearing loss that may require imaging to rule out other causes.

The accurate diagnosis of these conditions is critical for effective treatment and management.

Advancements in Ear Imaging Technology

Recent technological advancements have further enhanced the field of ear imaging. Some notable developments include:

1. 3D Imaging Techniques

Three-dimensional imaging allows for a more comprehensive view of ear structures, providing additional spatial information that can aid in diagnosis and surgical planning. This technology helps in visualizing complex anatomical relationships that traditional 2D images may miss.

2. Telemedicine and Remote Otoscopy

Telemedicine has gained prominence, allowing patients to receive ear examinations remotely. Devices equipped with high-definition cameras can capture images of the ear, enabling healthcare providers to assess conditions without a physical office visit. This approach is especially beneficial in rural or underserved areas.

3. Enhanced Imaging Software

Recent advancements in imaging software enable enhanced visualization of ear structures, allowing for better interpretation of CT and MRI scans. These tools can create detailed reconstructions and highlight specific areas of concern, assisting healthcare providers in making more accurate diagnoses.

Conclusion

In summary, the **anatomy of ear images** is a critical component of modern medicine, enhancing our understanding of the ear's complex structure and function. Through various imaging techniques, healthcare professionals can diagnose ear-related conditions effectively, leading to better treatment outcomes. As technology continues to evolve, the future of ear imaging promises even greater precision and accessibility, ultimately improving patient care in otolaryngology. Understanding the anatomy of the ear and the role of imaging in healthcare is essential for anyone interested in the field of audiology and ear health.

Frequently Asked Questions

What are the main parts of the human ear that can be identified in anatomy images?

The main parts of the human ear include the outer ear (auricle and ear canal), middle ear (tympanic membrane, ossicles), and inner ear (cochlea, vestibule, and semicircular canals).

How do anatomy images of the ear help in understanding hearing loss?

Anatomy images can highlight structural abnormalities in the ear, such as damage to the ossicles or abnormalities in the cochlea, which can help diagnose the cause of hearing loss.

What imaging techniques are commonly used to visualize the anatomy of the ear?

Common imaging techniques include MRI (Magnetic Resonance Imaging), CT (Computed Tomography) scans, and otoscopy, which provides detailed views of the ear's anatomy.

What is the significance of labeling parts in ear anatomy images?

Labeling parts in ear anatomy images is crucial for educational purposes, helping students and professionals accurately identify and understand the functions of each component of the ear.

Can anatomy images of the ear assist in surgical planning?

Yes, detailed anatomy images of the ear provide surgeons with important information about the ear's structure, allowing for more precise surgical planning and execution.

What role do anatomy images play in the study of ear diseases?

Anatomy images are essential for studying ear diseases as they allow healthcare professionals to visualize pathological changes, aiding in diagnosis and treatment planning.

Find other PDF article:

<https://soc.up.edu.ph/12-quote/files?ID=NmI55-7070&title=chemical-reaction-engineering-fogler-solution-manual.pdf>

[Anatomy Of Ear Images](#)

1.68 - ...

Apr 24, 2022 · ...

2020 app

Mar 24, 2020 · 2020 app ...

...

Apr 14, 2020 · human anatomy atlas ...

...

Jun 2, 2021 · [] ...

body Huma...

Nov 10, 2018 · visible body Human Anatomy Atlas ...

1.68 - - 52pojie.cn

Apr 24, 2022 · ...

2020 app - - 52pojie.cn

Mar 24, 2020 · 2020 app v2020.0.73 802M 4.X [hr] ...

human anatomy atlas - ...

Apr 14, 2020 · human anatomy atlas ...

52pojie.cn

Jun 2, 2021 · [] ...

body Human Anatomy Atlas -

Nov 10, 2018 · visible body Human Anatomy Atlas 3D ...

Explore the detailed anatomy of ear images to enhance your understanding of ear structure.
Discover how each part functions and its importance. Learn more!

[Back to Home](#)