

# Anatomy Of The Ankle And Foot



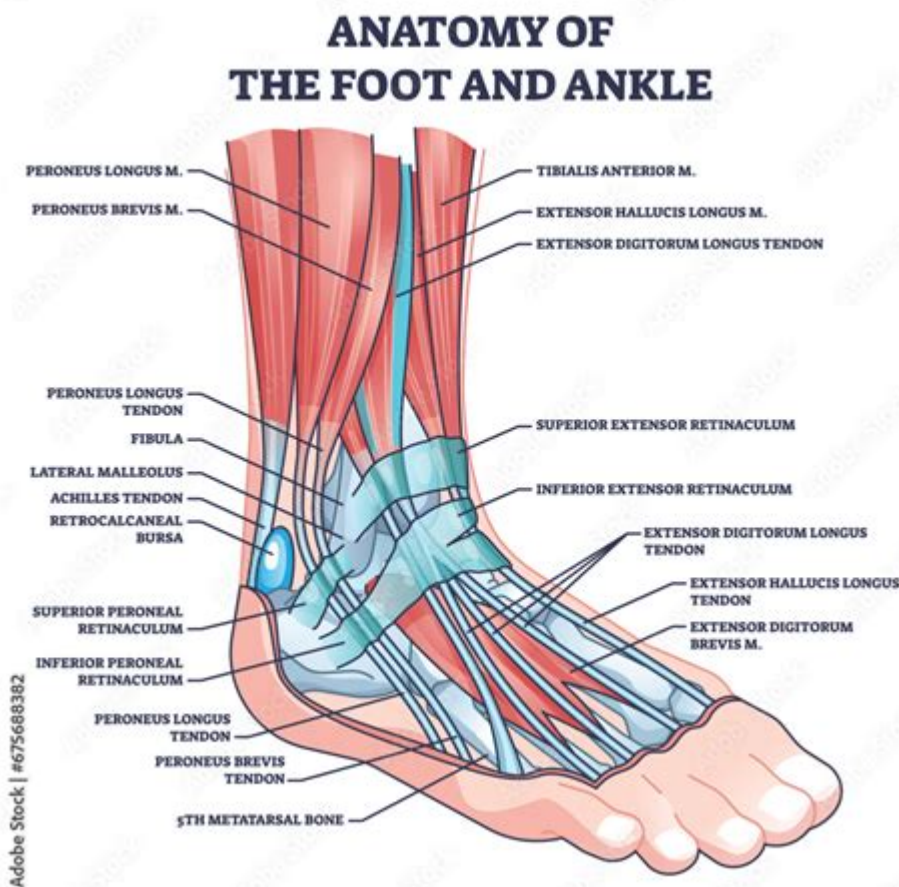

**Anatomy of the ankle and foot** is a complex and intricate system that plays a crucial role in human locomotion, balance, and overall mobility. Understanding the anatomy of the ankle and foot is essential for healthcare professionals, athletes, and anyone interested in maintaining their foot health. This article delves into the structure, function, and common injuries associated with the ankle and foot, providing a comprehensive overview of this vital part of the human body.

## Overview of the Ankle and Foot

The ankle and foot comprise numerous bones, joints, muscles, tendons, and ligaments, all working in harmony to facilitate movement and support the body's weight. The foot can be divided into three main regions: the hindfoot, midfoot, and forefoot. Each of these regions has specific bones and functions that contribute to the overall mechanics of movement.

## Regions of the Foot

1. **Hindfoot:** This region includes the talus and calcaneus bones.
  - **Talus:** This bone connects the foot to the leg and forms the ankle joint.

- Calcaneus: Also known as the heel bone, it is the largest bone in the foot and provides support and stability.

2. Midfoot: This section consists of five tarsal bones, which include:

- Navicular: Positioned between the talus and the cuneiform bones.
- Cuboid: Located on the lateral side of the foot and articulates with the calcaneus.
- Cuneiform bones: Three bones (medial, intermediate, and lateral) that help form the arch of the foot.

3. Forefoot: This area contains the five metatarsal bones and the phalanges.

- Metatarsals: These are the long bones of the foot that connect to the toes.
- Phalanges: Each toe consists of three phalanges (proximal, middle, and distal), except for the big toe, which has two.

## **Joint Anatomy**

The ankle joint, also known as the talocrural joint, is a complex structure that allows for up and down movement of the foot. It is formed by the articulation of the tibia and fibula (the two bones of the lower leg) with the talus.

## **Key Joints in the Ankle and Foot**

1. Ankle Joint (Talocrural Joint):

- Formed by the tibia, fibula, and talus.
- Allows for dorsiflexion (lifting the foot upwards) and plantarflexion (pointing the toes downwards).

2. Subtalar Joint:

- Located below the talus and above the calcaneus.
- Allows for inversion (rolling the foot inward) and eversion (rolling the foot outward).

3. Transverse Tarsal Joint:

- Comprises the talonavicular and calcaneocuboid joints.
- Provides additional mobility to the foot, especially during walking and running.

4. Metatarsophalangeal Joints:

- These joints connect the metatarsals to the proximal phalanges.
- Allow for flexion, extension, and some degree of abduction and adduction of the toes.

5. Interphalangeal Joints:

- Found in the toes, connecting the phalanges.
- Allow for flexion and extension.

## **Muscles and Tendons**

The muscles and tendons in the ankle and foot are essential for movement and stability. They can be categorized into two main groups: extrinsic and

intrinsic muscles.

## **Extrinsic Muscles**

Extrinsic muscles originate in the lower leg and control foot movements through their tendons that cross the ankle. The primary extrinsic muscles include:

1. Anterior Compartment Muscles:

- Tibialis Anterior: Dorsiflexes and inverts the foot.
- Extensor Hallucis Longus: Extends the big toe.
- Extensor Digitorum Longus: Extends the lateral four toes.

2. Lateral Compartment Muscles:

- Peroneus Longus: Evert the foot and assist with plantarflexion.
- Peroneus Brevis: Also evert the foot.

3. Posterior Compartment Muscles:

- Gastrocnemius: Plantarflexes the foot and flexes the knee.
- Soleus: Also plantarflexes the foot, especially when the knee is bent.
- Tibialis Posterior: Inverts the foot and supports the arch.

## **Intrinsic Muscles**

Intrinsic muscles originate and insert within the foot itself. They are responsible for fine motor control and stabilization of the foot. These muscles include:

1. Flexor Digitorum Brevis: Flexes the lateral four toes.
2. Abductor Hallucis: Abducts the big toe.
3. Flexor Hallucis Brevis: Flexes the big toe.
4. Adductor Hallucis: Adducts the big toe.
5. Interossei Muscles: Assist in the abduction and adduction of the toes.

## **Ligaments and Support Structures**

Ligaments in the ankle and foot provide stability and support. They connect bones to other bones and are essential for maintaining joint integrity.

### **Key Ligaments of the Ankle**

1. Lateral Ligaments:

- Anterior Talofibular Ligament (ATFL): Connects the talus to the fibula and is most commonly injured in ankle sprains.
- Calcaneofibular Ligament (CFL): Runs from the fibula to the calcaneus.
- Posterior Talofibular Ligament (PTFL): Connects the talus to the fibula at the back.

2. Medial Ligaments (Deltoid Ligament):

- A strong ligament that provides stability to the medial side of the ankle and prevents excessive eversion.

### 3. Plantar Fascia:

- A thick band of connective tissue that supports the arch of the foot and helps absorb shock during walking and running.

## Common Injuries and Conditions

Due to the complex nature of the ankle and foot, various injuries and conditions can occur. Understanding these can help in prevention and treatment.

### Common Ankle Injuries

#### 1. Ankle Sprains:

- Caused by the overstretching of ligaments, usually due to rolling or twisting the ankle.
- Symptoms include pain, swelling, bruising, and limited mobility.

#### 2. Fractures:

- Breaks in the bones of the ankle or foot, often resulting from trauma or falls.
- Commonly affect the fibula, tibia, and the bones of the midfoot.

#### 3. Achilles Tendonitis:

- Inflammation of the Achilles tendon, often resulting from overuse or improper footwear.
- Symptoms include pain and stiffness in the heel and back of the ankle.

#### 4. Plantar Fasciitis:

- Inflammation of the plantar fascia, leading to heel pain, especially in the morning or after prolonged periods of inactivity.

## Preventive Measures

1. Proper Footwear: Ensure shoes fit well and provide adequate support.
2. Stretching and Strengthening Exercises: Regularly perform exercises to improve flexibility and strength in the ankle and foot.
3. Warm-Up Before Activity: Always warm up before engaging in physical activities to reduce the risk of injury.
4. Avoiding Overuse: Gradually increase the intensity and duration of physical activity to prevent injuries.

## Conclusion

The anatomy of the ankle and foot is a testament to the complexity and functionality of the human body. From the intricate arrangement of bones and joints to the muscles and ligaments that facilitate movement, a deeper understanding of this anatomy can lead to better care, injury prevention, and enhanced athletic performance. Whether one is a healthcare professional or an individual interested in foot health, appreciating the anatomy of the ankle and foot is essential for maintaining mobility and overall quality of life.

## **Frequently Asked Questions**

### **What are the main bones that make up the ankle and foot?**

The main bones of the ankle include the tibia, fibula, and talus. The foot is composed of 26 bones, including the tarsals (7), metatarsals (5), and phalanges (14).

### **What is the role of ligaments in the ankle and foot?**

Ligaments in the ankle and foot provide stability by connecting bones and supporting joints, helping to prevent excessive movement that could lead to injuries.

### **How does the anatomy of the foot contribute to balance?**

The anatomy of the foot, including its arches (medial, lateral, and transverse), helps distribute body weight evenly, providing balance and shock absorption during movement.

### **What are the common injuries associated with the ankle and foot anatomy?**

Common injuries include sprains, fractures, plantar fasciitis, and Achilles tendonitis, often resulting from overuse, trauma, or improper footwear.

### **What muscles are primarily responsible for ankle movement?**

The primary muscles responsible for ankle movement include the gastrocnemius, soleus, tibialis anterior, and peroneal muscles, which control plantarflexion, dorsiflexion, inversion, and eversion.

### **How does the structure of the foot affect walking and running?**

The foot's structure, including its arches and flexibility, allows for effective shock absorption and propulsion, which are essential for efficient walking and running.

### **What is the significance of the plantar fascia in foot anatomy?**

The plantar fascia is a thick band of tissue that runs along the bottom of the foot, providing support to the arches and playing a key role in weight distribution and movement.

Find other PDF article:

<https://soc.up.edu.ph/08-print/files?trackid=GXi45-4940&title=ballet-diet-and-exercise-plan.pdf>

# [Anatomy Of The Ankle And Foot](#)

**1.68 - 52pojie.cn**

Apr 24, 2022 · [https://pan ...](https://pan...)

**2020 - 52pojie.cn**

Mar 24, 2020 · 2020 app v2020.0.73 802M 4.X [hr] 2020 ...

[human anatomy atlas](#) - ...

Apr 14, 2020 · human anatomy atlas ...

**52pojie.cn**

Jun 2, 2021 · [ ] [ ]

[body Human Anatomy Atlas](#) -

Nov 10, 2018 · visible body Human Anatomy Atlas 3D app ...

[Organon Anatomy](#) -

Jul 25, 2019 · 3D [https://www.52 ...](https://www.52...)

**Complete Anatomy windows - 52pojie.cn**

Apr 2, 2021 · Complete Anatomy windows [ ] ... » 1 2 / 2

**Android - 52pojie.cn**

Mar 21, 2016 · PC iPhone

**1.68 - 52pojie.cn**

Apr 24, 2022 · [https://pan ...](https://pan...)

**2020 - 52pojie.cn**

Mar 24, 2020 · 2020 app v2020.0.73 802M 4.X [hr] 2020 ...

[human anatomy atlas](#) - ...

Apr 14, 2020 · human anatomy atlas ...

**52pojie.cn**

Jun 2, 2021 · [ ] [ ]

[body Human Anatomy Atlas](#) -

Nov 10, 2018 · visible body Human Anatomy Atlas 3D app ...

[Organon Anatomy](#) -

Jul 25, 2019 · 3D

...

## Complete Anatomy windows - - 52pojie.cn

Apr 2, 2021 · Complete Anatomy windows [ ] ... » 1 2 / 2

*Android* - - - 52pojie.cn

Mar 21, 2016 · PCiPhone

Explore the intricate anatomy of the ankle and foot

[Back to Home](#)