# Anatomy Of Ureter In Female



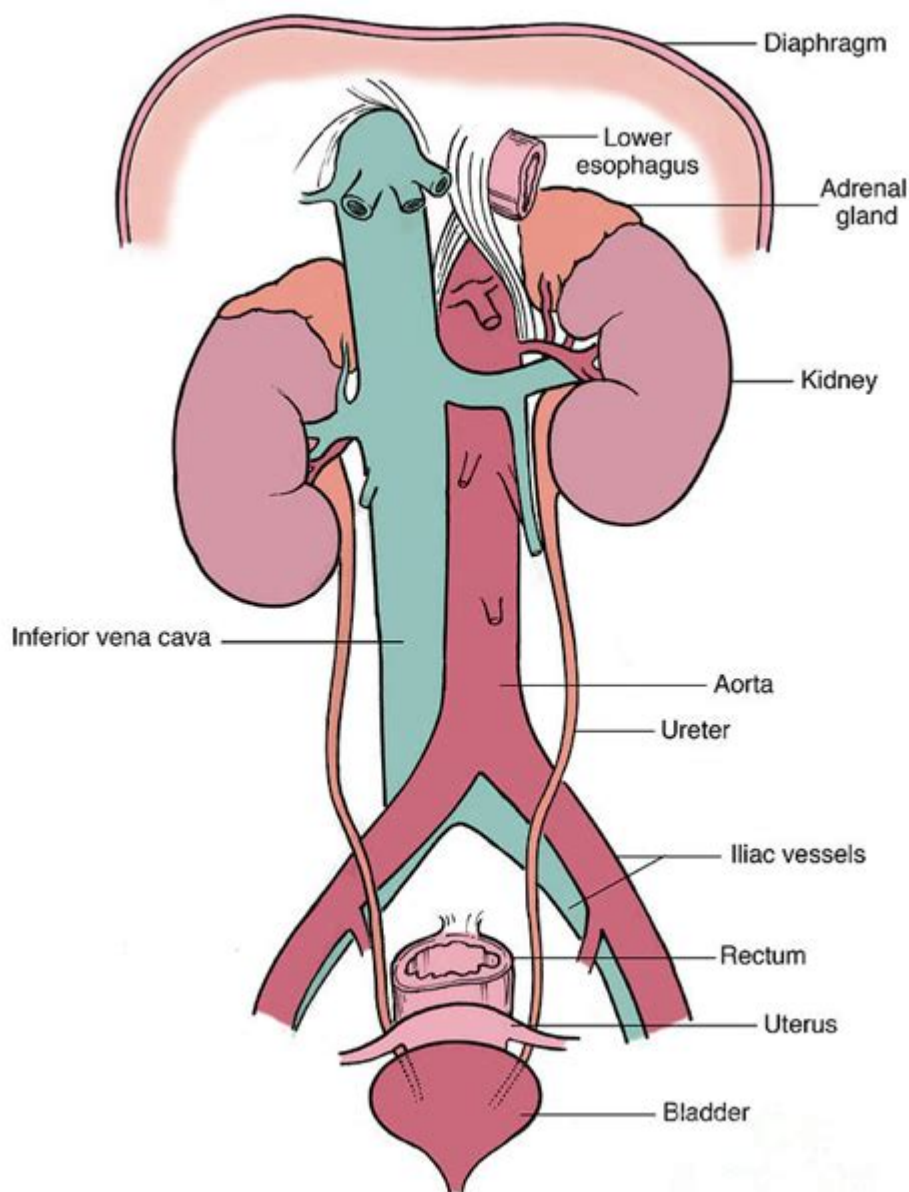

## ANATOMY OF URETER IN FEMALE

THE ANATOMY OF THE URETER IN FEMALES IS A CRUCIAL ASPECT OF THE URINARY SYSTEM AND UNDERSTANDING ITS STRUCTURE, FUNCTION, AND CLINICAL SIGNIFICANCE IS ESSENTIAL FOR BOTH MEDICAL PROFESSIONALS AND STUDENTS. THE URETERS ARE MUSCULAR TUBES THAT TRANSPORT URINE FROM THE KIDNEYS TO THE BLADDER, AND THEIR ANATOMY VARIES SLIGHTLY BETWEEN GENDERS DUE TO THE PRESENCE OF REPRODUCTIVE ORGANS IN FEMALES. THIS ARTICLE WILL DELVE INTO THE DETAILED ANATOMY OF THE URETER IN FEMALES, INCLUDING ITS STRUCTURE, SURROUNDING RELATIONSHIPS, BLOOD SUPPLY, INNERVATION, AND CLINICAL SIGNIFICANCE.

## OVERVIEW OF THE URETER

THE URETER IS A LONG, SLENDER TUBE APPROXIMATELY 25 TO 30 CENTIMETERS IN LENGTH IN ADULTS. IT ORIGINATES FROM THE

RENAL PELVIS OF EACH KIDNEY AND EXTENDS DOWNWARD TO THE BLADDER. THE URETERS ARE COMPOSED OF THREE LAYERS:

1. MUCOSA - THIS INNERMOST LAYER IS LINED WITH TRANSITIONAL EPITHELIUM, ALLOWING IT TO STRETCH AS URINE PASSES THROUGH.
2. MUSCULARIS - THIS MIDDLE LAYER CONSISTS OF SMOOTH MUSCLE FIBERS ARRANGED IN AN INNER LONGITUDINAL LAYER AND AN OUTER CIRCULAR LAYER. THIS MUSCULAR ARRANGEMENT IS CRUCIAL FOR PERISTALTIC MOVEMENTS THAT PROPEL URINE TOWARD THE BLADDER.
3. ADVENTITIA - THE OUTERMOST LAYER IS MADE OF CONNECTIVE TISSUE THAT PROVIDES SUPPORT AND ANCHORS THE URETERS TO SURROUNDING STRUCTURES.

## COURSE OF THE URETER IN FEMALES

THE COURSE OF THE URETERS IS SIGNIFICANT AS THEY TRAVERSE VARIOUS ANATOMICAL LANDMARKS. THE URETERS FOLLOW A SPECIFIC PATHWAY:

### FROM THE KIDNEYS TO THE BLADDER

- NEPHRO-URETERIC JUNCTION: THE URETER BEGINS AT THE RENAL PELVIS LOCATED AT THE HILUM OF THE KIDNEY.
- DESCEND INTO THE ABDOMEN: THE URETERS DESCEND VERTICALLY THROUGH THE ABDOMINAL CAVITY, LOCATED RETROPERITONEALLY.
- PELVIC INLET: UPON REACHING THE PELVIC INLET, THE URETERS CURVE MEDIALY AND ANTERIORLY TOWARDS THE BLADDER.
- INTRAVESICAL PORTION: THE URETERS ENTER THE BLADDER AT AN OBLIQUE ANGLE, WHICH HELPS PREVENT THE BACKFLOW OF URINE. THE URETERIC ORIFICES ARE LOCATED AT THE POSTERIOR ASPECT OF THE BLADDER, FORMING THE TRIGONE AREA.

## RELATIONSHIP WITH SURROUNDING STRUCTURES

IN FEMALES, THE URETERS LIE IN CLOSE PROXIMITY TO SEVERAL IMPORTANT ANATOMICAL STRUCTURES:

- ANTERIORLY: THE URETERS ARE LOCATED POSTERIOR TO THE OVARIES AND THE UTERINE ARTERY.
- Laterally: THEY ARE BORDERED BY THE ILIAC VESSELS AND THE URETER PASSES BENEATH THE UTERINE ARTERY IN A REGION KNOWN AS THE "WATER UNDER THE BRIDGE."
- POSTERIORLY: THE URETERS ARE SITUATED ANTERIOR TO THE PSOAS MAJOR MUSCLE AND THE SACRUM.

UNDERSTANDING THESE RELATIONSHIPS IS VITAL, PARTICULARLY IN SURGICAL CONTEXTS, TO AVOID INJURY DURING PROCEDURES INVOLVING THE REPRODUCTIVE ORGANS OR PELVIC STRUCTURES.

## BLOOD SUPPLY TO THE URETER

THE URETERS RECEIVE THEIR BLOOD SUPPLY FROM SEVERAL SOURCES:

- UPPER URETER: SUPPLIED MAINLY BY THE RENAL ARTERIES AND THE ABDOMINAL AORTA.
- MIDDLE URETER: RECEIVES BLOOD FROM THE GONADAL ARTERIES (TESTICULAR OR OVARIAN) AND THE LUMBAR ARTERIES.
- LOWER URETER: PRIMARILY SUPPLIED BY THE SUPERIOR VESICAL ARTERY AND THE INFERIOR VESICAL ARTERY IN MALES, WHILE IN FEMALES, THEY RECEIVE BLOOD FROM THE UTERINE ARTERY AND THE VAGINAL ARTERY.

THE RICH VASCULAR SUPPLY IS ESSENTIAL FOR THE HEALTH OF THE URETER AND PLAYS A SIGNIFICANT ROLE IN THE HEALING PROCESS FOLLOWING INJURY OR SURGERY.

# INNERVATION OF THE URETER

THE URETERS ARE INNERVATED PRIMARILY BY THE AUTONOMIC NERVOUS SYSTEM:

- SYMPATHETIC INNERVATION: ORIGINATES FROM THE THORACIC AND LUMBAR SEGMENTS OF THE SPINAL CORD (T10-L2). SYMPATHETIC FIBERS HELP REGULATE PERISTALSIS AND BLOOD FLOW.
- PARASYMPATHETIC INNERVATION: ARISES FROM THE SACRAL SPINAL CORD (S2-S4), CONTRIBUTING TO THE REGULATION OF BLADDER FUNCTION AND URETERAL PERISTALSIS.

THE COORDINATION BETWEEN SYMPATHETIC AND PARASYMPATHETIC INNERVATION IS CRUCIAL FOR THE NORMAL FUNCTIONING OF THE URINARY SYSTEM.

## CLINICAL SIGNIFICANCE

UNDERSTANDING THE ANATOMY OF THE URETER IN FEMALES HAS SIGNIFICANT CLINICAL IMPLICATIONS. SOME COMMON CONDITIONS AND PROCEDURES ASSOCIATED WITH THE URETER INCLUDE:

## URETERAL OBSTRUCTION

URETERAL OBSTRUCTION CAN OCCUR DUE TO VARIOUS FACTORS INCLUDING:

- UROLITHIASIS (KIDNEY STONES): STONES CAN FORM IN THE KIDNEY AND MIGRATE DOWN THE URETER, CAUSING BLOCKAGE.
- TUMORS: NEOPLASMS IN THE PELVIC REGION CAN COMPRESS THE URETERS.
- STRICTURES: SCAR TISSUE FROM PREVIOUS SURGERIES OR INFECTIONS MAY LEAD TO NARROWING OF THE URETER.

SYMPTOMS OF URETERAL OBSTRUCTION INCLUDE SEVERE FLANK PAIN, HEMATURIA, AND URINARY RETENTION. DIAGNOSIS TYPICALLY INVOLVES IMAGING TECHNIQUES SUCH AS ULTRASOUND OR CT SCANS.

## URETERAL INJURY

INJURIES TO THE URETER CAN OCCUR DURING SURGICAL PROCEDURES, ESPECIALLY THOSE INVOLVING THE REPRODUCTIVE ORGANS. RECOGNIZING AND REPAIRING URETERAL INJURIES PROMPTLY IS CRUCIAL TO PREVENT COMPLICATIONS SUCH AS URINARY LEAKAGE OR RENAL IMPAIRMENT.

## URETERAL REIMPLANTATION SURGERY

THIS SURGICAL PROCEDURE IS PERFORMED TO CORRECT CONDITIONS SUCH AS VESICoureteral REFLUX (VUR), WHERE URINE FLOWS BACKWARD FROM THE BLADDER INTO THE URETERS. THIS CONDITION CAN LEAD TO RECURRENT URINARY TRACT INFECTIONS AND KIDNEY DAMAGE IF LEFT UNTREATED.

## CONCLUSION

THE ANATOMY OF THE URETER IN FEMALES IS A COMPLEX INTERPLAY OF STRUCTURE, FUNCTION, AND SURROUNDING RELATIONSHIPS THAT IS VITAL FOR THE URINARY SYSTEM'S HEALTH. UNDERSTANDING THIS ANATOMY IS ESSENTIAL FOR DIAGNOSING AND MANAGING VARIOUS UROLOGICAL CONDITIONS, PARTICULARLY IN THE CONTEXT OF FEMALE REPRODUCTIVE ANATOMY. CLINICIANS MUST REMAIN MINDFUL OF THE POTENTIAL FOR COMPLICATIONS ARISING FROM URETERAL PATHOLOGY AND SURGICAL INTERVENTIONS, EMPHASIZING THE IMPORTANCE OF A COMPREHENSIVE KNOWLEDGE OF URETERAL ANATOMY IN

ENHANCING PATIENT CARE AND OUTCOMES. THE URETERS, THOUGH OFTEN OVERLOOKED IN DISCUSSIONS OF THE URINARY SYSTEM, PLAY A CRITICAL ROLE IN THE OVERALL FUNCTIONALITY AND HEALTH OF THE URINARY TRACT IN FEMALES.

## FREQUENTLY ASKED QUESTIONS

### WHAT IS THE PRIMARY FUNCTION OF THE URETERS IN FEMALES?

THE PRIMARY FUNCTION OF THE URETERS IN FEMALES IS TO TRANSPORT URINE FROM THE KIDNEYS TO THE BLADDER.

### HOW DOES THE ANATOMY OF THE URETERS DIFFER BETWEEN MALES AND FEMALES?

THE ANATOMY OF THE URETERS IS GENERALLY SIMILAR BETWEEN MALES AND FEMALES; HOWEVER, THE FEMALE URETERS ARE SHORTER AND POSITIONED DIFFERENTLY DUE TO THE PRESENCE OF REPRODUCTIVE ORGANS.

### WHAT ARE THE LAYERS OF THE URETER AND THEIR SIGNIFICANCE?

THE URETER HAS THREE LAYERS: THE INNER MUCOSA, THE MIDDLE MUSCULAR LAYER, AND THE OUTER ADVENTITIA. THESE LAYERS ARE SIGNIFICANT FOR THE URETER'S ABILITY TO CONTRACT AND PROPEL URINE THROUGH PERISTALSIS.

### WHAT IS THE CLINICAL SIGNIFICANCE OF URETER ANATOMY IN FEMALES?

THE ANATOMY OF THE URETERS IN FEMALES IS CLINICALLY SIGNIFICANT AS IT CAN IMPACT SURGICAL PROCEDURES, SUCH AS HYSTERECTOMIES, AND CAN AFFECT THE RISK OF URINARY TRACT INFECTIONS AND URETERAL OBSTRUCTIONS.

### WHAT ANATOMICAL LANDMARKS ARE ASSOCIATED WITH THE FEMALE URETERS?

KEY ANATOMICAL LANDMARKS ASSOCIATED WITH THE FEMALE URETERS INCLUDE THEIR COURSE ALONG THE PELVIC SIDEWALL, THEIR RELATIONSHIP TO THE OVARIES AND UTERUS, AND THEIR ENTRY POINT INTO THE BLADDER.

### WHAT IMAGING TECHNIQUES ARE USED TO ASSESS THE ANATOMY OF THE URETERS IN FEMALES?

IMAGING TECHNIQUES SUCH AS ULTRASOUND, CT SCANS, AND MRI ARE COMMONLY USED TO ASSESS THE ANATOMY OF THE URETERS IN FEMALES, PARTICULARLY IN CASES OF SUSPECTED ABNORMALITIES OR OBSTRUCTIONS.

Find other PDF article:

<https://soc.up.edu.ph/67-blur/Book?docid=lWm42-4911&title=writing-a-nonprofit-business-plan.pdf>

## Anatomy Of Ureter In Female

1.68 - 52pojie.cn

Apr 24, 2022 · <https://pan ...>

2020 - 52pojie.cn

Mar 24, 2020 · 2020 app v2020.0.73 802M 4.X [hr] 2020 ...

📖 人体解剖学图谱 **human anatomy atlas**📖 - 📖 ...

Apr 14, 2020 · 人体解剖学图谱 human anatomy atlas 人体解剖学图谱

人体解剖学 - 人体解剖学 - 52pojie.cn

Jun 2, 2021 · [人体解剖学] 人体解剖学 [人体解剖学] 人体解剖学

人体解剖学 **body Human Anatomy Atlas**📖 - 📖

Nov 10, 2018 · visible body Human Anatomy Atlas 📖3D📖人体解剖学图谱📖人体解剖学图谱app📖  
人体解剖学图谱📖 ...

人体解剖学 **Organon Anatomy**📖 人体解剖学 - 📖

Jul 25, 2019 · 人体解剖学 人体解剖学人体解剖学人体解剖学3D📖人体解剖学图谱📖人体解剖学图谱  
...

📖 **Complete Anatomy windows**📖 - 📖 - 52pojie.cn

Apr 2, 2021 · 📖Complete Anatomy windows📖 [人体解剖学] ... 📖 » 1 2 / 2 📖

**Android - 人体解剖学 - 📖 - 52pojie.cn**

Mar 21, 2016 · 人体解剖学人体解剖学人体解剖学人体解剖学PC📖人体解剖学iPhone📖人体解剖学  
人体解剖学

人体解剖学 **1.68**📖 - 📖 - 52pojie.cn

Apr 24, 2022 · 人体解剖学人体解剖学人体解剖学人体解剖学https://pan ...

**2020人体解剖学app - 📖 - 52pojie.cn**

Mar 24, 2020 · 📖2020人体解剖学app📖人体解剖学v2020.0.73 人体解剖学802M📖4.X📖人体解剖学 [hr]📖2020  
人体解剖学人体解剖学 ...

📖 人体解剖学图谱 **human anatomy atlas**📖 - 📖 ...

Apr 14, 2020 · 人体解剖学图谱 human anatomy atlas 人体解剖学图谱

人体解剖学 - 人体解剖学 - 52pojie.cn

Jun 2, 2021 · [人体解剖学] 人体解剖学 [人体解剖学] 人体解剖学

人体解剖学 **body Human Anatomy Atlas**📖 - 📖

Nov 10, 2018 · visible body Human Anatomy Atlas 📖3D📖人体解剖学图谱📖人体解剖学图谱app📖  
人体解剖学图谱📖 ...

人体解剖学 **Organon Anatomy**📖 人体解剖学 - 📖

Jul 25, 2019 · 人体解剖学 人体解剖学人体解剖学人体解剖学3D📖人体解剖学图谱📖人体解剖学图谱  
...

📖 **Complete Anatomy windows**📖 - 📖 - 52pojie.cn

Apr 2, 2021 · 📖Complete Anatomy windows📖 [人体解剖学] ... 📖 » 1 2 / 2 📖

**Android - 人体解剖学 - 📖 - 52pojie.cn**

Mar 21, 2016 · 人体解剖学人体解剖学人体解剖学人体解剖学PC📖人体解剖学iPhone📖人体解剖学  
人体解剖学

Explore the intricate anatomy of the ureter in females

[Back to Home](#)