Anatomy Of Maxillary Central Incisor



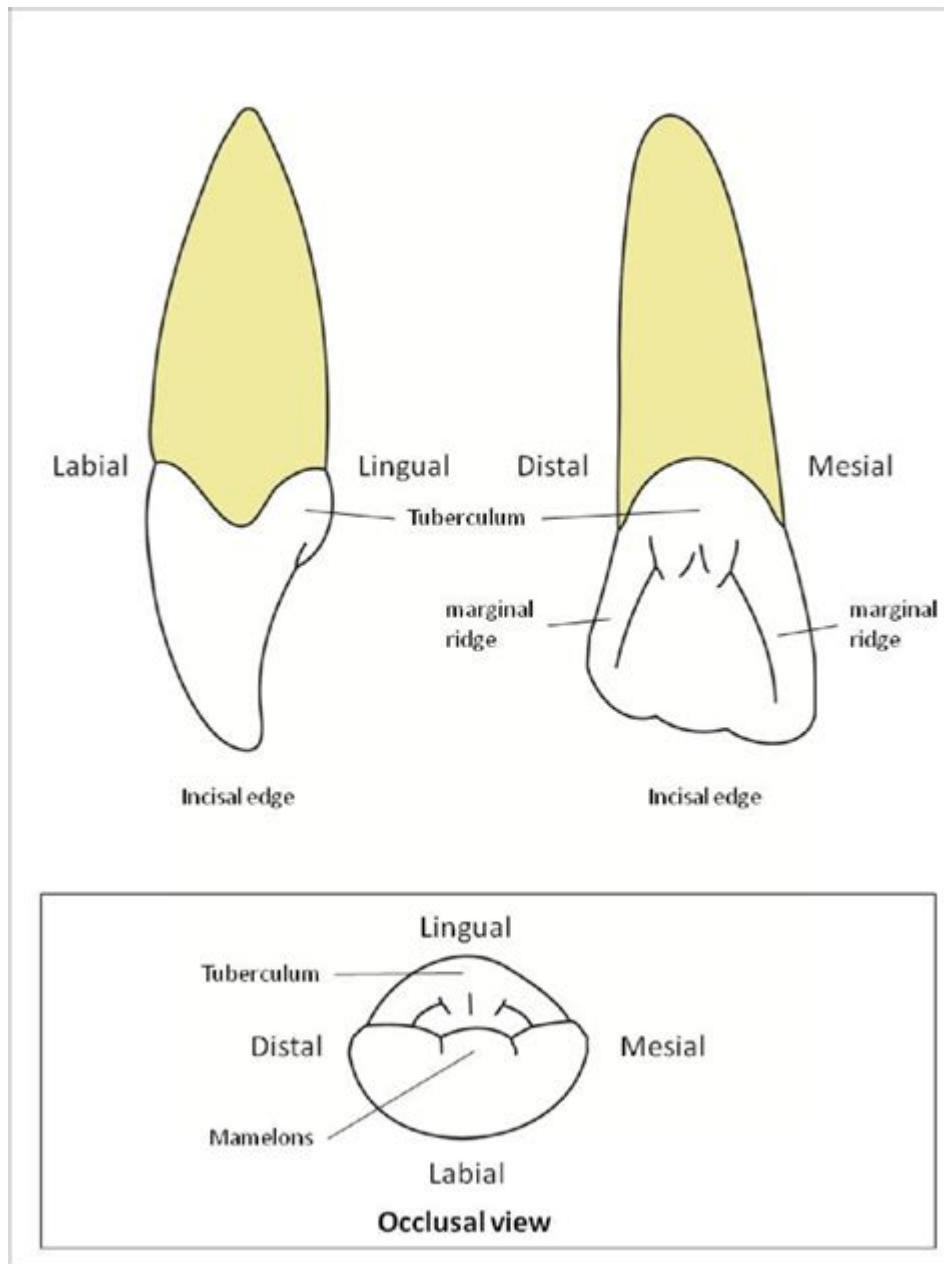

Anatomy of Maxillary Central Incisor is a fascinating subject that combines the intricacies of dental structure with functional importance in human anatomy. The maxillary central incisor is one of the most prominent teeth in the human mouth, primarily responsible for cutting food and playing a crucial role in esthetics and speech. In this article, we will delve into the anatomy of the maxillary central incisor, exploring its external and internal features, developmental aspects, and clinical significance.

External Features of the Maxillary Central Incisor

The maxillary central incisor is located in the anterior segment of the dental arch, specifically in the

maxilla, which forms the upper jaw. The tooth can be identified by several key external features:

1. Crown

The crown of the maxillary central incisor is the visible part above the gumline. It exhibits several characteristics:

- Shape: The crown is typically rectangular or trapezoidal in appearance when viewed from the facial aspect.
- Dimensions: It is the widest of all incisor teeth, measuring about 8.5 to 10 mm in width and around 10 to 13 mm in height.
- Incisal Edge: The incisal edge is sharp and straight, facilitating its function in cutting food.

2. Root

The root of the maxillary central incisor is single and conical, extending into the alveolar bone. Key characteristics include:

- Length: The root can measure approximately 12 to 14 mm in length.
- Shape: It is often described as tapering towards the apex, which can be rounded or slightly pointed.

3. Facial Surface

The facial surface of the crown is smooth and convex, with the following features:

- Cingulum: A slight bulge at the cervical third of the facial surface.
- Labial Fossa: A shallow depression located between the cingulum and the incisal edge.

4. Lingual Surface

The lingual surface is more concave than the facial surface and has specific notable features:

- Lingual Fossa: A concavity that helps in the embrasure spaces between adjacent teeth.
- Cingulum: Similar to the facial surface, there is also a pronounced cingulum on the lingual side.

5. Proximal Surfaces

The mesial (towards the midline) and distal (away from the midline) surfaces exhibit unique characteristics:

- Contact Points: The mesial contact point is located at the incisal third, while the distal contact point is slightly more cervical.
- Curvature: The mesial surface is often straighter than the distal, which has a more rounded profile.

Internal Features of the Maxillary Central Incisor

The internal anatomy of the maxillary central incisor is equally important for understanding its functionality and clinical implications. The internal structure is composed of several key components:

1. Pulp Chamber

The pulp chamber houses the dental pulp, which contains nerves and blood vessels. Key aspects include:

- Shape: The pulp chamber follows the contour of the crown and is typically larger in the coronal region, tapering down towards the root.
- Size: The pulp chamber can vary greatly in size depending on the age of the individual and the health of the tooth.

2. Root Canals

Most maxillary central incisors have a single root canal, although variations can occur. Important features include:

- Canal Configuration: The canal is usually straight, but in some cases, it may present with curvature.
- Apical Foramen: The opening at the apex of the root through which the nerves and blood vessels enter the pulp chamber.

3. Dentin and Enamel

The maxillary central incisor is primarily composed of dentin and enamel:

- Enamel: The outermost layer is the hardest tissue in the body, providing protection to the underlying

dentin and pulp. It is typically 2.5 mm thick at the incisal edge.

- Dentin: This softer tissue lies beneath the enamel and makes up the bulk of the tooth structure. Dentin is vital for providing strength and support to the enamel.

Development of the Maxillary Central Incisor

Understanding the development of the maxillary central incisor provides insight into its anatomical features. The development follows a series of stages:

1. Initiation and Bud Stage

- The maxillary central incisor begins to develop in utero, typically around the sixth week of gestation.
- The tooth bud forms from the dental lamina, which is a band of epithelial tissue.

2. Cap Stage

- The bud develops into a cap-like structure, which will eventually form the enamel organ.
- At this stage, the dental papilla forms from mesenchymal tissue and will develop into the pulp.

3. Bell Stage

- The enamel organ continues to develop, differentiating into layers that will form the enamel.
- The dental papilla also differentiates, leading to the formation of the dentin and pulp.

4. Eruption

- The maxillary central incisor typically erupts into the oral cavity between the ages of 7 and 8 years.
- Eruption continues until the roots are fully formed, which occurs around 10 to 11 years of age.

Clinical Significance of the Maxillary Central Incisor

The maxillary central incisor plays a crucial role in both function and aesthetics. Understanding its anatomy can help in various clinical settings:

1. Dental Caries

- The maxillary central incisor is susceptible to caries due to its position and function. Regular dental check-ups are essential for early detection and treatment.

2. Trauma

- Due to its anterior positioning, this tooth is often involved in dental trauma. Proper assessment and treatment are critical to maintaining its structure and function.

3. Aesthetic Considerations

- The appearance of the maxillary central incisor significantly impacts a person's smile. Cosmetic procedures, such as veneers or bonding, may be employed to enhance its esthetic appearance.

4. Orthodontic Treatment

- Malalignment of the maxillary central incisor can affect bite and esthetics. Orthodontic treatment may be necessary to correct such issues.

Conclusion

The **anatomy of the maxillary central incisor** is a complex interplay of external and internal features, development, and clinical implications. Understanding these aspects is crucial for dental professionals in diagnosing and treating various dental conditions. The maxillary central incisor not only serves essential functional roles in cutting food but also contributes significantly to facial aesthetics and overall oral health. Proper care and attention to this vital tooth can lead to a healthier and more confident smile.

Frequently Asked Questions

What are the key anatomical features of the maxillary central incisor?

The maxillary central incisor has a large, flat crown with a single, rounded incisal edge, prominent mesial and distal marginal ridges, and a pronounced cingulum on the lingual surface.

How many roots does the maxillary central incisor typically have?

The maxillary central incisor typically has one root, which is conical in shape and slightly curved towards the distal.

What is the significance of the height of contour on the maxillary central incisor?

The height of contour is significant for proper tooth alignment and function, as it influences the contact points with adjacent teeth and contributes to overall dental aesthetics.

What is the average crown length of a maxillary central incisor?

The average crown length of a maxillary central incisor is approximately 10-12 mm.

What are common variations in the anatomy of maxillary central incisors?

Common variations include differences in the size and shape of the crown, the presence of additional roots or canals, and variations in the curvature of the root.

What is the role of the maxillary central incisor in dental occlusion?

The maxillary central incisor plays a crucial role in occlusion by providing guidance during lateral and protrusive movements, helping to maintain the vertical dimension of occlusion.

How does the maxillary central incisor contribute to facial aesthetics?

The maxillary central incisor contributes to facial aesthetics by influencing the smile line, enhancing facial symmetry, and playing a key role in the overall dental appearance.

What is the typical pulp chamber anatomy of the maxillary central incisor?

The pulp chamber of the maxillary central incisor is typically large and triangular, with one main canal extending from the chamber to the apex of the root.

Find other PDF article:

<https://soc.up.edu.ph/57-chart/pdf?ID=Tor97-8800&title=teenage-bible-study-lessons.pdf>

[Anatomy Of Maxillary Central Incisor](#)

[1.68 - 52pojie.cn](#)

Apr 24, 2022 · [https://pan ...](https://pan...)

[2020 - 52pojie.cn](#)

Mar 24, 2020 · 2020 app v2020.0.73 802M 4.X [hr] 2020 ...

[human anatomy atlas - ...](#)

Apr 14, 2020 · human anatomy atlas

[- 52pojie.cn](#)

Jun 2, 2021 · [] []

[body Human Anatomy Atlas - ...](#)

Nov 10, 2018 · visible body Human Anatomy Atlas 3D app

[Organon Anatomy - ...](#)

Jul 25, 2019 · 3D [https://www.52 ...](https://www.52...)

[Complete Anatomy windows - 52pojie.cn](#)

Apr 2, 2021 · Complete Anatomy windows [] ... » 1 2 / 2

[Android - 52pojie.cn](#)

Mar 21, 2016 · PC iPhone

[1.68 - 52pojie.cn](#)

Apr 24, 2022 · [https://pan ...](https://pan...)

[2020 - 52pojie.cn](#)

Mar 24, 2020 · 2020 app v2020.0.73 802M 4.X [hr] 2020 ...

[human anatomy atlas - ...](#)

Apr 14, 2020 · human anatomy atlas

[- 52pojie.cn](#)

Jun 2, 2021 · [] []

[body Human Anatomy Atlas - ...](#)

Nov 10, 2018 · visible body Human Anatomy Atlas 3D app

[Organon Anatomy - ...](#)

Jul 25, 2019 · 3D ...

[Complete Anatomy windows - 52pojie.cn](#)

Apr 2, 2021 · Complete Anatomy windows [] ... » 1 2 / 2

Android - 52pojie - 52pojie.cn

Mar 21, 2016 · 52pojie 52pojie PC iPhone 52pojie

Explore the anatomy of the maxillary central incisor

[Back to Home](#)