Anatomic Exposures In Vascular Surgery



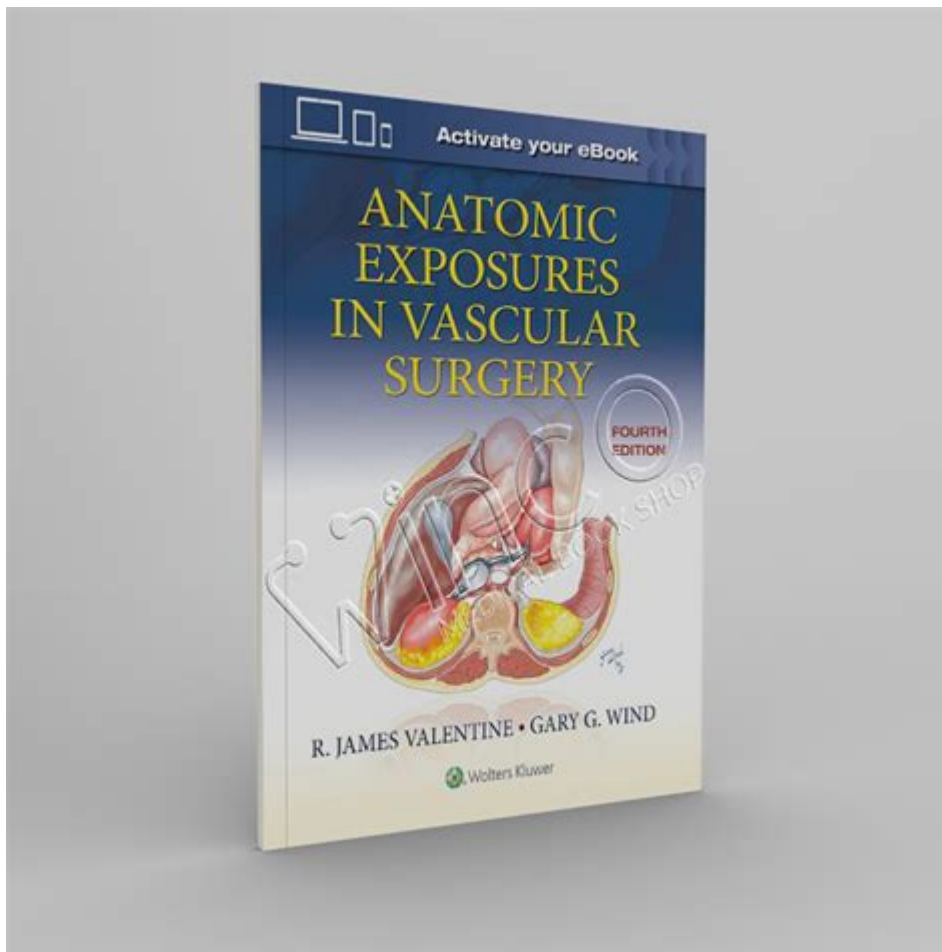

Anatomic exposures in vascular surgery are critical for the successful management of various vascular conditions. Anatomic exposure refers to the surgical techniques and approaches used to access blood vessels and surrounding structures in order to perform procedures such as bypass grafting, endarterectomy, aneurysm repair, and vascular access for interventions. A thorough understanding of these exposures is essential for any vascular surgeon, as it enhances the ability to navigate anatomical variations, minimize complications, and achieve optimal surgical outcomes.

In this article, we will delve into the various anatomic exposures utilized in vascular surgery, their indications, techniques, and considerations, along with the complications that may arise.

Importance of Anatomic Exposures in Vascular Surgery

Vascular surgery is characterized by its complexity, involving intricate relationships between vessels, nerves, and surrounding tissues. The importance of meticulous anatomic exposure is underscored by several factors:

1. Access: Proper exposure allows for adequate access to vascular structures while minimizing trauma to surrounding tissues.
2. Visualization: Enhanced visualization of the operative field improves the surgeon's ability to identify and manage vital structures.
3. Complication Prevention: Understanding anatomy helps in preventing complications such as hemorrhage, nerve injury, and infection.
4. Surgical Precision: Accurate exposure facilitates surgical precision, which is crucial for techniques such as suturing and graft placement.

Common Anatomic Exposures in Vascular Surgery

Vascular surgery encompasses a range of procedures, each requiring specific anatomic exposures. Below, we outline some of the most common exposures utilized in vascular operations.

1. Femoral Exposure

The femoral artery is a critical vessel for various vascular interventions, including access for catheter-based procedures and bypass grafting.

- Incision: A vertical incision is made along the inguinal ligament, extending from the pubic symphysis to the anterior superior iliac spine.
- Dissection: The dissection is carried down to the fascia lata, which is incised to access the femoral sheath.
- Structures Identified: The femoral nerve, artery, and vein are identified. Care must be taken to avoid injury to the femoral nerve, which lies lateral to the artery.

2. Popliteal Exposure

Accessing the popliteal artery is essential for procedures involving the lower limb.

- Incision: A posterior midline incision is made over the knee, extending from the upper to the lower border of the popliteal fossa.
- Dissection: The dissection proceeds through the subcutaneous tissue and the fascia to expose the popliteal artery.
- Key Considerations: The sural nerve and its branches must be identified and preserved to avoid postoperative complications.

3. Carotid Exposure

Carotid endarterectomy is a common procedure to prevent stroke by addressing carotid artery stenosis.

- Incision: A transverse incision is made along the anterior border of the sternocleidomastoid muscle.
- Dissection: The muscle is retracted laterally to expose the common carotid artery and its bifurcation.
- Anatomical Landmarks: The internal jugular vein and vagus nerve are critical structures that should be identified and preserved.

4. Aortic Exposure

Aortic surgery involves a variety of procedures, including aneurysm repair and aortic bypass.

- Incision: A median sternotomy or a midline abdominal incision may be used, depending on the location of the pathology.
- Dissection: The peritoneum is incised, and the aorta is carefully dissected free from surrounding structures.
- Complications: Awareness of the celiac trunk, renal arteries, and lumbar arteries is crucial to avoid intraoperative complications.

5. Subclavian Exposure

The subclavian artery is often accessed for vascular bypass and other interventions.

- Incision: An infraclavicular incision is made, allowing access to the subclavian artery.
- Dissection: Careful dissection around the clavicle provides access while minimizing trauma to the surrounding tissues.
- Critical Structures: The brachial plexus and the subclavian vein must be managed carefully to prevent nerve injury.

Considerations in Anatomic Exposures

While performing anatomic exposures, several considerations should be kept in mind:

- Patient Anatomy: Individual variations in anatomy can significantly influence the approach and technique. Preoperative imaging (such as ultrasound or CT angiography) can aid in planning.
- Hemostasis: Vascular surgeries are associated with significant bleeding. Adequate hemostatic measures should be taken to control bleeding during dissection.
- Nerve Preservation: Protecting adjacent nerves is critical to ensuring postoperative function. Surgeons must be familiar with the anatomy of nearby nerves.
- Wound Management: Proper closure techniques and postoperative care are essential for minimizing the risk of infection and promoting healing.

Complications Associated with Anatomic Exposures

Understanding potential complications is vital for any vascular surgeon. Common complications associated with anatomic exposures include:

1. Infection: Incisions can become infected, particularly in cases of long surgical duration or poor wound care.
2. Nerve Injury: Damage to surrounding nerves can lead to postoperative complications, such as weakness or loss of sensation.
3. Hemorrhage: Inadequate hemostasis can result in hematoma formation or excessive bleeding.
4. Thrombosis: Occlusion of the vessel may occur if proper techniques are not employed during the procedure.

Conclusion

Anatomic exposures in vascular surgery are foundational to the practice, impacting the success of various interventions. By mastering these techniques, vascular surgeons can enhance their ability to navigate complex anatomical landscapes, minimize complications, and achieve superior patient outcomes. Continuous education, hands-on practice, and a thorough understanding of the individual patient's anatomy are essential for any vascular surgeon aiming to excel in this intricate field.

Frequently Asked Questions

What are the primary anatomic exposures used in vascular surgery?

The primary anatomic exposures in vascular surgery include the midline incision, transverse incision, and lateral incision, each providing access to specific vascular structures.

How does the choice of anatomic exposure impact surgical outcomes in vascular procedures?

The choice of anatomic exposure can significantly affect surgical outcomes by enhancing visibility, minimizing tissue trauma, and facilitating easier access to the target vessels, thereby reducing complications.

What are the complications associated with improper

anatomic exposure during vascular surgery?

Complications can include nerve injury, excessive bleeding, infection, and impaired healing due to inadequate access or trauma to surrounding tissues.

How important is the understanding of vascular anatomy in determining the appropriate exposure technique?

Understanding vascular anatomy is crucial as it helps surgeons select the most effective exposure technique that minimizes risk and maximizes access to the target vessels.

What role does imaging play in planning anatomic exposures for vascular surgery?

Imaging techniques such as ultrasound, CT angiography, and MRI assist in preoperative planning by providing detailed anatomical information that guides the choice of exposure.

What are the differences between open and minimally invasive anatomic exposures in vascular surgery?

Open exposures involve larger incisions for direct access to vascular structures, while minimally invasive approaches use smaller incisions and specialized instruments, leading to reduced recovery times and complications.

What techniques are used to minimize trauma to surrounding tissues during anatomic exposure?

Techniques such as careful dissection, utilizing retractors, and employing advanced surgical tools help minimize trauma to surrounding tissues during anatomic exposure.

How do anatomic exposures in vascular surgery differ across various patient populations?

Anatomic exposures may differ based on patient factors such as body habitus, comorbidities, and previous surgeries, requiring tailored approaches to ensure optimal access and safety during procedures.

Find other PDF article:

<https://soc.up.edu.ph/55-pitch/Book?trackid=jxk02-1111&title=spectrum-cleveland-channel-guide.pdf>

[Anatomic Exposures In Vascular Surgery](#)

Sprunki Grown Up | Sprunki Mod

Mar 4, 2025 · In Sprunki Grown Up, players embark on a heartwarming journey of raising their own Sprunki from a tiny creature to a ...

Sprunki All Grown Up - From Playground Beats to Urban Streets

Experience nostalgia reimagined in 'Sprunki All Grown Up' - a heartwarming fan-made mod where your favorite musical characters ...

Sprunki All Grown Up

Sprunki All Grown Up is a fan-made installment in the ever-evolving Sprunki mod universe—one that imagines what happens when the ...

Sprunki Grown Up | Remix with Human Sprunki Characters Now

Ready for a fresh music game? Sprunki Grown Up lets you remix with human Sprunki mods, offering endless beats and styles. Create and ...

Sprunki Grown Up - New Update Mod Incredibox Sprunki Game

Discover Sprunki Grown Up - an exciting mod that transforms iconic Sprunki characters into their human forms. Create melodic ...

Aaron Rodgers' Heartfelt Reason Why He's Back for 21st NFL ...

7 hours ago · Aaron Rodgers to begin his 21st NFL season as the signal-caller for the Pittsburgh Steelers against former team, the New York Jets.

Aaron Rodgers | Wife, Steelers, Age, Biography, Statistics, Facts ...

4 days ago · Aaron Rodgers is an American professional football quarterback who is considered one of the greatest to ever play the position. He led the Green Bay Packers of the National ...

Aaron Rodgers - Wikipedia

Aaron Charles Rodgers (born December 2, 1983) is an American professional football quarterback for the Pittsburgh Steelers of the National Football League (NFL).

Steelers QB Aaron Rodgers Reveals Real Reason Behind Playing '1 ...

1 day ago · The Aaron Rodgers retirement saga has been going on ever since his tenure with the Green Bay Packers came to an end two and a half years ago. Every year, without fail, debates ...

Aaron Rodgers' first Steelers training camp starts with ...

5 days ago · Steelers quarterback Aaron Rodgers began his first training camp in Pittsburgh believing his new team is one of the 10 to 12 NFL clubs that has a shot at a Super Bowl this ...

Aaron Rodgers Stats, Height, Weight, Position, Draft, College | Pro ...

Checkout the latest stats for Aaron Rodgers. Get info about his position, age, height, weight, college, draft, and more on Pro-football-reference.com.

Aaron Rodgers - Pittsburgh Steelers Quarterback - ESPN

View the profile of Pittsburgh Steelers Quarterback Aaron Rodgers on ESPN. Get the latest news, live stats and game highlights.

Steelers training camp: Aaron Rodgers shrugs off rocky first ...

4 days ago · LATROBE, Pa. -- Aaron Rodgers' first training camp practice with the Pittsburgh Steelers looked a lot like his 2024 season with the New York Jets. While he occasionally ...

Packers legend Aaron Rodgers gives emotional reason behind ...

3 days ago · Aaron Rodgers is coming back to play in the NFL for one more season. After training camp on Saturday, he revealed exactly why he made the decision to come back for one more ...

Aaron Rodgers - Pittsburgh Steelers

His second TD pass in Week 4 vs. New England was the 500th of his career (including playoffs) as he became the fifth QB in league history to reach that mark.

Explore the crucial role of anatomic exposures in vascular surgery. Discover how mastering these techniques can enhance surgical outcomes. Learn more!

[Back to Home](#)