A Practical Approach To Transesophageal Echocardiography



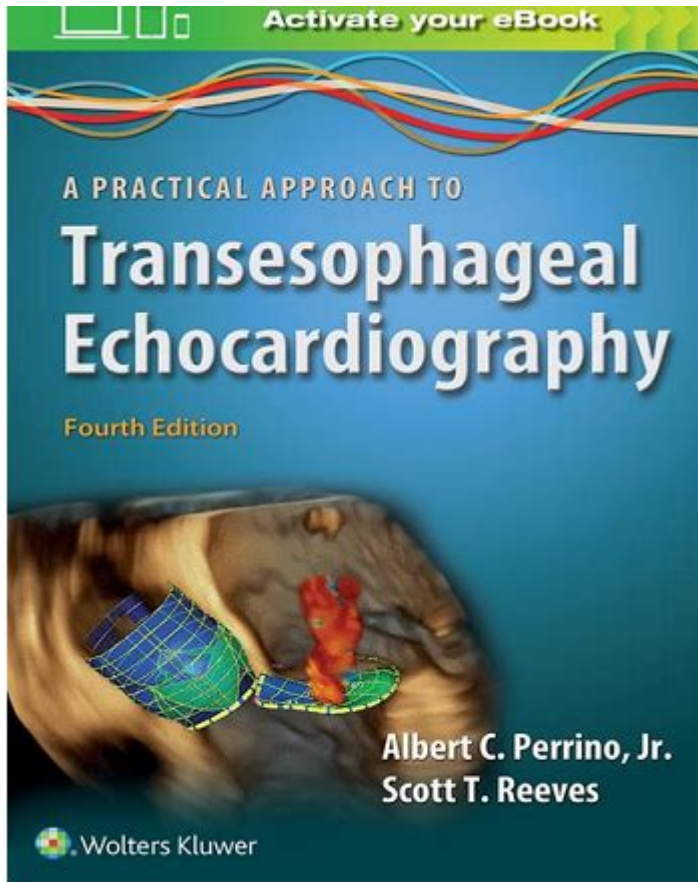

Transesophageal echocardiography (TEE) is a vital diagnostic tool in modern cardiology, providing detailed images of the heart and surrounding structures. Unlike transthoracic echocardiography (TTE), which uses external ultrasound waves, TEE involves the insertion of a specialized ultrasound probe into the esophagus, allowing for a closer and clearer view of cardiac anatomy and function. This article will explore a practical approach to TEE, focusing on its indications, procedure, interpretations, and complications.

Indications for Transesophageal Echocardiography

TEE is particularly useful in several clinical scenarios, including:

- **Assessment of Cardiac Structures:** TEE provides enhanced visualization of cardiac chambers, valves, and adjacent structures, making it invaluable in the assessment of congenital heart disease, valvular heart disease, and masses.
- **Evaluation of Atrial Fibrillation:** TEE is often employed to assess for the presence of thrombus in the left atrial appendage before cardioversion.

- **Intraoperative Monitoring:** TEE is frequently used during cardiac surgery for real-time assessment of hemodynamics and cardiac function.
- **Assessment of Infective Endocarditis:** TEE is the gold standard for diagnosing vegetations and abscesses in infective endocarditis.
- **Investigation of Aortic Disease:** TEE can help visualize aortic dissection and aneurysms more clearly than TTE.

Preparation for Transesophageal Echocardiography

Proper preparation is crucial to ensure patient safety and comfort during the procedure. Here are the steps typically involved:

Pre-Procedure Assessment

1. Patient Evaluation:

- Obtain a thorough medical history and perform a physical examination, focusing on cardiovascular and respiratory systems.
- Assess for any contraindications such as esophageal disorders, recent gastrointestinal surgery, or severe coagulopathy.

2. Informed Consent:

- Discuss the risks, benefits, and alternatives of TEE with the patient. Ensure they understand the procedure and obtain written consent.

3. Fasting Protocol:

- Patients should be instructed to fast for at least 6 hours prior to the procedure to minimize the risk of aspiration.

Equipment Preparation

- Ensure that the TEE machine is functioning properly and that all necessary supplies are available, including:
 - TEE probe and sterile covers
 - Monitoring equipment (ECG, blood pressure, pulse oximetry)
 - Sedation and emergency medications
 - Suction apparatus

Procedure of Transesophageal Echocardiography

The TEE procedure can be broken down into several key stages:

Patient Positioning

- Position the patient in the left lateral decubitus position to enhance access to the esophagus and the heart.

Monitoring and Sedation

1. Vital Signs Monitoring:

- Continuously monitor the patient's vital signs throughout the procedure to detect any adverse reactions.

2. Sedation:

- Administer appropriate sedation, often using midazolam or propofol, to keep the patient comfortable and relaxed.

Probe Insertion

1. Topical Anesthesia:

- Apply a topical anesthetic to the oropharynx to minimize discomfort during probe insertion.

2. Gently Insert the Probe:

- Introduce the TEE probe carefully into the mouth and guide it down the esophagus while providing verbal reassurance to the patient.

3. Positioning the Probe:

- Advance the probe to the appropriate depth (usually around 30-40 cm) to obtain optimal cardiac views.

Image Acquisition and Interpretation

1. Obtain Standard Views:

- Acquire standard TEE views, including the four-chamber view, two-chamber view, three-chamber view, and various transgastric views. Familiarization with these views is essential for accurate interpretation.

2. Assess Structures:

- Systematically evaluate the heart's chambers, valves, and adjacent structures. Pay particular attention to the following:

- Chamber size and function
- Valve morphology and function
- Presence of any masses or thrombi
- Aortic and pulmonary artery assessments

3. Document Findings:

- Record relevant images and measurements. Ensure that findings are clearly documented for further review and analysis.

Post-Procedure Care

After TEE, the patient requires specific monitoring and care:

Recovery Monitoring

- Monitor the patient in a recovery area until the effects of sedation have worn off. Ensure that the patient remains stable and comfortable.

Oral Intake and Discharge Instructions

- Once the patient is alert and swallowing reflexes have returned, they may begin to take clear fluids. Provide discharge instructions, including:
 - Avoiding solid food until fully alert
 - Not driving or operating machinery for 24 hours post-sedation
 - Watching for any signs of complications, such as difficulty swallowing, chest pain, or respiratory distress

Complications of Transesophageal Echocardiography

While TEE is generally safe, there are potential complications to be aware of:

- **Esophageal Injury:** Perforation or tear of the esophagus can occur, particularly in patients with pre-existing esophageal conditions.
- **Aspiration:** Risk of aspiration pneumonia exists if the patient has not fasted adequately or if sedation causes respiratory depression.
- **Cardiovascular Events:** Bradycardia, hypotension, or arrhythmias may occur during the procedure due to vagal stimulation.
- **Allergic Reactions:** Patients may experience an allergic reaction to sedation medications or topical anesthetics.

Conclusion

Transesophageal echocardiography is a powerful tool that enhances cardiac evaluation and management. By understanding the indications, preparation, procedure, and potential complications associated with TEE, healthcare professionals can optimize patient care and improve outcomes. With careful technique and vigilance, TEE can be performed safely, providing invaluable information for the diagnosis and treatment of various cardiac conditions. As technology and techniques continue to evolve, TEE remains a cornerstone of cardiovascular imaging in the modern medical landscape.

Frequently Asked Questions

What is transesophageal echocardiography (TEE) and how is it different from transthoracic echocardiography (TTE)?

Transesophageal echocardiography (TEE) is an imaging technique that uses ultrasound waves to create images of the heart from the esophagus, providing clearer images of structures that may be obscured in transthoracic echocardiography (TTE) due to chest wall interference.

What are the main indications for performing a TEE?

Main indications for TEE include evaluating cardiac structures for abnormalities, assessing the presence of thrombi in the atria, guiding procedures like transcatheter valve replacements, and diagnosing conditions such as endocarditis or aortic dissection.

What are the key steps involved in the TEE procedure?

Key steps include obtaining informed consent, preparing the patient (fasting, sedation), inserting the TEE probe into the esophagus, obtaining necessary images and measurements, and safely removing the probe while monitoring the patient's recovery.

What are the potential complications associated with TEE?

Potential complications include esophageal perforation, bleeding, aspiration pneumonia, arrhythmias, and adverse reactions to sedation. However, these complications are rare when the procedure is performed by trained professionals.

How can healthcare providers ensure patient safety during TEE?

Providers can ensure patient safety by thoroughly assessing medical history, monitoring vital signs throughout the procedure, using appropriate sedation protocols, and having emergency equipment readily available.

122

Transesophageal echocardiography - 2023

Transesophageal echocardiography is a non-invasive imaging technique that provides detailed views of the heart and its major vessels. It is particularly useful for diagnosing and monitoring various cardiac conditions, including valvular diseases, congenital heart defects, and aortic aneurysms. The procedure involves inserting a specialized ultrasound probe into the esophagus, which is in close proximity to the heart, allowing for high-resolution imaging.

...

Transesophageal echocardiography - 2023

Jun 21, 2023 · Transesophageal echocardiography (TEE) is a non-invasive imaging technique that provides detailed views of the heart and its major vessels. It is particularly useful for diagnosing and monitoring various cardiac conditions, including valvular diseases, congenital heart defects, and aortic aneurysms. The procedure involves inserting a specialized ultrasound probe into the esophagus, which is in close proximity to the heart, allowing for high-resolution imaging.

...

Transesophageal echocardiography - 2021

Jun 24, 2019 · Transesophageal echocardiography (TEE) is a non-invasive imaging technique that provides detailed views of the heart and its major vessels. It is particularly useful for diagnosing and monitoring various cardiac conditions, including valvular diseases, congenital heart defects, and aortic aneurysms. The procedure involves inserting a specialized ultrasound probe into the esophagus, which is in close proximity to the heart, allowing for high-resolution imaging.

2021/05/10 - 06/09 ...

Transesophageal echocardiography - 2019

Jun 6, 2019 · Transesophageal echocardiography (TEE) is a non-invasive imaging technique that provides detailed views of the heart and its major vessels. It is particularly useful for diagnosing and monitoring various cardiac conditions, including valvular diseases, congenital heart defects, and aortic aneurysms. The procedure involves inserting a specialized ultrasound probe into the esophagus, which is in close proximity to the heart, allowing for high-resolution imaging.

...

Transesophageal echocardiography - 2019

Sep 5, 2019 · Transesophageal echocardiography (TEE) is a non-invasive imaging technique that provides detailed views of the heart and its major vessels. It is particularly useful for diagnosing and monitoring various cardiac conditions, including valvular diseases, congenital heart defects, and aortic aneurysms. The procedure involves inserting a specialized ultrasound probe into the esophagus, which is in close proximity to the heart, allowing for high-resolution imaging.

...

Transesophageal echocardiography - 2017

Feb 12, 2017 · Transesophageal echocardiography (TEE) is a non-invasive imaging technique that provides detailed views of the heart and its major vessels. It is particularly useful for diagnosing and monitoring various cardiac conditions, including valvular diseases, congenital heart defects, and aortic aneurysms. The procedure involves inserting a specialized ultrasound probe into the esophagus, which is in close proximity to the heart, allowing for high-resolution imaging.

Transesophageal echocardiography - 2014

Sep 16, 2014 · Transesophageal echocardiography (TEE) is a non-invasive imaging technique that provides detailed views of the heart and its major vessels. It is particularly useful for diagnosing and monitoring various cardiac conditions, including valvular diseases, congenital heart defects, and aortic aneurysms. The procedure involves inserting a specialized ultrasound probe into the esophagus, which is in close proximity to the heart, allowing for high-resolution imaging.

Discover a practical approach to transesophageal echocardiography

[Back to Home](#)