# Abdomen X Ray Anatomy



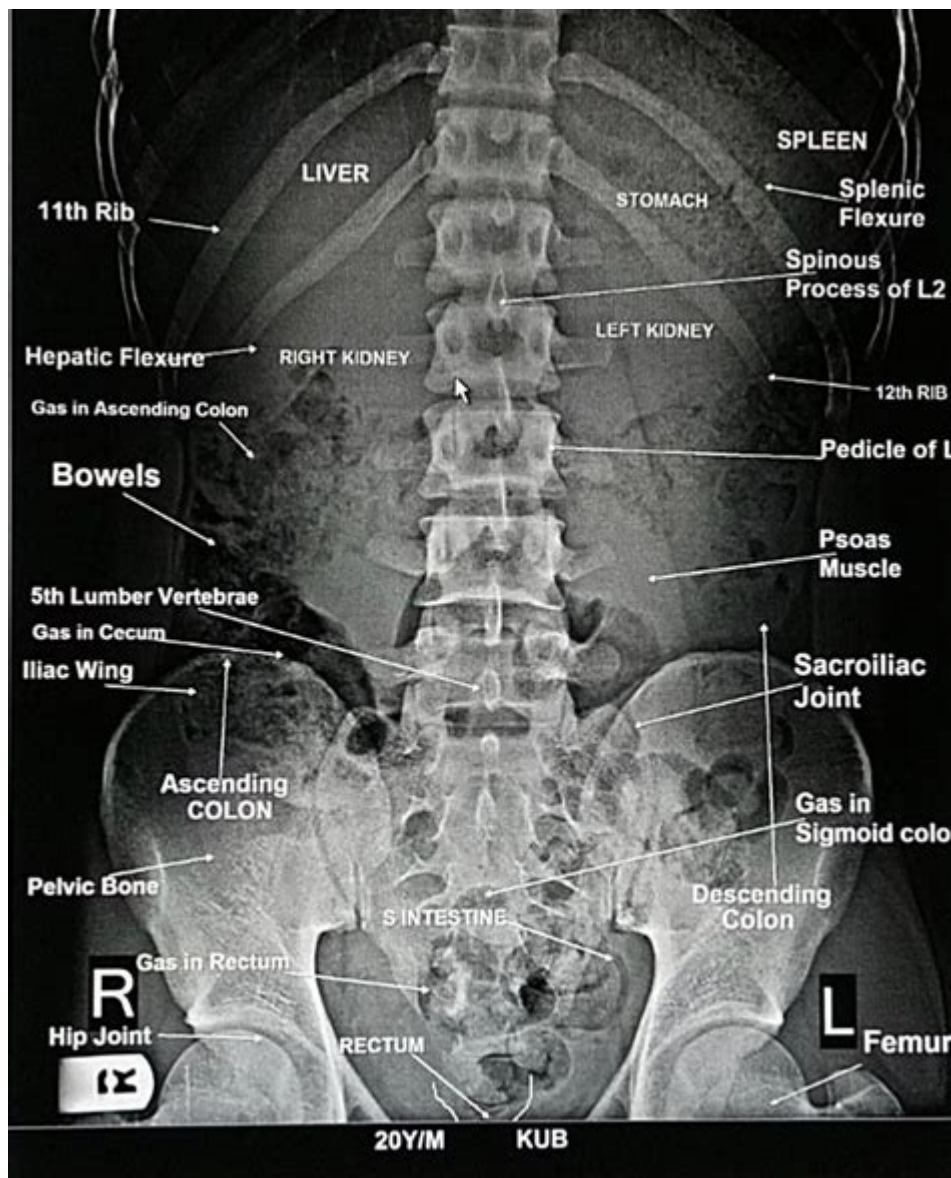

**Abdomen X-ray anatomy** is a crucial aspect of diagnostic imaging that provides valuable insights into the structures and organs located within the abdominal cavity. This non-invasive procedure is commonly used to evaluate various conditions, facilitate diagnosis, and guide treatment plans. Understanding the anatomy depicted in an abdominal X-ray is essential for healthcare professionals, radiologists, and students alike. This article will delve into the detailed anatomy visible on an abdominal X-ray, the indications for this imaging technique, and how to interpret the findings.

## Understanding Abdomen X-ray

An abdominal X-ray, also known as a KUB (Kidneys, Ureters, Bladder) X-ray, is a standard imaging procedure that uses ionizing radiation to create images of

the abdominal organs and structures. It is typically performed in a hospital or outpatient setting and can be done quickly, making it a preferred choice for initial assessments of various abdominal conditions.

## **Indications for Abdomen X-ray**

Several clinical scenarios may warrant the use of an abdominal X-ray, including:

- **Assessment of abdominal pain:** An X-ray can help identify the cause of pain by revealing obstructions, perforations, or other abnormalities.
- **Evaluation of bowel obstruction:** Gas patterns and distended loops of bowel can indicate an obstruction.
- **Detection of free air:** Air under the diaphragm may suggest perforation of a hollow organ.
- **Kidney stones:** Calcifications in the renal area can be visualized.
- **Monitoring of certain diseases:** Conditions like Crohn's disease or ulcerative colitis may be monitored through serial X-rays.

## **Anatomy on an Abdominal X-ray**

Understanding the anatomy visible on an abdominal X-ray is essential for interpreting the images accurately. The following structures are typically evaluated:

### **The Diaphragm**

The diaphragm is a dome-shaped muscle that separates the thoracic cavity from the abdominal cavity. On an abdominal X-ray, the diaphragm appears as a curved line at the top of the image. It is important to note the position of the diaphragm, as elevation on one side may indicate underlying pathology such as a pleural effusion.

### **The Liver**

The liver is the largest solid organ in the abdomen and is located primarily

in the right upper quadrant. On an X-ray, the liver appears as a dense structure that may obscure adjacent organs. Radiologists assess liver size and contour, looking for any signs of enlargement (hepatomegaly) or masses.

## The Spleen

The spleen is located in the left upper quadrant and is generally not visible unless enlarged. An enlarged spleen (splenomegaly) can be noted on an X-ray and may indicate various conditions, including infections or hematological disorders.

## The Kidneys

The kidneys are located in the posterior abdomen, typically at the level of the T12 to L3 vertebrae. On an X-ray, the kidneys may be visualized as faint outlines, and any abnormalities, such as stones or masses, can be identified. The presence of calcifications can help diagnose conditions like nephrolithiasis.

## The Gastrointestinal Tract

The gastrointestinal tract, including the stomach and intestines, is an essential area of focus on an abdominal X-ray.

- **Stomach:** The stomach can be identified by the presence of air-fluid levels, especially if the patient is in an upright position.
- **Small intestine:** The small intestine is typically characterized by loops of bowel containing gas and can help assess for obstruction.
- **Large intestine:** The large intestine is generally larger in diameter and may show the characteristic haustra.

## Soft Tissues and Peritoneal Cavity

Soft tissues, including fat and connective tissues, can also be assessed on an abdominal X-ray. The peritoneal cavity can contain fluid, which may indicate pathological processes such as infection or malignancy. Free air beneath the diaphragm is another critical finding that may suggest perforation.

# Interpreting Abdomen X-rays

Interpreting abdominal X-rays requires a systematic approach to ensure that no abnormalities are overlooked. The following steps can guide radiologists and medical professionals during interpretation:

## 1. Patient Positioning

Determine the patient's position during the X-ray. An upright position can help visualize air-fluid levels, while a supine position may provide different insights into organ placement and gas distribution.

## 2. Review Technique

Ensure that the X-ray technique is adequate. Factors such as exposure, contrast, and patient motion can affect image quality and interpretation.

## 3. Systematic Examination

Utilize a systematic approach to examine the following areas:

1. Assess the diaphragm for elevation or free air.
2. Evaluate the liver and spleen for size and contours.
3. Inspect the kidneys for stones or abnormalities.
4. Analyze the gastrointestinal tract for gas patterns and distension.
5. Look for any signs of fluid accumulation or masses in the peritoneal cavity.

## 4. Correlate with Clinical Findings

Always correlate the X-ray findings with the patient's clinical history and symptoms. This correlation is crucial for accurate diagnosis and treatment planning.

# Limitations of Abdomen X-rays

While abdominal X-rays are valuable, they do have limitations:

- **Radiation Exposure:** Exposure to ionizing radiation is a concern, particularly in young patients and pregnant women.
- **Limited Soft Tissue Contrast:** X-rays provide less detail of soft tissues compared to other imaging modalities such as CT or MRI.
- **Interpretation Variability:** The accuracy of interpretation can depend on the radiologist's experience and familiarity with normal anatomy and pathology.

## Conclusion

In summary, **abdominal X-ray anatomy** is an essential area of study for healthcare professionals involved in diagnosing and treating abdominal conditions. By understanding the anatomy visible on an X-ray and employing a systematic approach to interpretation, clinicians can make informed decisions that ultimately benefit patient care. Despite its limitations, the abdominal X-ray remains a fundamental tool in the diagnostic arsenal, providing critical information in a timely and efficient manner.

## Frequently Asked Questions

### What are the primary structures visible on an abdominal X-ray?

The primary structures visible on an abdominal X-ray include the air-filled stomach and intestines, the liver, kidneys, spleen, and the outline of the abdominal wall.

### How does the presence of gas affect the interpretation of an abdominal X-ray?

The presence of gas can help identify the location of hollow organs, but excessive gas may indicate conditions like bowel obstruction or perforation.

### What is the significance of detecting free air in an

## **abdominal X-ray?**

Detecting free air under the diaphragm in an abdominal X-ray suggests possible perforation of a hollow organ, which is a surgical emergency.

## **How can an abdominal X-ray help diagnose kidney stones?**

An abdominal X-ray can reveal radiopaque kidney stones, typically appearing as white spots, especially in the kidneys and urinary tract.

## **What is the role of contrast in abdominal X-rays?**

Contrast agents enhance the visibility of certain structures and abnormalities, allowing for better evaluation of the gastrointestinal tract and vascular structures.

## **What are the common indications for performing an abdominal X-ray?**

Common indications include abdominal pain, suspected bowel obstruction, perforation, and evaluation of certain masses or foreign bodies.

## **How can an abdominal X-ray assist in identifying fluid levels?**

Fluid levels can be identified by the presence of a horizontal line in the abdomen, indicating the interface between air and fluid, often seen in cases of ascites.

## **What positioning is typically used for an abdominal X-ray?**

The standard positioning for an abdominal X-ray is supine, but an upright position may also be used to better visualize free air or fluid levels.

Find other PDF article:

<https://soc.up.edu.ph/38-press/files?ID=sGZ56-6026&title=lynching-in-the-west-1850-1935-ken-gonzales-day.pdf>

## **Abdomen X Ray Anatomy**

*Gmail - Email from Google*

Gmail is email that's intuitive, efficient, and useful. 15 GB of storage, less spam, and mobile access.



4S 4S\_ \_ ...  
4S 4S\_ \_ \_

4s -  
Jul 8, 2024 · 4S 4S 4S

4s 4s ...  
4s, \$ 4s 4s

4s 4s  
Sep 30, 2024 · 4S 4s

4s -  
Jun 2, 2025 · 4s 400-805-2900 8554.  
..

Explore the intricacies of abdomen X-ray anatomy in our comprehensive guide. Understand key structures and their significance. Learn more today!

[Back to Home](#)