# 12 Lead Ecg The Art Of Interpretation



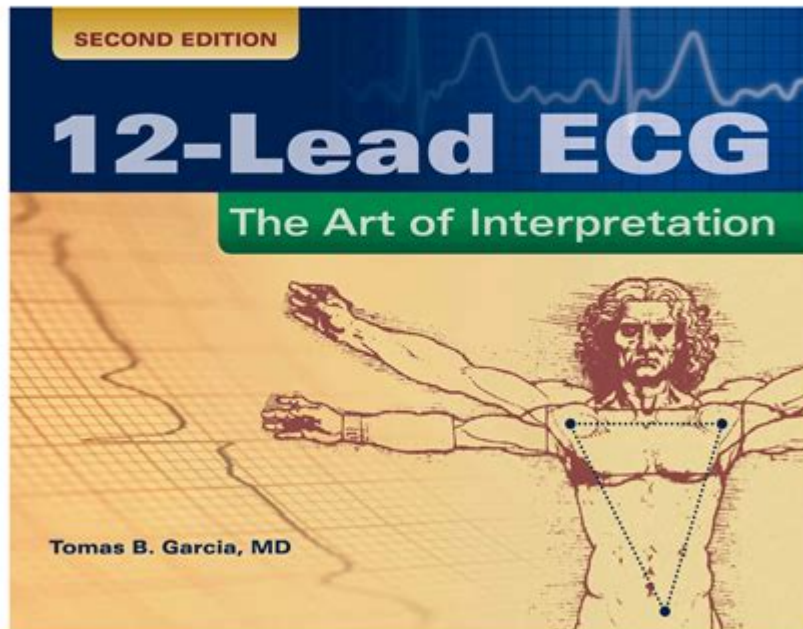

## Introduction to 12 Lead ECG

The **12 lead ECG**, or electrocardiogram, is a pivotal tool in modern medicine, particularly in the field of cardiology. It provides a comprehensive view of the heart's electrical activity, enabling healthcare professionals to diagnose various cardiac conditions effectively. Understanding how to interpret a 12 lead ECG is both an art and a science, requiring not only knowledge of the heart's anatomy and physiology but also an acute ability to recognize patterns and deviations from the norm.

## The Basics of ECG Leads

Before diving into the interpretation of a 12 lead ECG, it is essential to understand the configuration of the leads. A 12 lead ECG comprises:

1. Standard Limb Leads (I, II, III): These leads record the electrical activity between two electrodes placed on the arms and legs.
2. Augmented Limb Leads (aVR, aVL, aVF): These leads provide a different perspective by

using one electrode as a reference point, enhancing the view of the heart's electrical activity.

3. **Precordial (Chest) Leads (V1-V6):** These leads are placed on the chest and provide a horizontal view of the heart, allowing for detailed analysis of the anterior, lateral, and inferior walls.

Each lead captures electrical signals from different angles, providing a multidimensional view of the heart's activity, crucial for accurate diagnosis.

## Understanding the Waves of ECG

An ECG tracing consists of several key components that represent different phases of the cardiac cycle:

- **P Wave:** This represents atrial depolarization, which is the electrical activity that initiates atrial contraction.
- **QRS Complex:** This indicates ventricular depolarization, reflecting the electrical impulses that trigger ventricular contraction.
- **T Wave:** This denotes ventricular repolarization, which is the recovery phase of the ventricles after contraction.
- **U Wave:** Although not always visible, the U wave may represent the repolarization of the Purkinje fibers.

Recognizing these waves and their morphology is fundamental in interpreting the ECG.

## Steps in ECG Interpretation

Interpreting a 12 lead ECG can be systematically approached using the following steps:

1. **Verify Patient Information:** Before analyzing the ECG, ensure that the details (patient's name, date, and time) are correct.
2. **Assess the Rhythm:** Check for regularity and identify the origin of the rhythm (e.g., sinus, atrial, junctional, or ventricular).
3. **Measure Heart Rate:** Calculate the heart rate using the R-R interval or by counting the number of R waves in a 6-second strip and multiplying by 10.
4. **Evaluate the Waves:** Examine the P waves, QRS complexes, and T waves for size, shape, and duration.
5. **Analyze Intervals:** Measure the PR interval, QRS duration, and QT interval to assess conduction times.
6. **Identify Axis Deviation:** Determine the heart's electrical axis by analyzing the limb

leads, which can indicate underlying pathology.

7. **Look for Signs of Ischemia or Infarction:** Identify ST segment elevations or depressions, T wave inversions, and pathological Q waves.
8. **Consider Other Abnormalities:** Be on the lookout for signs of hypertrophy, conduction blocks, and arrhythmias.

Following these steps provides a structured approach for accurately interpreting the 12 lead ECG.

## Common Abnormalities and Their Clinical Significance

Understanding common abnormalities observed in 12 lead ECGs is critical for effective patient management. Here are some notable examples:

### Myocardial Ischemia and Infarction

- ST Segment Elevation: This is often indicative of acute myocardial infarction (AMI) and requires immediate medical intervention.
- ST Segment Depression: This may suggest ischemia, particularly during exercise or stress testing.

### Atrial Fibrillation

Characterized by an irregularly irregular rhythm and absent P waves, atrial fibrillation can lead to complications such as stroke and requires careful management.

### Ventricular Hypertrophy

Evidence of left or right ventricular hypertrophy can be identified by increased QRS amplitude in precordial leads, suggesting underlying conditions such as hypertension or valvular heart disease.

### Conduction Abnormalities

- Bundle Branch Blocks: Identified by a prolonged QRS duration and specific morphological changes, these blocks can indicate underlying heart disease.

- AV Blocks: These can range from first-degree, which is usually benign, to complete heart block, which may require pacing.

## **Clinical Application of 12 Lead ECG Interpretation**

The interpretation of a 12 lead ECG is not solely a diagnostic tool but also serves a broader clinical purpose. Here are several ways in which ECG interpretation is applied in practice:

- **Diagnosis of Acute Coronary Syndrome (ACS)**
- **Monitoring Cardiac Health During Surgery**
- **Guidance in Electrophysiological Procedures**
- **Assessment of Cardiac Function in Patients with Heart Failure**
- **Screening for Arrhythmias in High-Risk Patients**

Each application underscores the importance of accurate ECG interpretation in providing optimal patient care.

## **Conclusion**

The **12 lead ECG** is an indispensable tool in the assessment of cardiac health. Mastering the art of interpretation requires a rigorous understanding of the heart's electrical activity, the ability to recognize normal and abnormal patterns, and the application of clinical knowledge to ensure appropriate patient management. As technology evolves and new methods of cardiac monitoring emerge, the foundational skills of ECG interpretation will remain a vital competency for healthcare professionals. Continuous education and practice are key to maintaining proficiency in this essential area of cardiology.

## **Frequently Asked Questions**

### **What is a 12-lead ECG and why is it important in clinical practice?**

A 12-lead ECG is a diagnostic tool that records the electrical activity of the heart from 12 different perspectives. It is crucial in clinical practice for diagnosing various cardiac conditions, such as arrhythmias, myocardial infarctions, and other heart diseases.

## What are the key components to look for when interpreting a 12-lead ECG?

When interpreting a 12-lead ECG, key components to assess include heart rate, rhythm, axis, intervals (PR, QRS, QT), waveforms (P waves, QRS complexes, T waves), and any pathological changes such as ST elevation or depression.

## How can one differentiate between normal and abnormal findings in a 12-lead ECG?

Differentiating normal from abnormal findings involves comparing the recorded values to established normal ranges, recognizing characteristic waveforms, and identifying deviations such as changes in the ST segment, abnormal Q waves, or unusual T wave morphology.

## What role does the patient's clinical history play in ECG interpretation?

The patient's clinical history is vital in ECG interpretation as it provides context for the findings. Knowing the patient's symptoms, medical history, and risk factors can guide the interpretation and help determine the significance of specific ECG changes.

## What are common pitfalls to avoid when interpreting a 12-lead ECG?

Common pitfalls include overlooking subtle changes, failing to correlate ECG findings with clinical symptoms, misidentifying normal variants as pathologies, and not considering patient demographics, which can influence interpretations.

## How can technology enhance the interpretation of 12-lead ECGs?

Technology enhances 12-lead ECG interpretation through automated algorithms that assist in diagnosing conditions, cloud-based systems for remote consultations, and mobile applications that provide real-time access to ECG data and expert opinions.

Find other PDF article:

<https://soc.up.edu.ph/54-tone/Book?trackid=tYq26-8794&title=solution-for-bullying-to-stop.pdf>

## 12 Lead Ecg The Art Of Interpretation

**i5-12450h** 2025 **i5-12450H** ...

May 19, 2025 · i5-12450H Q1'22 12 12 @ i5 intel 10 2 ...  
2025 1 3 ...

1314? -

13 14 i9 i7 i5 13 14  
 ...

## The Israel-Iran war by the numbers, after 12 days of fighting

Jun 24, 2025 · The civilian toll Iran's ballistic missile attacks on Israel during the 12 days of war claimed the lives of 28 people — all but one of them civilians — and wounded over 3,000 people.

□□ - □□□□□□□□

2011 年 1 月 ...

00 - 000000000000

2011 年 1 月 ...

□□□□□□□□□□□□□□“fastboot”□ - □□

.....  
 .....: ..... 10  
 ...

**2025 7 月 公開予定 RTX 5060**

Jun 30, 2025 · 1080P/2K/4K RTX 5060 25

1M 1K -

☐ ☐  
☐ ☐

.....  
 ..... 1. ....  
 ...

[illegible]

Nov 11, 2022 · 12:00 PM V

**i5-12450h** **2025** **i5-12450H** **3000**

May 19, 2025 · i5-12450H Q1'22 12 cores® i5 intel 10nm 2 ...  
... 2025 1 3 ...

□□13□□14□□□□□□□□□□□□□□□□? - □□

```

#####13#####14#####i9#####i7#####i5#####13#####14#####
#####12#####i5 12400F#####i5 12600K#####i7 12700K##### ...

```

## The Israel-Iran war by the numbers, after 12 days of fighting

Jun 24, 2025 · The civilian toll Iran's ballistic missile attacks on Israel during the 12 days of war claimed the lives of 28 people — all but one of them civilians — and wounded over 3,000 people.

		-								
--	--	---	--	--	--	--	--	--	--	--

2011 1 ...

00 - 0000000000

2011 1

