12 Lead Ekg Interpretation Practice



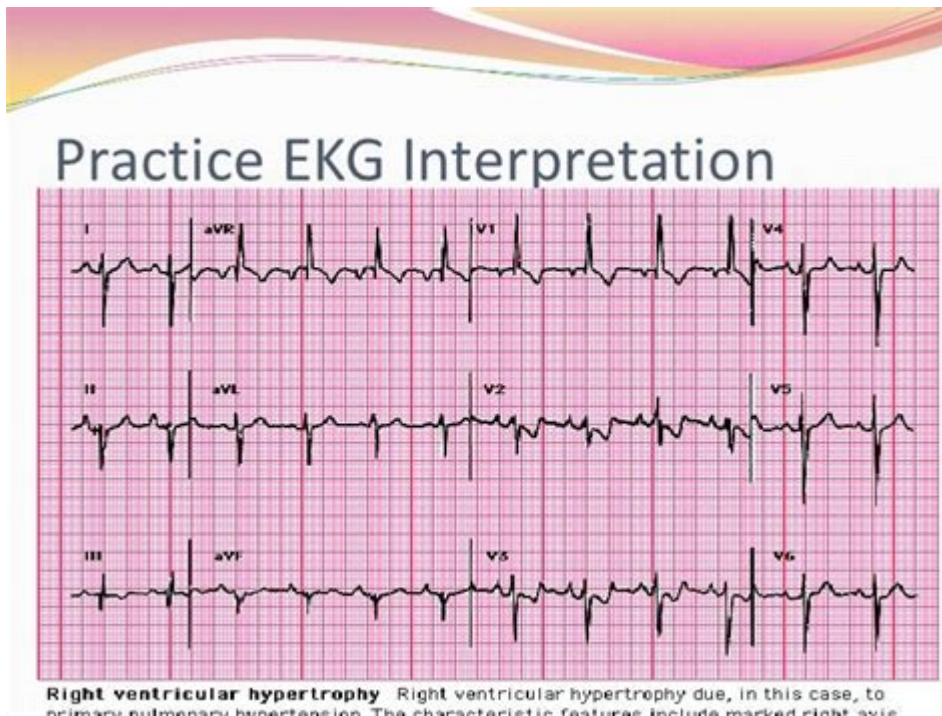

12 lead EKG interpretation practice is essential for healthcare professionals, especially for those working in emergency medicine, cardiology, and critical care. Understanding how to interpret a 12 lead electrocardiogram (ECG or EKG) is crucial for diagnosing various cardiac conditions, identifying arrhythmias, and making timely clinical decisions. This article provides a comprehensive overview of 12 lead EKG interpretation, including basic concepts, step-by-step interpretation techniques, common findings, and practice resources.

Understanding the Basics of 12 Lead EKGs

A 12 lead EKG is a non-invasive test that records the electrical activity of the heart from 12 different perspectives. It provides a comprehensive view of the heart's function and helps in diagnosing various cardiac abnormalities.

Components of a 12 Lead EKG

The standard 12 lead EKG consists of:

1. Leads I, II, and III: These are bipolar leads that measure the electrical activity between two electrodes.
2. Augmented leads (aVR, aVL, aVF): These are unipolar leads that provide additional views of the heart.
3. Precordial leads (V1 to V6): These are also unipolar leads placed on the chest to give a horizontal view of the heart.

Placement of Electrodes

Correct placement of electrodes is crucial for accurate readings. The standard placement is as follows:

- Limb Leads:
 - Right Arm (RA) - White
 - Left Arm (LA) - Black
 - Right Leg (RL) - Green
 - Left Leg (LL) - Red
- Precordial Leads:
 - V1 - 4th intercostal space, right sternal border
 - V2 - 4th intercostal space, left sternal border
 - V3 - Between V2 and V4
 - V4 - 5th intercostal space, midclavicular line
 - V5 - 5th intercostal space, anterior axillary line
 - V6 - 5th intercostal space, midaxillary line

Steps in EKG Interpretation

Interpreting a 12 lead EKG can be simplified by following a systematic approach. Below are the steps commonly used in EKG interpretation:

1. Assess the Quality of the EKG

Before diving into the interpretation, ensure that the EKG is of good quality. Check for:

- Proper lead placement
- Baseline wander or interference
- Sufficient calibration (standard is 10 mm/mV)

2. Determine the Heart Rate

Calculate the heart rate using one of the following methods:

- 300 method: Count the number of large squares between two R waves and divide by 300.
- 1500 method: Count the number of small squares between two R waves and divide by 1500.

3. Analyze the Rhythm

Evaluate the rhythm by checking:

- Regularity: Are the R-R intervals consistent?
- P waves: Are they present and upright?
- PR interval: Is it within the normal range (0.12 to 0.20 seconds)?

4. Measure the Intervals

- PR Interval: Should be 0.12 to 0.20 seconds.
- QRS Duration: Normal is less than 0.12 seconds.
- QT Interval: Should be less than 0.44 seconds; corrected QT (QTc) should be calculated as well.

5. Evaluate the Axis

Determine the heart axis by looking at leads I and aVF:

- Normal Axis: Lead I is positive, and aVF is positive.
- Left Axis Deviation: Lead I is positive, and aVF is negative.
- Right Axis Deviation: Lead I is negative, and aVF is positive.

6. Examine the Waves and Segments

Look for abnormalities in the following:

- P Waves: Look for shape and size; abnormalities can indicate atrial enlargement.
- QRS Complex: Look for wide complexes, which may indicate a bundle branch block.
- ST Segment: Evaluate for elevation or depression, which may indicate ischemia or infarction.
- T Waves: Look for inversions or peaks, which can suggest various cardiac issues.

Common Findings in 12 Lead EKG Interpretation

Understanding common findings can enhance diagnostic accuracy. Here are several typical EKG abnormalities:

1. Myocardial Ischemia

- ST Segment Depression: Indicates subendocardial ischemia.
- ST Segment Elevation: Indicates acute myocardial infarction (STEMI).

2. Arrhythmias

Common arrhythmias include:

- Atrial Fibrillation: Irregularly irregular rhythm with no distinct P waves.
- Ventricular Tachycardia: Wide QRS complexes at a rate of over 100 beats per minute.

3. Left or Right Bundle Branch Block

- Left Bundle Branch Block (LBBB): Wide QRS with a characteristic "M" shape in leads V5 and V6.
- Right Bundle Branch Block (RBBB): Wide QRS with a "M" shape in leads V1 and V2.

4. Left Ventricular Hypertrophy (LVH)

- S wave in V1 + R wave in V5 or V6 > 35 mm suggests LVH.

Practice Resources for 12 Lead EKG Interpretation

For healthcare professionals seeking to improve their EKG interpretation skills, a variety of resources are available:

1. Online Courses and Webinars

Many organizations offer online courses that provide interactive EKG interpretation training. Look for courses accredited by professional bodies.

2. EKG Interpretation Apps

Several mobile applications can help with EKG interpretation practice by allowing users to interact with sample EKGs and test their skills.

3. Simulation Labs

Some medical institutions offer simulation labs where participants can practice EKG interpretation on real-time simulated EKG readings, enhancing hands-on experience.

4. Textbooks and Guides

Consider resources such as:

- "Rapid Interpretation of EKG's" by Dale Dubin
- "12 Lead EKG in a Nutshell" by Dr. Michael O. McCarthy

5. Peer Learning Groups

Engage with colleagues in peer learning groups where members can discuss EKG cases and practice together.

Conclusion

In conclusion, **12 lead EKG interpretation practice** is vital for healthcare providers. Mastering the skill requires systematic analysis, familiarity with common findings, and ongoing education. By utilizing available resources and practicing regularly, healthcare professionals can enhance their diagnostic capabilities, ultimately improving patient outcomes in cardiac care.

Frequently Asked Questions

What are the key components to identify in a 12 lead EKG interpretation?

Key components include heart rate, rhythm, axis, intervals (PR, QRS, QT), and the presence of any ST segment changes or abnormal waves (P, QRS, T).

How can I improve my skills in interpreting 12 lead EKGs?

Practicing with a variety of sample EKGs, attending workshops, using online resources, and studying EKG interpretation textbooks can enhance your skills.

What common mistakes should be avoided when interpreting a 12 lead EKG?

Common mistakes include overlooking subtle changes, misidentifying leads, ignoring clinical context, and failing to verify the patient's baseline EKG.

How does one differentiate between a normal and abnormal EKG?

A normal EKG will have a consistent rhythm, appropriate intervals, and no signs of ischemia or infarction, while an abnormal EKG may show irregular rhythms, prolonged intervals, or ST segment deviations.

What is the significance of ST segment elevation in a 12 lead EKG?

ST segment elevation is often indicative of acute myocardial infarction or injury, requiring immediate medical intervention.

Can software tools help in 12 lead EKG interpretation, and how?

Yes, software tools can assist by providing automated analysis, highlighting abnormalities, and offering educational resources for learning and practice.

Find other PDF article:

<https://soc.up.edu.ph/35-bold/pdf?dataid=Cjn47-8234&title=jonathan-wilson-inverting-the-pyramid.pdf>

12 Lead Ekg Interpretation Practice

i5-12450h 2025 **i5-12450H** ...

May 19, 2025 · i5-12450H Q1'22 12 12 @ 100% i5 intel 10 2 ...
2025 1 3 ...

□□13□□14□□□□□□□□□□□□□□□□? - □□

13 14 i9 i7 i7 i5 13 14 ...

The Israel-Iran war by the numbers, after 12 days of fighting

Jun 24, 2025 · The civilian toll Iran's ballistic missile attacks on Israel during the 12 days of war claimed the lives of 28 people — all but one of them civilians — and wounded over 3,000 people.

□□ - □□□□□□□□

2011 1

-

2011 1 ...

□□□□□□□□□□□□“fastboot”□ - □□

[illegible]

2025年7月 星期四 RTX 5060

Jun 30, 2025 · 1080P/2K/4K RTX 5060 25

1M1K -
~

...
1. ...
...

12
Nov 11, 2022 · 12 V

i5-12450h2025i5-12450H ...
May 19, 2025 · i5-12450HQ1'22 12 i5 intel102
202513 ...

1314? -
1314i9i7i7i51314
...

The Israel-Iran war by the numbers, after 12 days of fighting
Jun 24, 2025 · The civilian toll Iran’s ballistic missile attacks on Israel during the 12 days of war claimed the lives of 28 people — all but one of them civilians — and wounded over 3,000 people.

-
2011 1
...

-
2011 1
...

“fastboot” -
: :10
...

2025 7 RTX 5060
Jun 30, 2025 · 1080P/2K/4K RTX 506025

1M1K -
~

...
1. ...
...

12
Nov 11, 2022 · 12 V

Master the art of 12 lead EKG interpretation with our comprehensive practice guide. Enhance your skills and confidence today! Learn more now!

[Back to Home](#)